#### CASE REPORT

# Large-vessel vasculitis associated with PEGylated granulocyte-colony stimulating factor

K. Yukawa, S. Mokuda\*, Y. Yoshida, S. Hirata, E. Sugiyama

Department of Clinical Immunology and Rheumatology, Hiroshima University Hospital, Hiroshima, Japan. \*Corresponding author: sho-mokuda@hiroshima-u.ac.jp

### KEYWORDS

Granulocyte-colony stimulating factor (G-CSF), large-vessel vasculitis (LVV), giant cell arteritis (GCA), pegfilgrastim

## ABSTRACT

A 71-year-old female with advanced endometrial cancer was treated with pegfilgrastim. She developed a fever within seven days, and contrast-enhanced computed tomography scans repeated within three days revealed rapidly progressive thickening of the aortic wall. When clinicians administer PEGylated granulocyte-colony stimulating factor (G-CSF) to cancer patients, drug-associated vasculitis should be suspected. This report discusses the manifestation of G-CSF-associated large-vessel vasculitis (LVV).

# INTRODUCTION

Large-vessel vasculitis (LVV) is a chronic, idiopathic, granulomatous vasculitis of medium and large arteries.¹ LVV is thought to develop in a subacute manner, over several weeks or months. When clinicians find LVV in patients with solid cancers, they are likely to suspect cancer-associated vasculitis.² On the other hand, when clinicians find aortitis during chemotherapy treatment in such patients, they might recognise pegfilgrastim as the cause of inflammation. Pegfilgrastim is a PEGylated form of granulocyte-colony stimulating factor (G-CSF) that induces long-acting neutrophil proliferation and maturation. Due to its mild adverse effects, pegfilgrastim is considered relatively safe, and its adverse effects include back pain, headache, and fever, similar to those of filgrastim.³ Recently, we

# What was known on this topic?

Granulocyte-colony stimulating factor (G-CSF)-associated large-vessel vasculitis (LVV) is a rare disease; however, it needs to be distinguished from other forms of LVV, including cancer-associated vasculitis. G-CSF-associated LVV shows rapid progressive thickening of the aortic wall.

#### What does this add?

A case of PEGylated G-CSF-associated LVV has been previously reported. We report a case of PEGylated G-CSF-associated LVV with rapidly progressive thickening of the aortic wall as observed with contrast-enhanced computed tomography (CECT). Patients with PEGylated G-CSF-associated LVV could be treated with prednisolone.

found a rare case of LVV that developed during the administration of PEGylated G-CSF.

# CASE REPORT

A 71-year-old Japanese female with stage IV endometrial cancer was treated with a single dose of pegfilgrastim for chemotherapy-induced neutropenia. Positron emission tomography (PET)-computed tomography (CT), performed three weeks before treatment, revealed no uptake in the aortic wall. After four days of treatment, a fever of 39.0 °C developed without any other symptoms. Her blood pressure was normal, and no blood pressure differences were observed between both arms. Her physical examination was unremarkable. Her laboratory results showed a total white blood cell count of 12.2 x 10³/ $\mu$ L (normal range 3.0-8.5 x 10³/ $\mu$ L), with an absolute neutrophil count (ANC)

**Figure 1.** CT scan of a patient with large-vessel vasculitis (LVV) associated with pegfilgrastim treatment. (A) Four days after pegfilgrastim administration. (B) Seven days after pegfilgrastim administration. An arrow indicates high-attenuation wall thickening. (C) CT scan after four weeks from the start of prednisolone treatment

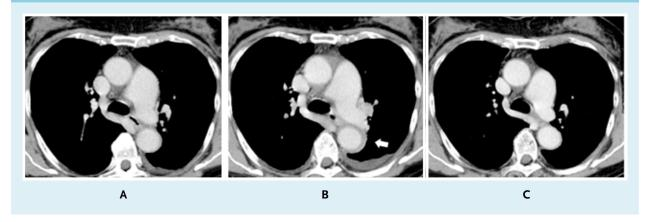

of 10.2 x  $10^3/\mu$ L, C-reactive protein of 278.5 mg/l (normal range 0-2.0 mg/l), and erythrocyte sedimentation rate of 111 mm/h (normal range 3-15 mm/h). Her blood culture tests were negative. The first contrast-enhanced CT (CECT) scan, which was performed four days after pegfilgrastim administration, showed no remarkable changes (figure 1A). Three days later, the follow-up CECT scan revealed high-attenuation wall thickening of the aortic arch and descending thoracic aorta (figure 1B). We could not detect such changes in her carotid

arteries and abdominal aorta. Based on the 2012 Revised International Chapel Hill Consensus Conference Nomenclature of Vasculitis, she was diagnosed with giant cell arteritis (GCA)-like LVV.<sup>4</sup> After the administration of oral prednisolone (PSL) at 60 mg per day, both her symptoms and abnormal CECT findings were resolved within four weeks (figure 1C). During the diagnosis and treatment of LVV, there was no evidence of changes in the endometrial cancer spreading, remission, or invasion of other organs.

Table 1. Previous reports of large vessel vasculitis associated with G-CSF drugs									
Case	Age	Sex	Disease	G-CSF, dose	Therapy duration of G-CSF	Time to onset of aortitis	CRP (mg/l)	Treatment	References
I	52	Male	None	Filgrastim, (no data)	4 days	6 months	no data	PSL 40 mg/ day	7
2	78	Male	Cyclic neutropenia	Filgrastim, 500 μg	3 days	no data	142.8	PSL 40 mg/ day	8
3	61	Female	Ovarian cancer	Lenograstim, (no data)	no data	6 days & 1 day	229.0	Cessation of treatment	9
4	77	Female	Ovarian cancer	Non- PEGylated G-CSF, 75 μg	6 days	8 days	84.30	Cessation of treatment	IO
5	54	Male	Lung cancer	Non- PEGylated G-CSF, 300 μg	8 days	13 days	68.28	Cessation of treatment	11
6	67	Female	Lung cancer	Pegfilgrastim, 3.6 mg	ı day	8 days	202.0	PSL 80 mg/ day	6
Our case	71	Female	Endometrial cancer	Pegfilgrastim, 3.6 mg	ı day	7 days	278.5	PSL 60 mg/ day	-

 $G-CSF = granulocyte-colony\ stimulating\ factor;\ CRP = C-reactive\ protein;\ PSL = prednisolone;\ PEG = polyethylene\ glycol.$ 

#### DISCUSSION

G-CSF-associated LVV is a rare disease. The frequency of aortitis in patients treated with G-CSF is 0.47% (16 out of 3409), as documented in the Japanese Adverse Drug Event database.5 In the present and previous cases,6 LVV appeared after administration of pegfilgrastim. We evaluated seven cases of patients with G-CSF-associated-LVV, shown in table 1.6-11 Patients with solid cancers (cases 3, 4, 5, 6, and our case) developed vasculitis within 13 days of G-CSF administration. As seen in our case, the progression of vasculitis was rapid and developed within one week (figures 1A-B). Among these five cases, two PEGylated G-CSF-treated patients (2 out of 2) were treated with PSL, while three non-PEGylated G-CSF-treated cases (3 out of 3) went into remission without PSL after cessation of G-CSF. Therefore, PEGylated G-CSF-associated LVV could be treated using corticosteroids.

G-CSF drugs may affect various sized vessels in the body, including large vessels. Cutaneous leukocytoclastic vasculitis, mesenteric vasculitis, and polyarteritis nodosa (PAN) have also been reported in patients treated with G-CSF. 12,13,14 Notably, cases of cutaneous vasculitis recurrence upon re-exposure to G-CSF have been reported in detail.14 Among these cases, measurement of ANC counts showed that the ANC in most cases increased above  $800/\mu L$  at the time of recurrence, whereas cutaneous vasculitis showed no recurrence when ANC was maintained between  $200/\mu L$  and  $800/\mu L$ . Therefore, G-CSF-associated vasculitis is aggravated by neutrophil mobilisation.

When clinicians administer G-CSF treatment, including the PEGylated form pegfilgrastim, drug-associated LVV should be suspected in cancer patients. A radiological examination (e.g., CECT scan) may be suitable for detecting thickening in the aortic wall. The manifestation of G-CSF-associated LVV was rapid progressive aortic wall thickening, which might be distinguished from other forms of LVV.

## ACKNOWLEDGEMENT

Statement of Ethics: According to the instructions of the Ethical Committee for Epidemiology of Hiroshima University, ethics board approval is not required for case reports, but the patient's informed consent is needed. We obtained the patient's written informed consent to publish this case report. The Ethical Committee for Epidemiology of Hiroshima University will obey the guidance published by the Ministry of Health, Labour and Welfare, Japan for the ethical regulations for case reports.

# DISCLOSURES

This research was supported by JSPS KAKENHI [Grant Number: 19K18499]. The authors declare no competing interests.

## REFERENCES

- Koster MJ, Matteson EL, Warrington KJ. Large-vessel giant cell arteritis: diagnosis, monitoring and management. Rheumatology (Oxford). 2018;57:32-42.
- Onishi A, Tanaka Y, Morinobu A. Spontaneous remission in large-vessel vasculitis: Takayasu arteritis and paraneoplastic disorder associated with thymic carcinoma. Scand J Rheumatol. 2019;48:79-81.
- Kubo K, Miyazaki Y, Murayama T, et al. A randomized, double-blind trial
  of pegfilgrastim versus filgrastim for the management of neutropenia
  during CHASE(R) chemotherapy for malignant lymphoma. Br J Haematol.
  2016;174:563-70.
- Jennette JC, Falk RJ, Bacon PA, et al. 2012 revised International Chapel Hill Consensus Conference Nomenclature of Vasculitis. Arthritis Rheum. 2013;65:1-11.
- Oshima Y, Takahashi S, Tani K, Tojo A. Granulocyte colony-stimulating factor-associated aortitis in the Japanese Adverse Drug Event Report database. Cytokine. 2019;119:47-51.
- Sato Y, Kaji S, Ueda H, Tomii K. Thoracic aortitis and aortic dissection following pegfilgrastim administration. Eur J Cardiothorac Surg. 2017;52:993-4.
- Miller EB, Grosu R, Landau Z. Isolated abdominal aortitis following administration of granulocyte colony stimulating factor (G-CSF). Clin Rheumatol. 2016;35:1655-7.
- Umeda M, Ikenaga J, Koga T, et al. Giant Cell Arteritis which Developed after the Administration of Granulocyte-colony Stimulating Factor for Cyclic Neutropenia. Intern Med. 2016;55:2291-4.
- Fukui S, Iwamoto N, Kawakami A. Drug-induced large vessel vasculitis with carotid arterial ring sign. Scand J Rheumatol. 2018;47:83-4.
- Kinjo Y, Kurita T, Ueda T, et al. Acute arteritis after G-CSF administration. Int Cancer Conf J. 2019;8:77-80.
- Adiga GU, Elkadi D, Malik SK, et al. Abdominal aortitis after use of granulocyte colony-stimulating factor. Clin Drug Investig. 2009;29:821-5.
- 12. Jain KK. Cutaneous vasculitis associated with granulocyte colony-stimulating factor. J Am Acad Dermatol. 1994;31:213-5.
- Kim YG, Kim SR, Hwang SH, et al. Mesenteric vasculitis after G-CSF administration in a severe neutropenic patient with systemic lupus erythematosus. Lupus. 2016;25:1381-4.
- 14. Jobanputra P. Polyarteritis nodosa. Diagnostic challenges in a patient with cutaneous vasculitis, psoriasis, psoriatic arthritis and pancytopenia: fatal progression after treatment with G-CSF. Oxf Med Case Reports. 2016:2016:86-00.