Is nitrous oxide really that joyful?

N.H.P. Glijn'*, D. van der Linde', E. Ertekin², P.L.M. van Burg², Y.A.M. Grimbergen², E.J. Libourel'

'Department of Internal Medicine, Franciscus Hospital, Rotterdam, the Netherlands, 'Department of Neurology, Franciscus Hospital, Rotterdam, the Netherlands, 'corresponding author: nhpglijn@gmail.com

ABSTRACT

We present a case of non-immune haemolytic anaemia with leukopenia and acute severe neurological impairments, as a result of severe vitamin $B_{_{12}}$ deficiency due to recreational use of nitrous oxide.

KEYWORDS

Nitrous oxide, recreational drugs, vitamin $B_{_{12}}$ deficiency, hemolysis, neurological impairments

INTRODUCTION

There is an increase in the recreational use of nitrous oxide (N_2O) in the Netherlands. Users consider the low costs, wide availability, legal status and quick effect as beneficial. A balloon is generally used for inhalation and after one inhalation an euphoric effect can be expected. By public opinion, it is considered a relatively safe drug, but is that joyful moment really innocent? We present a 23-year-old woman with recreational N_2O use who presented to our emergency department.

CASE REPORT

This patient, from Yemeni descent, with a previous history of iron deficiency and recurrent venous thromboembolism, presented to our emergency department with acute paresis of her legs and tingling of her limbs. She had no urinary or faecal incontinence. She was not taking any medication, used alcohol socially and mentioned the recreational use of $\rm N_2O$ multiple times daily. On neurological examination, she had symmetrical weakness of the iliopsoas muscle and quadriceps MRC grade 4, paralysis of dorsal flexors of the feet MRC 0, plantar flexors MRC 3, areflexia of the legs and feet, indifferent plantar reflex response, loss of vibration sense from knees to toes and paraesthesia in both legs.

What was known on this topic?

Vitamin B_{12} deficiency can cause anaemia, leukopenia and neurological signs such as demyelinating myeloneuropathy. The recreational use of nitrous oxide is rapidly increasing, but might not be as innocent as people think. In high daily doses or for a prolonged duration, it has been described to inactivate and deplete vitamin B_{12} .

What does this case add?

This case demonstrates severe symptoms of vitamin B_{12} deficiency due to nitrous oxide abuse. Thus, in patients with vitamin B_{12} deficiency, haemolytic anaemia and leukopenia, without an obvious cause at first sight, physicians should be aware of the possibility of nitrous oxide abuse as an underlying cause.

No abnormalities of the cranial nerves and the arms were observed. Vital signs and general medical examination were unremarkable.

Laboratory analysis revealed a direct antiglobulin test (DAT)-negative haemolytic anaemia: haemoglobin 5.5 mmol/l (7.5-10), leukocytes 1.4 x 109 (4.3-10.0), platelets 266 x 109 (150-400), MCV 98 fl (80-100), vitamin B $_{12}$ 85 pmol/l (130-700), folic acid 36.6 nmol/l (> 5), homocysteine 120.4 μ mol/l (3.6-13.0), and methylmalonic acid 1.10 μ mol/l (< 0.45).

Electromyography showed axonal polyneuropathy with demyelination. Additional magnetic resonance imaging showed a normal cerebrum and spine. Lumbar puncture revealed no abnormalities in the cerebrospinal fluid, and testing for tuberculosis and polymerase chain reaction for viral infections was negative.

In conclusion, our patient was diagnosed with a non-immune haemolytic anaemia, leukopenia and severe neurological signs as a result of a severe vitamin B_{12} deficiency due to recreational use of N_2O .

We started treatment with vitamin B_{12} supplements, folic acid and intensive physiotherapy. After starting the

supplements all the laboratory abnormalities gradually normalised but the paraparesis persisted, requiring admission into a rehabilitation centre. After 6 months of intensive physiotherapy and rehabilitation, a slight improvement of the paraparesis has occurred; however, the patient is still only capable of walking within her own home with a walking frame.

DISCUSSION

Vitamin B_{12} deficiency is a common disease with a prevalence of 5-10% in the Dutch population.² It is critical to recognise vitamin B_{12} deficiency since it can cause a demyelinating nervous system disease and bone marrow failure.² It is associated with a wide variety of signs and symptoms, including macrocytic anaemia, leukopenia, depression, paraesthesia and gait disturbance.^{1,3-7}

Many conditions are known to cause vitamin B, deficiency such as inadequate dietary intake, atrophic gastritis, celiac disease and malabsorption. One of the more unknown causes of vitamin B, deficiency is NO which in the past was used as a relatively safe anaesthetic agent. The recreational use of N₂O is rapidly increasing, mainly in clubs and festival scenes, as described earlier by Van Amsterdam et al. But nowadays you will also find an increasing amount of discarded N₂O canisters (whippets) left on the streets by teenagers. In the age of 12-16 years, 8% have used N₂O and 2% had done so in the past month.8 The prevalence increases with age, at 16-18 years one out of six students have used N₂O and 20% had done so in the past month.8 The Global Drug Survey 2016 reported that 48.3% of the Dutch respondents had ever used N₂O and 33% had done it recently vs. 38% and 23.7% in the United Kindom.9

Inhalation of N₂O reduces anxiety and induces euphoria, with a rapid onset with the peak around one minute after inhaling and then fading after 2 minutes.^{I,IO}

However, the use of N_2O is not as innocent as many people think. When N_2O is used in high daily doses within a short period or for a prolonged duration, it will irreversibly bind, oxidise, inactivate and eventually deplete vitamin B_{12} (figure 1).^{1,4} Several case reports describe vitamin B_{12} deficiency after repetitive use (50-100 bulbs) of N_2O within 3 hours or heavy use over prolonged time, e.g. more than 10-20 bulbs daily for 10 days.^{1,5} Massey et al.⁴ describe a myeloneuropathy secondary to vitamin B_{12} deficiency and Morris et al.¹¹ describe a progressive lower motor neuronal degeneration despite adequate vitamin B_{12} repletion, suggesting that N_2O toxicity on motor nerves may be independent of vitamin B_{12} -dependent metabolic pathways.

Figure 1. Schematic representation of the role of vitamin B_{12} in homocysteine metabolism and the point at which nitrous oxide exerts its effect This image is reused with permission from Massey et al. Nitrous oxide misuse and vitamin B12 deficiency. BMJ Case Rep. 2016 May 314. N₂O = nitrous oxide

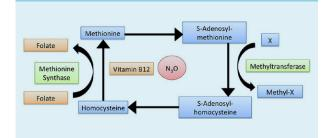

Here we report a young female with severe neurological impairments and haemolysis as a result of vitamin B_{12} deficiency due to recreational use of N_2O . With the increase in long-term recreational use of N_2O , physicians should be aware of this unknown cause and specifically ask about N_2O use when young patients present with vitamin B_{12} deficiency.

CONCLUSION

This case emphasises the serious adverse effects of nitrous oxide abuse. Secondly, we should be aware that there is an increase in the use of N_2 0 in the Netherlands.

DISCLOSURES

The authors declare no conflict of interest. No funding or financial support was received.

REFERENCES

- Van Amsterdam J, Nabben T, van den Brink W. Recreational nitrous oxide use: prevalence and risks. Regul Toxicol Pharmacol. 2015;73:790-6.
- Duyvendak M, Veldhuis GJ. Vitamine B12-suppletie liever oraal dan parenteral. Ned Tijdschr Geneeskd. 2009;153:B485.
- 3. Stabler SP. Vitamin B12 deficiency. N Engl J Med. 2013;368:2041-2.
- Massey TH, Pickersgill TT, Peal KJ. Nitrous oxide misuse and Vitamin B12 deficiency. BMJ Case Rep. 2016. Doi: 10.1136/bcr-2016-215728.
- Cartner M, Sinnott M, Silburn P. Paralysis caused by 'nagging'. Med J Aust. 2007;187:366-7.
- Mishra VA, Harbada R, Sharma A. Vitamin B12 and Vitamin D deficiencies: An Unusual Cause of Fever, Severe Hemolytic Anemia and Thrombocytopenia. J Fam Med Prim Care. 2015;4:145-8.
- Singer MA, Lazaridis C, Nations SP, et al. Reversible nitrous oxide-induced myeloneuropathy with pernicious anemia: case report and literature review. Muscle Nerve. 2008;37:125-9.

The Netherlands Journal of Medicine

- 8. Van Dorsselaer S, Tuithof M, Verdurmen J, Spit M, van Laar M, Monshouwer K. Jeugd en riskant gedrag 2015, Kerngegevens uit het Peilstationsonderzoek Scholieren. Trimbos-instituut. 2016.
- Nabben T, Benschop A, Korf D. Antenne 2013: Trends in alcohol, tabak en drugs bij jonge Amsterdammers. Amsterdam: Rozenberg Publishers. 2014
- Hirvioja J, Joutsa J, Wahlsten P, Korpela J. Recurrent paraparesis and death of a patient with 'whippet' abuse. Oxf Med Case Reports. 2016;3:41-3.
- 11. Morris N, Lynch K, Greenberg SA. Severe motor neuropathy or neuronopathy due to nitrous oxide toxicity after correction of vitamin B12 deficiency. Muscle Nerve. 2015;51:614-6.