# Non-myeloablative allogeneic stem cell transplantation: a new treatment option for acquired angioedema?

## I.H.A. Zegers<sup>1</sup>\*, K.N.A. Aaldering<sup>2,3</sup>, C.M.G. Nieuwhof<sup>2</sup>, H.C. Schouten<sup>2</sup>

<sup>1</sup>Department of Hematology, Radboud University Hospital, Nijmegen, the Netherlands, <sup>2</sup>Department of Hematology, University Hospital Maastricht, Maastricht, the Netherlands, <sup>3</sup>Department of Internal Medicine, Laurentius Hospital, Roermond, the Netherlands, \*corresponding author tel. +31(0)24-3618810, fax +31(0)24-3542080, email: Ingrid.Zegers@radboudumc.nl

## ABSTRACT

Introduction: Acquired angioedema is a rare disorder causing recurrent life-threatening angioedema, due to decreased activity of CI esterase inhibitor.

Case report: A 57-year-old man presented to our hospital with recurrent swelling of the hands, lips, tongue, scrotum and throat. Lab examination showed the presence of an IgM kappa monoclonal antibody. Additional analysis showed that in the IgM fraction autoantibody activity against CI esterase inhibitor was present. This confirmed the diagnosis of acquired angioedema in the presence of lymphoplasmacytic lymphoma.

Despite standard therapy, there was an increase in the episodes of laryngeal oedema. Therefore it was decided to perform a non-myeloablative allogeneic haematopoietic stem cell transplantation, with his HLA-identical brother as donor. The post-transplantation course was without complications. Five years following alloSCT he is in complete remission without symptoms and with increased Cr esterase inhibitor activity.

Discussion: In this case all other known treatment options for severe acquired angioedema failed. This is the first case describing treatment of severe acquired angioedema, caused by lymphoplasmacytic lymphoma, with an alloSCT.

## K E Y W O R D S

Acquired angioedema, allogeneic stem cell transplantation, treatment

## INTRODUCTION

Acquired angioedema is a rare disorder, characterised by recurrent attacks of non-itching, self-limiting subcutaneous oedema (or angioedema) and can present

#### What was known on this topic?

Acquired angioedema is a rare disorder causing recurrent life-threatening angioedema due to decreased activity of C1 esterase inhibitor.

#### What does this add?

Many or probably all patients are effected by altered B cell proliferation control which, in case of failure of standard treatment options, might be controlled or may be cured by a non-myeloablative allogeneic stem cell transplantation.

with life-threatening airway obstruction or with abdominal symptoms that mimic an acute abdomen, as upper respiratory tract and gastrointestinal tract are sites that are most often affected. Deficiencies in the inhibitor of the first component of human complement (CI-Inh) leading to angioedema can be either acquired or hereditary.<sup>1</sup>

In acquired angioedema the activity of CI-Inh is decreased and, subsequently, serum complement factors 4 (C4) and Iq (CIq) are low. Due to decreased levels of CI-Inh there is a continuous autoactivation of CI leading to unrestrained activation of the classical pathway of the complement system. CI-Inh also inhibits factor XIIa and kallikrein, proteases belonging to the contact pathway. Increased vascular permeability due to massive bradykinin release via the contact pathway is thought to be the primary cause of symptoms in acquired angioedema (*figure 1*).<sup>2</sup>

Mechanisms causing acquired CI-Inh deficiency have been broadly investigated. Historically, acquired angioedema was defined as a constellation of syndromes, due to the many associated conditions such as lymphoproliferative diseases, systemic lupus erythematosus, primary

© Van Zuiden Communications B.V. All rights reserved.

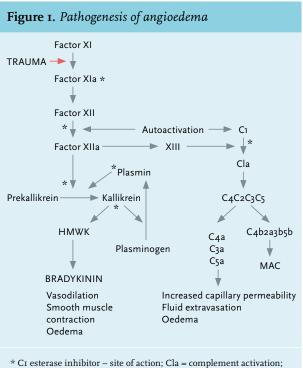

 CI esterase innoitor – site of action; CIa = complement activation;
HMWK = high-molecular-weight kininogen; MAC = membrane attack complex.

myelofibrosis, autoimmune haemolytic anaemia, cryoglobulinaemia and liver hydatidosis.3 In 1986, Jackson et al.4 first described an IgG autoantibody inactivating CI-Inh demonstrating an autoimmune mechanism to be the cause of the CI-Inh deficiency in otherwise healthy patients. Acquired angioedema was divided into two types: type I, associated with lymphoproliferative disorders developing anti-idiotyping antibodies directed against the M-component. This immune complex causes activation of CI and consumption of CI-Inh. Type II is primarily due to direct autoantibodies, impairing the activity of CI-Inh. Now it is becoming clear that there is an overlap between these two groups, since there are patients with lymphoproliferative diseases who also have anti-CI inhibitor antibodies.5-7 Thus, the division of acquired angioedema into these two types has been abandoned. Subsequent work revealed that acquired angioedema usually arises in the setting of an uncontrolled clonal proliferation of B lymphocytes. However, the mechanism by which clonal B cell disorders lead to depletion of CI-Inh and angioedema remains incompletely understood.

### CASE REPORT

A 57-year-old male presented to our hospital with recurrent swelling of the hands, lips, tongue, scrotum and throat. He had no allergies, no urticarial rash, and was not on any medication known to provoke angioedema. Physical examination was normal. Laboratory tests showed the presence of an IgM kappa monoclonal antibody (2.76 g/l), with decreased activity of CI-Inh and consistent CIq and C4 consumption. CT scan of the thorax and abdomen showed no abnormalities. Bone marrow examination showed an increase in B-lymphocytes (24%), which were monoclonal. Immunophenotyping showed a monoclonal B lymphocyte population of 6%, positive for CD19, CD20, CD22, CD79a and expressing IgM kappa, compatible with a lymphoplasmacytoid malignant lymphoma (also frequently called Waldenström's disease, however this term is not part of the current lymphoma classification). Additional analysis showed that in the IgM fraction autoantibody activity against CI-Inh was present (Professor M. Cicardi, Milan). This confirmed the diagnosis of acquired angioedema as a result of an IgM antibody directed against CI-Inh (type II).

Treatment was started with danazol and tranexamic acid. During the subsequent years his symptoms worsened, requiring high-dose purified human CI-Inh (15,000 units Cetor®/month). Despite this treatment he developed recurrent episodes of life-threatening laryngeal swelling, necessitating artificial ventilation. The M-protein was stable and there were no signs of osteolytic lesions or lymphadenopathy. Several courses of immunosuppression (high-dose prednisone, cyclophosphamide, azathioprine, mycophenolate mofetil and rituximab) were given with temporary relief of symptoms but recurred during maintenance therapy with prednisone, danazol and low-dose immunosuppression with prophylactic infusion of high-dose purified CI-Inh. In fact, he showed an increase in episodes of life-threatening laryngeal oedema. Two courses of rituximab, cyclophosphamide, vincristine and prednisone were given, again without a decrease in symptoms. CI-Inh activity at that time was only 7%. To treat the IgM-producing clone directly, we performed a non-myeloablative alloSCT, with his HLA-identical brother as donor. Awaiting the transplantation, he received two courses of rituximab, fludarabine, cyclophosphamide and mitoxantrone, again without response. Pre-transplant conditioning consisted of fludarabine and total body irradiation. The post-transplantation course was without complications. Immunosuppression consisted of mycophenolate mofetil until day +85 and tacrolimus until day +180. At day +100 chimerism was 97% donor and he was free of symptoms. To date (now year +5 after transplant) he is still in clinical remission with a CI-Inh activity of 75% and no clinical symptoms. There are no signs of graft versus host disease.

## DISCUSSION

Here, we show successful treatment of acquired angioedema with a non-myeloablative alloSCT. The patient had very frequent and severe attacks of angioedema requiring high doses of Cetor<sup>®</sup>. After transplantation there was complete resolution of symptoms. Hereby, we provide evidence that alloSCT can suppress the antibodyproducing clone resulting in an increase of CI-Inh activity with a subsequent resolution of symptoms. Whether this patient is cured of the underlying M-protein producing clone remains to be seen since CI-Inh activity has not yet completely normalised.

Acquired angioedema is frequently associated with lymphoproliferative disorders, developing anti-idiotyping antibodies and/or autoantibodies. Autoimmunity and lymphoproliferation are closely connected in acquired angioedema. Different forms of B cell disorders coexist and/or evolve into each other, and seem to be dominated by alterations in the control of B cell proliferation. Blocking autoreactive or neoplastic B cell proliferation is probably essential in the treatment of acquired angioedema in these cases.<sup>2</sup> Levi et al.<sup>8</sup> and Ziakas et al.<sup>9</sup> both described patients who were cured after treatment with anti-CD20 monoclonal antibody rituximab. There are data available supporting the efficacy of alloSCT in IgM-producing lymphoplasmacytic lymphoma. Kyriakou et al.<sup>10</sup> described the outcome of alloSCT in 86 patients using either myeloablative (MAC; n = 37) or reduced-intensity conditioning (RIC; n = 49): the three-year non-relapse mortality rate was 33% for MAC and 23% for RIC, five-year overall survival rate was 62% for MAC and 64% for RIC and five-year progression-free rate was 56% for MAC and 49% for RIC. Gilleece et al.<sup>11</sup> described the outcome of alloSCT in the setting of lymphoplasmacytic lymphoma patients in the UK. In nine allografted patients transplantrelated mortality at 12 months was 44%.

Acquired angioedema can be treated with androgenic steroids, such as danazol. The underlying mechanisms are not yet clear, but it is believed to work either by stimulating the production of CI-Inh in the liver, increasing levels of aminopeptidase P, an enzyme that inactivates kinins, or by additional undetermined mechanisms.<sup>12</sup> Antifibrinolytics, such as tranexamic acid, inhibit the conversion of plasminogen to plasmin and also inhibit activated plasmin. These steps in fibrinolysis are also inhibited by CI-Inh (figure 1).<sup>13</sup> Administration of purified CI-Inh is also used in the treatment of acute attacks of acquired angioedema. Patients with acquired angioedema usually need much higher doses than patients with hereditary angioedema (20 units/kg).7 The bradykinin B2-receptor antagonist icatibant is suggested to be of value, based on its characteristic to antagonise the bradykinin B2 receptor (figure 1).14,15 At the time of treatment of this patient, no published data were available on the use of icatibant in patients with acquired angioedema. In addition, as we consider this patient to have a type I disease, we choose to treat the underlying disease by performing a non-myeloablative alloSCT.

In conclusion, to our knowledge, this is the first case to be described of acquired angioedema that was successfully treated with alloSCT. Five years after transplantation the patient is still in complete remission with no episodes of angioedema. Although further studies are warranted, this indicates that alloSCT may be a treatment option for acquired angioedema in case other known treatment options fail.

## DISCLOSURE

The authors have declared that they have no conflict of interest.

#### REFERENCES

- Agostoni A, Aygören-Pürsün E, Binkley KE, et al. Hereditary and acquired angioedema: problems and progress: proceedings of the third C1 esterase inhibitor deficiency workshop and beyond. J Allergy Clin Immunol. 2004;114:S51-131.
- Cugno M, Castelli R, Cicardi M. Angioedema due to acquired C1-inhibitor deficiency: A bridging condition between autoimmunity and lymphoproliferation. Autoimmun Rev. 2008;8:156-9.
- Frigas E. Angioedema with acquired deficiency of C1 inhibitor: a constellation of syndromes. Mayo Clin Proc. 1989;64:1269-75.
- Jackson J, Sim RB, Whelan A, Feighery C. An IgG autoantibody which inactivates C1-inhibitor. Nature. 1986;323:722-4.
- Geha RS, Quinti I, Austen KF, Cicardi M, Scheffer A, Rosen FS. Acquired C1-inhibitor deficiency associated with antiidiotyping antibody to monoclonal immunoglobulins. N Engl J Med. 1985;312:534-40.
- Cicardi M, Beretta A, Colombo M, Gioffré D, Cugno M, Agostoni A. Relevance of lymphoproliferative disorders and of anti-C1 inhibitor autoantibodies in acquired angio-edema. Clin Exp Immunol. 1996;106:475-80.
- Cicardi M, Zingale LC, Pappalardo E, Folcioni A, Agostoni A. Autoantibodies and lymphoproliferative diseases in acquired C1-inhibitor deficiencies. Medicine (Baltimore). 2003;82:274-81.
- Levi M, Hack CE, van Oers MH. Rituximab-induced elimination of acquired angioedema due to C1-inhibitor deficiency. Am J Med. 2006;119:e3-5.
- Ziakas PD, Giannouli S, Psimenou E, Evangelia K, Tziofas AG, Voulgarelis M. Acquired angioedema: a new target for rituximab? Haematologica. 2004;89:e104-5.
- Kyriakou C, Canals C, Cornelisse J, et al. Allogeneic Stem Cell Transplantation in Patients With Waldenström Macroglobulinemia: Report From the Lymphoma Working Party of the European Group for Blood and Marrow Transplantation. JCO. 2010:4926-34.
- Gilleece MH, Pearce R, Linch DC, et al. The outcome of haematopoietic stem cell transplantation in the treatment of lymphoplasmacytic lymphoma in the UK: a British Society Bone Marrow Transplantation study. Hematology. 2008;13: 119-27.
- Drouet C, Désormeaux A, Robillard J. et al. Metallopeptidase activities in hereditary angioedema: effect of androgen prophylaxis on plasma aminopeptidase P. J Allergy Clin Immunol. 2008;121:429-33.
- Cugno M, Cicardi M, Agostoni A. Activation of the contact system and fibrinolysis in autoimmune acquired angioedema: a rationale for prophylactic use of tranexamic acid. J Allergy Clin Immunol. 1994;93:870-6.
- Bork K, Frank J, Grundt B, Schlattmann P, Nussberger J, Kreuz W. Treatment of acute edema attacks in hereditary angioedema with a bradykinin receptor-2 antagonist (Icatibant). J Allergy Clin Immunol. 2007;119:1497-503.
- 15. Cicardi M, Zanichelli A. Acquired Angioedema. Allergy Asthma Clin Immunol. 2010;28;6:14.

Zegers et al. Treatment of acquired angioedema with an alloSCT.