SPECIAL REPORT

Hypercholesterolaemia and hepatosplenomegaly: Two manifestations of cholesteryl ester storage disease

B. Sjouke^{*,1#}, J.W.J. van der Stappen^{2#}, J.E.M. Groener³, A. Pepping², R.A. Wevers⁴, A. Gouw², L.D. Dikkeschei², S. Mijnhout², G.K. Hovingh¹, M.A. Alleman²

¹Department of Vascular Medicine, Academic Medical Center, Amsterdam, the Netherlands, ²Department of Internal Medicine and Clinical Chemistry, Isala Clinics, Zwolle, the Netherlands, ³Department of Clinical Genetics Leiden University Medical Center, Leiden, the Netherlands, ⁴Department of Laboratory Medicine, Radboud University Medical Center, Nijmegen, the Netherlands, *corresponding author: email:b.sjouke@amc.uva.nl, #Both authors contributed equally

ABSTRACT

Cholesteryl ester storage disease (CESD) is a rare autosomal recessive disease caused by mutations in *LIPA*. Here we describe two different clinical presentations of this disease: one case with a clear phenotype of familial hypercholesterolaemia and one case with hepatosplenomegaly from childhood onwards. These two cases exemplify the diversity of clinical phenotypes of patients with CESD. Knowledge on the phenotypic variability of the disease is of clinical relevance in light of enzyme replacement therapy (sebelipase alpha) for patients with mutations in *LIPA*, which is currently under development.

KEYWORDS

Cholesteryl ester storage disease, lysosomal acid lipase, familial hypercholesterolaemia, low-density lipoprotein cholesterol

INTRODUCTION

Cholesteryl ester storage disease (CESD), or lysosomal acid lipase deficiency (MIM #613497), is an autosomal recessive disease caused by mutations in the *LIPA* gene, encoding lysosomal acid lipase (LAL). LAL hydrolyses cholesteryl esters and triglycerides in lysosomes and a deficiency of this enzyme leads to intracellular accumulation of cholesteryl esters and triglycerides in hepatocytes, adrenal glands, intestine and cells of the macrophage-monocyte system.¹ As a consequence, patients suffering from LAL deficiency

What was known on this topic?

Cholesteryl ester storage disease is a rare lysosomal storage disease caused by mutations in the *LIPA* gene.

What does this add?

We show that the variability of phenotypes of patients with CESD is very large and illustrate that in patients with hypercholesterolaemia of unknown origin or unexplained hepatosplenomegaly, *LIPA* mutations could be present.

are in general characterised by hepatomegaly, splenomegaly, diarrhoea and mixed hyperlipidaemia. Depending on the residual enzyme activity, LAL deficiency either results in the very severe and lethal Wolman disease (< 12 months of life) or the late-onset form, called CESD.¹ CESD often remains undiagnosed until severe symptoms (i.e. liver failure and/or atherosclerotic disease) occur in adulthood.² To date, ~140 CESD patients have been reported in literature while the prevalence of the disease has been estimated to vary between 1:40,000 and 1:400,000 individuals.2.4 The discrepancy in the reported and estimated number of patients might be caused by a large phenotypical variation of the disease and unawareness among medical professionals. We here present two family cases with substantially different clinical presentations of CESD, illustrating that this disease might be easily missed or remain undiagnosed.

© Van Zuiden Communications B.V. All rights reserved.

CASE 1

A 23-year-old female was diagnosed with a clinical phenotype of primary hypercholesterolaemia during a routine cholesterol screening at work (total cholesterol 13.1 mmol/l; low-density lipoprotein-cholesterol (LDL-C 10.6 mmol/l; high-density lipoprotein-cholesterol (HDL-C) 1.75 mmol/l; triglycerides 1.69 mmol/l). She did not have any symptoms and physical examination was normal except for a systolic cardiac murmur (grade IV/ VI) due to a supravalvular aortic stenosis. Subsequent laboratory analysis only revealed mild increases in alanine aminotransferase (ALAT) levels in the proband (56 U/l; reference: 0-45 U/l).4 Family screening showed that both of her siblings were also affected while lipid levels were normal in their parents.4 However, no mutation was identified in one of the well-annotated genes for either autosomal dominant or recessive hypercholesterolaemia, (LDLR, APOB, PCSK9 and LDLRAP). In order to find a mutation in an unknown gene as cause of the hypercholesterolaemic phenotype, we sequenced all protein coding regions of the genome (exome sequencing). Unexpectedly, homozygosity for the exon 8 splice junction (E8SJ = c.G934A) mutation in LIPA was found.⁵ The patients were therefore diagnosed with CESD which was biochemically confirmed by a residual LAL activity of 8% in the proband.⁴ Both siblings of the proband were also found to be homozygous for the E8SJ mutation and all three patients were treated with statin therapy resulting in an impressive decrease in LDL-C levels by 73 to 88% in the proband and her siblings.4 We performed magnetic resonance spectroscopy in order to determine the consequences of the LIPA mutations on cholesteryl ester storage accumulation in the liver. Both the proband and her two siblings turned out to have substantial hepatic cholesteryl ester accumulation, but hepatosplenomegaly was not observed.⁴ This case was previously published by Stitziel and co-workers.4

C A S E 2

A 34-year-old male of Dutch/Indonesian descent was admitted to the hospital because of upper abdominal pain, diarrhoea and intestinal blood loss. His past medical history was relevant for hepatosplenomegaly of unknown origin since childhood, for which no follow-up had taken place. A surgical biopsy obtained when he was 3 years old remained inconclusive. Hepatosplenomegaly without signs of chronic liver failure was confirmed upon physical examination. Routine laboratory tests for primary liver disease were all normal except for increased ALAT levels (86 U/l while treated with a statin). Hypercholesterolaemia (total cholesterol 9.0 mmol/l, total cholesterol/HDL ratio 16.3) was also present. Stool weights were normal with normal fat content. Varices at the rectosigmoid junction were found upon colonoscopy, and gastroscopy performed at a later stage confirmed the diagnosis of portal hypertension (grade I). Liver biopsy (figure 1A-C) showed periportal and bridging fibrosis, without signs of cirrhosis. The hepatocytes were enlarged and contained non-uniform microvesiculae. Foamy macrophages were seen both in the portal tracts and in the parenchyma. Bone marrow cytology showed few, but clearly distinguishable, 'sea-blue histiocytes' and vacuolated macrophages, indicators of, among others, a lysosomal storage disease (figure 1D).57 In line, chitotriosidase levels were also increased (325 nmol/ml/h; reference < 200 nmol/ml/h), indicating macrophage accumulation.5.8 Microscopy findings were consistent with the diagnosis of Niemann-Pick disease (type B or C) but the finding of normal sphyngomyelinase activity in leucocytes and the negative filipin staining of cultured fibroblasts refuted these diagnoses. These results, combined with reduced cholesterol esterification, did not, however, exclude CESD. Therefore, LAL activity

Figure 1.

- A. Liver needle biopsy. Portal tract. White arrows indicate an enlarged portal tract containing macrophages. Black arrows indicate hepatocytes in the surrounding parenchyma with non-uniform microvesicular fat droplets. (Periodic acid Schiff after diastase digestion, 20X)
- **B.** CD68 staining highlights the CD68 positive macrophages in a portal tract (brown colour, immunostaining with anti CD68 antibody 40X)
- **C**. Liver needle biopsy showing an enlarged portal tract with bridging fibrosis (indicated by arrow) (Masson Trichrome 10x)

D. Bone marrow cytology of the CESD index patient. Arrow indicates a sea-blue histiocyte (Wright's stain 400x)

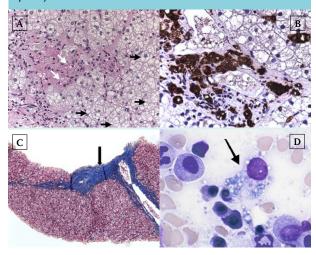

Sjouke et al. Hypercholesterolaemia and hepatosplenomegaly as manifestations of CESD.

was subsequently measured in fibroblast cultures and was found to be strongly decreased (0.2 nmol/h per mg fibroblast protein in the proband versus 8-15 nmol/h per mg fibroblast protein in control cultures). Since mutations in *LIPA* are known to cause reduced LAL activity and, as a consequence CESD, we used targeted DNA diagnostics (RT-PCR) of the *LIPA* gene to confirm the diagnosis. This revealed compound heterozygosity for the E8SJ mutation and the T1107G mutation in exon 10 in *LIPA*.

Two brothers were also diagnosed with CESD (*figure* 2). Neither of them had sought medical attention for CESD-related symptoms and might have remained undiagnosed if the proband had not been identified as a CESD patient. The portal hypertension in the proband was successfully treated with propanolol. The diarrhoea ceased after treatment with fibres (psyllium). After confirmation of the diagnosis of CESD, treatment was started with a statin. Serum cholesterol and total cholesterol/HDL ratios decreased twofold.

DISCUSSION

We here describe two family cases of CESD. Case I presented with a typical phenotype of familial hypercholesterolaemia. In case 2, the combination of bone marrow cytology ('sea-blue histiocytes' and vacuolated

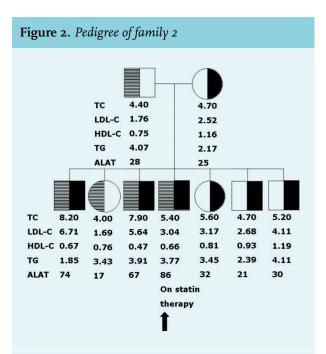

Stripes indicate TI107G mutation in exon 10 in *LIPA*. Black indicates G934A (E8SJ) mutation in exon 8 in *LIPA*. White indicates wild-type *LIPA* allele. Lipoprotein levels are in mmol/l; ALAT levels in U/l. ALAT = alanine aminotransferase; HDL-C = high-density lipoprotein-cholesterol; LDL-C = low-density lipoprotein-cholesterol; TC = total cholesterol; TG = triglycerides.

macrophages), liver histology (microvesicular steatosis, bridging fibrosis and lipid laden macrophages), and a combined hyperlipidaemia finally led to the diagnosis of CESD. These cases illustrate the variability of phenotypes of patients with CESD and emphasise that in patients with hypercholesterolaemia of unknown origin or unexplained hepatosplenomegaly, LIPA mutations could be present. Moreover, our two cases clearly show the differential diagnostic pathways that can ultimately lead to the identification of a uniform molecular pathological substrate of a disease. It is of note that heterozygosity for LIPA mutations is not associated with clinical signs and symptoms. The E8SJ mutation is the most frequently found mutation in CESD patients, leading to skipping of exon 8 and resulting in only a fraction of the normal hLAL enzyme levels.9.10 The TI107G mutation in exon 10 of LIPA causes a premature stop codon that consequently results in the synthesis of a truncated LAL protein. Together with the exon 8 mutation this results in a nearly complete abolishment of hLAL activity in the compound heterozygotes. To the best of our knowledge, this mutation has not been previously described.²

Since elevated LDL-C and triglyceride levels as well as decreased HDL-C levels are associated with development of cardiovascular disease (CVD), CESD patients are likely to be at increased CVD risk.¹¹ The low number of patients known thus far, however, preclude us from drawing firm conclusions in this regard. Although no specific therapy for CESD is available to date, current treatment of CESD patients comprises treatment of dyslipidaemia with statins, given the established beneficial effect on both lipids and CVD risk.¹¹ The effect of statin therapy on the extent of hepatic cholesteryl-ester accumulation is, however, unknown.¹⁰

Sebelipase alpha (SBC-102; Synageva BioPharma Corporation, Lexington, Massachusetts, USA) is a recombinant human LAL enzyme that is currently in the clinical stage of development and that has been tested in nine CESD patients to date.12,13 In this population, sebelipase alpha has shown to significantly reduce ALAT and aspartate aminotransferase (ASAT) levels by 52% (44 U/l) and 36% (20 U/l), respectively after 12 weeks (4 weekly infusions followed by 4 bi-weekly infusions of 0.35 mg/ kg - 3 mg/kg).¹³ These decreases were shown to sustain for up to 52 weeks of treatment in seven patients, where ALAT levels were decreased by 58% (49 U/l) and ASAT levels were decreased by 40% (23 U/l) (p = 0.016) from baseline (4 weekly infusions followed by 24 bi-weekly infusions). Besides the reductions in transaminase levels, sebelipase alpha has also shown to significantly reduce lipid and lipoprotein levels. After 52 weeks of treatment, total cholesterol levels decreased by $1.84 \pm 0.80 \text{ mmol/l}$ (p = 0.016), LDL-C decreased by $1.89 \pm 0.80 \text{ mmol/l}$ (p = 0.016) and triglyceride levels decreased by 0.81 ± 0.41

Sjouke et al. Hypercholesterolaemia and hepatosplenomegaly as manifestations of CESD.

mmol/l (p = 0.047). Infusion reactions were only observed in one patient, who was finally successfully re-challenged.¹³ Sebelipase alpha is currently being tested in a placebocontrolled phase III trial (ARISE; NCT 01757184).

The non-specific phenotypic characteristics of CESD and the (partial) overlap of phenotypic features with other cardiovascular, liver and metabolic diseases illustrate the difficulty in diagnosing patients with CESD and suggest that patients with this disease might be missed or remain undiagnosed. This is supported by the large discrepancy between the number of reported CESD cases in the literature and the estimated prevalence of this disease.^{3,10} The large variability of CESD phenotypes, as illustrated in this case report, shows that more insight into the natural clinical course of homozygosity/compound heterozygosity for *LIPA* is warranted, since this will influence the identification of patients who will have benefit from future enzyme replacement therapy.

ACKNOWLEDGEMENTS

GKH is a recipient of a Veni grant (project number 91612122) from the Netherlands Organisation for Scientific Research.

DISCLOSURES

Dr. Hovingh received lecture fees from Pfizer, Sanofi, Regeneron, Synageva, Amgen, Roche, and Genzyme. Dr. Alleman received lecture fees from Orphan Europe. The other authors declare that they have no conflicts of interest.

REFERENCES

- Grabowski GA, Du H, Charnas L. Lysosomal Acid Lipase Deficiencies: The Wolman Disease/Cholesteryl Ester Storage Disease Spectrum. In: Valle D, Beaudet A, Vogelstein B, et al., editors. OMMBID – The Online Metabolic and Molecular Bases of Inherited Disease. New York, NY: McGraw-Hill Global Education Holdings, LLC.; 2013.
- Bernstein DL, Hulkova H, Bialer MG, Desnick RJ. Cholesteryl ester storage disease: review of the findings in 135 reported patients with an underdiagnosed disease. J Hepatol. 2013;58:1230-43.
- Muntoni S, Wiebusch H, Jansen-Rust M, et al. Prevalence of cholesteryl ester storage disease. Arterioscler Thromb Vasc Biol. 2007;27:1866-8.
- 4. Stitziel NO, Fouchier SW, Sjouke B, et al. Exome sequencing and directed clinical phenotyping diagnose cholesterol ester storage disease presenting as autosomal recessive hypercholesterolemia. Arterioscler Thromb Vasc Biol. 2013;33:2909-14.
- vom Dahl S, Harzer K, Rolfs A, et al. Hepatosplenomegalic lipidosis: what unless Gaucher? Adult cholesteryl ester storage disease (CESD) with anemia, mesenteric lipodystrophy, increased plasma chitotriosidase activity and a homozygous lysosomal acid lipase -1 exon 8 splice junction mutation. J Hepatol. 1999;31:741-6.
- Long RG, Lake BD, Pettit JE, Scheuer PJ, Sherlock S. Adult Niemann-Pick disease: its relationship to the syndrome of the sea-blue histiocyte. Am J Med. 1977;62:627-35.
- Besley GT, Broadhead DM, Lawlor E, et al. Cholesterol ester storage disease in an adult presenting with sea-blue histiocytosis. Clin Genet. 1984;26:195-203.
- vom Dahl S, Mengel E. Lysosomal storage diseases as differential diagnosis of hepatosplenomegaly. Best Pract Res Clin Gastroenterol. 2010;24:619-28.
- Anderson RA, Sando GN. Cloning and expression of cDNA encoding human lysosomal acid lipase/cholesteryl ester hydrolase. Similarities to gastric and lingual lipases. J Biol Chem. 1991;266:22479-84.
- Reiner Z, Guardamagna O, Nair D, et al. Lysosomal acid lipase deficiency--an under-recognized cause of dyslipidaemia and liver dysfunction. Atherosclerosis. 2014;235:21-30.
- 11. Fouchier SW, Defesche JC. Lysosomal acid lipase A and the hypercholesterolaemic phenotype. Curr Opin Lipidol. 2013;24:332-8.
- Balwani M, Breen C, Enns GM, et al. Clinical effect and safety profile of recombinant human lysosomal acid lipase in patients with cholesteryl ester storage disease. Hepatology. 2013;58:950-7.
- Valayannopoulos V, Malinova V, Honzik T, et al. Sebelipase alfa over 52weeks reduces serum transaminases, liver volume and improves serum lipids in patients with lysosomal acid lipase deficiency. J Hepatol. 2014;61:1135-42.

Sjouke et al. Hypercholesterolaemia and hepatosplenomegaly as manifestations of CESD.