Netherlands The Journal of Medicine

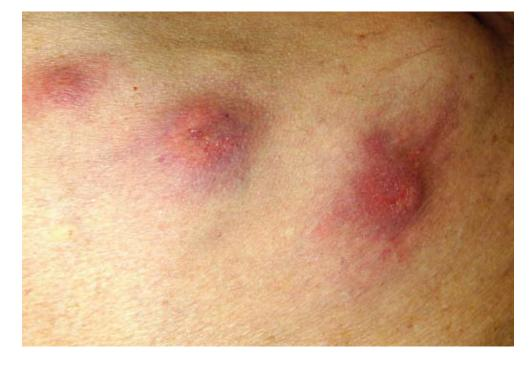

PHOTO QUIZ: Skin lesions as a first presentation, see page 264

Antithyroid drug regimens before and after ¹³¹I-therapy IGA nephropathy Cardiac complications after mediastinal irradiation 50 years Netherlands Journal of Medicine

JUNE 2008, VOL. 66, NO. 6, ISSN 0300-2977

Netherlands The Journal of Medicine

MISSION STATEMENT

The mission of the journal is to serve the need of the internist to practise up-to-date medicine and to keep track with important issues in health care. With this purpose we publish editorials, original articles, reviews, controversies, consensus reports, papers on speciality training and medical education, book reviews and correspondence.

EDITORIAL INFORMATION

Editor in chief

Anton F.H. Stalenhoef, Radboud University Nijmegen Medical Centre, Department of General Internal Medicine, Nijmegen, the Netherlands

Associate editors

Joost P.H. Drenth, Nijmegen, the Netherlands Jack F.M. Wetzels, Nijmegen, the Netherlands Theo Thien, Nijmegen, the Netherlands

Editorial board

J.V. Bonventre, Massachusetts, USA H. Brunner, Nijmegen, the Netherlands S.A. Danner, Amsterdam, the Netherlands J.T. van Dissel, Leiden, the Netherlands J.P. Droz, Lyon, France R.O.B. Gans, Groningen, the Netherlands A.R.J. Girbes, Amsterdam, the Netherlands D.E. Grobbee, Utrecht, the Netherlands D.L. Kastner, Bethesda, USA R.B.M. Landewé, Maastricht, the Netherlands M.M. Levi, Amsterdam, the Netherlands B. Lipsky, Seattle, USA R.L.J.F. Loffeld, Zaandam, the Netherlands Ph. Mackowiak, Baltimore, USA J.W.M. van der Meer, Nijmegen, the Netherlands G. Parati, Milan, Italy A.J. Rabelink, Leiden, the Netherlands D.J. Rader, Philadelphia, USA J.A. Romijn, Leiden, the Netherlands J.L.C.M. van Saase, Rotterdam, the Netherlands P. Speelman, Amsterdam, the Netherlands C.D.A. Stehouwer, Maastricht, the Netherlands E. van der Wall, Utrecht, the Netherlands R.G.J. Westendorp, Leiden, the Netherlands

Editorial office 'The Netherlands Journal of Medicine' Geeralien Derksen-Willemsen Radboud University Nijmegen Medical Centre Department of General Internal Medicine 463 PO Box 9101 6500 HB Nijmegen The Netherlands Tel.: +31 (0)24-361 04 59 Fax: +31 (0)24-354 17 34 E-mail: g.derksen@aig.umcn.nl http://mc.manuscriptcentral.com/nethjmed

CITED IN

Biosis database; embase/excerpta medica; index medicus (medline) science citation index, science citation index expanded, isi alerting services, medical documentation services, current contents/clinical medicine, PubMed.



Contents

EDITORIAL

H.P.E. Peters, L.B. Hilbrands, J.F.M. Wetzels
REVIEW
Mini-review on cardiac complications after mediastinal irradiation fo Hodgkin lymphoma
S. van Rijswijk, M.A.J.M. Huijbregts, E. Lust, R.J.M. Strack van Schijndel
ORIGINAL ARTICLES
Antithyroid drug regimens before and after ¹³¹ I-therapy for
hyperthyroidism: evidence-based?
G.S. Mijnhout, A.A.M. Franken
Clinical course and prognostic factors of clinically early IgA
nephropathy
P. Shen, L. He, D. Huang
CASE REPORTS
Papillary carcinoma in struma ovarii: an unusual presentation
J.F.C. Tomee, P.F.M. van der Heijden, J.H.W. van den Hout, M. Brinkhuis, Th.F. Veneman
Malignant aldosterone-producing adrenal tumour: reoccurrence with
glucocorticoid excess without hyperaldosteronism
E.M. Abma, P.M. Kluin, R.P.F. Dullaart
Goserelin-induced transient thyrotoxicosis in a hypothyroid woman o
L-thyroxine replacement
A.C. van Bon, W.M. Wiersinga
MONTHLY NJM ONLINE HITLIST
For all articles published in March 2008
LETTERS TO THE EDITOR
Insulin requirement after one year of insulin therapy in type 2 diabe
patients dependent on fasting C-peptide
G. Biesenbach, G. Bodlaj, H. Pieringer, A. Raml
The utility of genetic testing in the diagnosis of familial Mediterranea
fever
M. Tischkowitz
PHOTO QUIZZES
An unusual cause of cervical lymphadenopathies
An unusual cause of cervical lymphadenopathies M. Sagit, I. Akin, B.O. Elverici, C. Yurdakul
M. Sagit, I. Akin, B.O. Elverici, C. Yurdakul Skin lesions as a first presentation
M. Sagit, I. Akin, B.O. Elverici, C. Yurdakul
M. Sagit, I. Akin, B.O. Elverici, C. Yurdakul Skin lesions as a first presentation

no part of this publication may be reproduce stored in a retrieval system or transmitted in form or by any means, electronic, mechani photocopying, recording or otherwise, with prior written permission of the publis Permission may be sought directly from Zuiden Communications B.V.

Photocopying Single photocopies of single articles may be n Single photocopies of single articles may be m for personal use as allowed by national copyr laws. Permission of the publisher and payn of a fee is required for all other photocopy including multiple or systematic copying, cop for advertising or promotional purposes, re-and all forms of document delivery. Special r are available for educational institutions that t to make hotocopies for non-profit education to make photocopies for non-profit educati classroom use.

Derivative works

Derivative works Subscribers may reproduce tables of conte or prepare lists of articles including abstri-for internal circulation within their instituti Permission of the publisher is required for resal distribution outside the institution. Permissio the publisher is also required for all other deriva works, including compilations and translation

Electronic storage Permission of the publisher is required to stor use electronically any material contained in journal, including any article or part of an artic

Responsibility No responsibility is assumed by the publishe No responsibility is assumed by the publishe any injury and/or damage to persons or prop as a matter of product liability, negligence otherwise, or from any use or operation any methods, products, instructions or ic contained in the material herein. Because the rapid advances in the medical scien independent verification of diagnoses and o decages is advised

Independent verification of olagnoses and c dosages is advised. Although all advertising material is expect to conform to ethical (medical) standa inclusion in this publication does not constitu guarantee or endorsement of the quality or v of such product or of the claims made of it by monufacturer. manufacturer.

Subscriptions General information An annual subscription to The Netherlands Jour of Medicine (ISSN 0300-2977) consists of 11 issu Issues within Europe are sent by standard r and outside Europe by air delivery. Cancellati should be made, in writing, at least two mor before the end of the year.

Subscription fee

Subscription jee The annual subscription fee within Europe is € for the USA € 698 and for the rest of the w € 803. Subscriptions are accepted on a prej basis only and are entered on a calendar basis. basis.

Payment method

Payment method Please make your cheque payable to Van Zui Communications B.V., PO Box 2122, 2400 Alphen aan den Rijn, the Netherlands or you transfer the fee to ING Bank, account num 67.89.1 0.872, Castellumstraat 1, Alphen aan Rijn, the Netherlands, swift-code: ING BNL 2A. not forget to mention the complete address delivery of the Journal.

Claims

Claims for missing issues should be made wi two months of the date of dispatch. Missing iss will be mailed without charge. Issues clair beyond the two-month limit must be prepai back copy rates.

Orders, preprints, advertising, changes in addwress, author or general enquiries Please contact the publisher.

Van Zuiden Communications B.V.

PO Box 2122 2400 CC Alphen aan den Rijn The Netherlands Tel.: +31 (0)172-47 61 91 Fax: +31 (0)172-47 18 82 E-mail: njm@zuidencom.nl Internet: www.njm-online.nl

Glomerular haematuria: not so benign?

H.P.E. Peters^{*}, L.B. Hilbrands, J.F.M. Wetzels

Department of Nephrology 464, Radboud University Nijmegen Medical Centre, Nijmegen, the Netherlands, *corresponding author: tel.: +31 (0)24-361 47 61, fax: +31 (0)24-354 00 22, e-mail: h.peters@aig.umcn.nl

INTRODUCTION

Isolated haematuria is a frequent finding in routine clinical practice. In most cases haematuria is caused by glomerular disorders, in particular IgA nephropathy (23 to 75%), thin basement membrane nephropathy (5 to 35%), and non-IgA mesangioproliferative glomerulonephritis (9 to 24%).¹⁻⁵ Prognosis is considered to be good in these patients provided proteinuria, hypertension, and renal insufficiency are absent. Hence the term benign glomerular haematuria has been used to describe this condition. In many parts of Europe and the USA a renal biopsy is considered unnecessary in these patients, and they are referred to their general physician for life-long (bi)annual monitoring of serum creatinine concentration, proteinuria and blood pressure.

In this issue of the Netherlands Journal of Medicine, Shen *et al.* present their analysis of patients with clinically early IgA nephropathy, defined as biopsy-proven IgA nephropathy with haematuria and no or minimal proteinuria, normal blood pressure, and normal renal function.⁶ The authors show that after a mean follow-up of ten years progressive renal failure occurred in up to 24% of patients.

What lessons can be learned from these data and should we adopt a more vigorous renal biopsy policy?

HAEMATURIA IS A COMMON PROBLEM

In China and other Asian countries screening programmes are used to identify persons with minimal urinary abnormalities. Shen *et al.* report a prevalence of haematuria in the screened population of 8.5%. Similar prevalence rates have been reported for the European population, with a range of 0.8 to 16.1%.⁷ This wide range results from the variance in age and sex distribution of the populations studied and whether the diagnosis was based on dipstick test alone or also on microscopic examination of the urinary sediment.

IMPORTANT TO DIFFERENTIATE BETWEEN GLOMERULAR AND NONGLOMERULAR HAEMATURIA

Although microscopic haematuria is generally of glomerular origin, it is important to exclude urological causes. The latter is even more important in the elderly, where haematuria more often results from malignancies such as bladder carcinoma. Shen *et al.* performed urological investigations in all patients with haematuria to exclude urological causes. Of note, the authors do not mention the urinary sediment as an important tool to differentiate between glomerular and nonglomerular haematuria. Glomerular haematuria is characterised by the presence of dysmorphic erythrocytes, whereas in urological diseases monomorphic erythrocytes are observed. Moreover, the presence of erythrocyte casts is virtually pathognomonic for glomerular haematuria.

In a study designed to evaluate the significance of dysmorphic erythrocytes in the urinary sediment for discrimination between urological and nephrological causes of haematuria, the percentage of dysmorphic erythrocytes was determined in urine samples of 107 patients with known glomerular or urological haematuria.8 When different thresholds for the number of dysmorphic erythrocytes were chosen, a percentage of dysmorphic erythrocytes of 40% or less had a sensitivity of 100% and a specificity of 67% to diagnose urological haematuria. In other words when using this threshold no urological causes of haematuria would be missed, although 33% of patients with glomerular haematuria would falsely be presumed to suffer from an urological disease and might therefore unnecessarily be subjected to urological investigations. When the presence of erythrocyte casts was also considered a criterion for nephrological pathology, the specificity to diagnose urological pathology rose to 88.1% while sensitivity remained 100%. Importantly, when urinary sediment is not performed as initial diagnostic procedure in the evaluation of haematuria, the number of patients who are unnecessarily exposed to urological examinations will be much higher.9

Thus, a thorough investigation of the urinary sediment by an experienced technician or physician according to strict criteria is a reliable aid in determining the optimal strategy to be followed in patients with haematuria. Adopting an approach for the evaluation of haematuria which includes initial screening of the urinary sediment prevents many unnecessary, expensive and often invasive urological tests.

PROTEINURIA, NOT HAEMATURIA, DETERMINES RENAL OUTCOME

Shen *et al.* observed that 24% of patients developed renal insufficiency (defined as estimated GFR <60 ml/min/1.73 m²) during follow-up. Similar results were reported by Szeto *et al.* who studied a cohort of 72 patients with IgA nephropathy, haematuria and minimal proteinuria.¹⁰ After a median follow-up period of seven years, more than 40% of the patients had evidence of progressive renal injury as determined by proteinuria (33%), hypertension (26%) or impaired renal function (7%). Other studies have also shown that haematuria is an independent risk factor for the development of chronic kidney disease.¹¹ Taken together, these data suggest that patients with glomerular haematuria have a less favourable prognosis. Thus, haematuria might not be so benign after all.

When the data are scrutinised in more detail, it appears that patients with persistently isolated haematuria do not develop renal insufficiency. In fact, it is proteinuria that counts. In the study by Shen et al. progressive renal failure only occurred in patients who had proteinuria at baseline or developed proteinuria during follow-up. Similar observations were made by other investigators studying the prognosis of patients with asymptomatic haematuria.^{1,2,4,5,10} In these studies, approximately 10% of the patients developed proteinuria during the follow-up period. While 10 to 15% of the patients with proteinuria subsequently developed renal insufficiency, none of the patients with persistent isolated haematuria exhibited a decline of renal function. Thus, impairment of renal function only occurred in patients who had developed proteinuria and often also hypertension. Consequently, a renal biopsy will not aid in the management of patients with haematuria with no or only slight proteinuria. Current practice consisting of life-long follow-up with monitoring of blood pressure and proteinuria at regular intervals will allow timely identification of those patients with haematuria at risk for progression to renal insufficiency. Postponing a renal biopsy until proteinuria becomes evident is therefore justified, particularly since renal biopsy is an invasive procedure with a small but significant risk of complications.

In the study by Shen *et al.* most patients with progression (91%) developed proteinuria >1 g/day. Of note, this level of proteinuria was also the threshold for progression in a recent study by Reich *et al.*¹² These authors reported the clinical course in 542 patients with IgA nephropathy. Patients received variable treatment regimens. It appeared that if proteinuria was lowered to values below I g/day no progression occurred.

PREDNISONE TREATMENT MAY BE EFFECTIVE

Reduction of proteinuria is the mainstay of treatment in patients with IgA nephropathy. It is evident that the natural history of IgA nephropathy can indeed be modified by therapeutic interventions with either ACE inhibitors,13,14 angiotensin II-receptor blockers (ARBs),15 or the combination of these drugs.¹⁶ Kobayashi *et al.* have pointed to the benefits of steroid therapy in patients with IgA nephropathy.^{17, 18} The best rationale for corticosteroids in patients with IgA is derived from a randomised controlled trial in patients with a glomerular filtration rate greater than 70 ml/min and proteinuria between 1 to 3.5 g/ day.19,20 Patients were assigned randomly to supportive therapy only or additional corticosteroids. After ten-year follow-up, serum creatinine levels had doubled in one of 43 patients in the steroid group vs 13 of 43 in the control group (p<0.01). After one year, in 11 (26%) of the treated patients proteinuria had decreased below 0.5 g/day. Whether these results can be generalised has been questioned since in the study by Pozzi *et al.* only six patients in each group were treated with ACE inhibitors. Shen et al. add some useful information. They treated all patients with proteinuria with ACE inhibitors and/or ARBs. If despite this treatment proteinuria exceeded the level of I g/day additional prednisone therapy was advised. Overall, 52 of 177 patients received prednisone. The majority of patients responded to prednisone and no less than 66% of the prednisone-treated patients achieved a complete remission defined as proteinuria below 0.15 g/day. Thus, also in patients on ACE inhibitor treatment prednisone may be effective.

CONCLUSION

IgA nephropathy is a common cause of isolated microscopic haematuria. The clinical course of patients with IgA nephropathy and isolated haematuria is quite variable, and up to 20% of patients will progress to ESRD in 20 years.²¹ A policy of biopsying all such patients is not without risk and does not influence therapy. All patients need to be carefully followed for the development of proteinuria and/

Peters, et al. Glomerular haematuria.

or hypertension as signs of future progression. Obviously, many patients will be followed unnecessary. Ideally, in the near future, it should be possible to identify those patients who are at risk for progression with a noninvasive test using more sophisticated biomarkers.

REFERENCES

- Yamagata K, Yamagata Y, Kobayashi M, Koyama A. A long-term follow-up study of asymptomatic hematuria and/or proteinuria in adults. Clin Nephrol 1996;45:281-8.
- Nieuwhof C, Doorenbos C, Grave W, et al. A prospective study of the natural history of idiopathic non-proteinuric hematuria. Kidney Int 1996;49:222-5.
- McGregor DO, Lynn KL, Bailey RR, Robson RA, Gardner J. Clinical audit of the use of renal biopsy in the management of isolated microscopic hematuria. Clin Nephrol 1998;49:345-8.
- 4. Chow KM, Kwan BC, Li PK, Szeto CC. Asymptomatic isolated microscopic haematuria: long-term follow-up. QJM 2004;97:739-45.
- Kovacevic Z, Jovanovic D, Rabrenovic V, Dimitrijevic J, Djukanovic J. Asymptomatic microscopic haematuria in young males. Int J Clin Pract 2008;62:406-12.
- 6. Shen P, He L, Huang D. Clinical course and prognostic factors of clinically early IgA nephropathy. Neth J Med 2008;66:242-7.
- Cohen RA, Brown RS. Clinical practice. Microscopic hematuria. N Engl J Med 2003;348:2330-8.
- van der Snoek BE, Hoitsma AJ, van Weel C, Koene RA. [Dysmorphic erythrocytes in urinary sediment in differentiating urological from nephrological causes of hematuria]. Ned Tijdschr Geneeskd 1994;138:721-6.
- Huussen J, Koene RA, Meuleman EJ, Hilbrands LB. Diagnostic approach in patients with asymptomatic haematuria: efficient or not? Int J Clin Pract 2006;60:557-61.

- Szeto CC, Lai FM, To KF, et al. The natural history of immunoglobulin a nephropathy among patients with hematuria and minimal proteinuria. Am J Med 2001;110:434-7.
- 11. Iseki K, Iseki C, Ikemiya Y, Fukiyama K. Risk of developing end-stage renal disease in a cohort of mass screening. Kidney Int 1996;49:800-5.
- Reich HN, Troyanov S, Scholey JW, Cattran DC. Remission of proteinuria improves prognosis in IgA nephropathy. J Am Soc Nephrol 2007;18:3177-83.
- Coppo R, Peruzzi L, Amore A, et al. IgACE: a placebo-controlled, randomized trial of angiotensin-converting enzyme inhibitors in children and young people with IgA nephropathy and moderate proteinuria. J Am Soc Nephrol 2007;18:1880-8.
- Praga M, Gutierrez E, Gonzalez E, Morales E, Hernandez E. Treatment of IgA nephropathy with ACE inhibitors: a randomized and controlled trial. J Am Soc Nephrol 2003;14:1578-83.
- Li PK, Leung CB, Chow KM, et al. Hong Kong study using valsartan in IgA nephropathy (HKVIN): a double-blind, randomized, placebo-controlled study. Am J Kidney Dis 2006;47:751-60.
- Nakao N, Yoshimura A, Morita H, Takada M, Kayano T, Ideura T. Combination treatment of angiotensin-II receptor blocker and angiotensinconverting-enzyme inhibitor in non-diabetic renal disease (COOPERATE): a randomised controlled trial. Lancet 2003;361:117-24.
- 17. Kobayashi Y, Hiki Y, Kokubo T, Horii A, Tateno S. Steroid therapy during the early stage of progressive IgA nephropathy. A 10-year follow-up study. Nephron 1996;72:237-42.
- Kobayashi Y, Fujii K, Hiki Y, Tateno S. Steroid therapy in IgA nephropathy: a prospective pilot study in moderate proteinuric cases. Q J Med 1986;61:935-43.
- 19. Pozzi C, Bolasco PG, Fogazzi GB, et al. Corticosteroids in IgA nephropathy: a randomised controlled trial. Lancet 1999;353(9156):883-7.
- Pozzi C, Andrulli S, Del VL, et al. Corticosteroid effectiveness in IgA nephropathy: long-term results of a randomized, controlled trial. J Am Soc Nephrol 2004;15:157-63.
- 21. D'Amico G. Natural history of idiopathic IgA nephropathy and factors predictive of disease outcome. Semin Nephrol 2004;24:179-96.

Peters, et al. Glomerular haematuria.

REVIEW

Mini-review on cardiac complications after mediastinal irradiation for Hodgkin lymphoma

S. van Rijswijk¹, M.A.J.M. Huijbregts², E. Lust¹, R.J.M. Strack van Schijndel¹

Departments of ¹Intensive Care and ²Cardiothoracic Surgery, VU University Medical Centre, PO Box 7057, 1007 MB Amsterdam, the Netherlands, ^{*}corresponding author

ABSTRACT

We present a 62-year-old man who over the years developed almost all the possible cardiac complications of radiation therapy after treatment of a Hodgkin's lymphoma. A review of the literature and a summary of treatment options for cardiac complications after irradiation of the mediastinum for Hodgkin's lymphoma are presented.

KEYWORDS

Cardiac complications, Hodgkin's lymphoma, irradiation

CASE REPORT

A 62-year-old male patient was admitted to our hospital for planned re-re-coronary artery bypass grafting (CABG), as well as mitral and aortic valve replacement.

In 1974, a large mass in the patient's right cervical region and a collection of smaller lymph nodes in the left cervical region were discovered. A biopsy of the mass in the right cervical region was taken. Histological examination showed Hodgkin's lymphoma (HL) of mixed cellularity subtype. Neither involvement of any other lymph node region on either side of the diaphragm, nor involvement of the spleen or of any extralymphatic organ was discovered. The patient was classified as stadium IIA.

The lymphoma was primarily treated with mantle field irradiation (exact dose and duration of treatment unknown), involving the right and left cervical regions, both armpit regions and the mediastinum. In addition, the para-aortic lymph nodes and the spleen were irradiated. After initial irradiation therapy, the patient was treated with vinblastine sulphate injections for two years in the setting of a clinical trial. Treatment was completed after 2.5 years and the patient was declared to be in total remission. For the patient's medical history until the present admittance we refer to *table 1*.

In April 2006 the patient presented with complaints of progressive dyspnoea, oedema and weight gain. He had never smoked, nor did he have any other risk factors for cardiovascular disease. On physical examination a rough systolic murmur III/VI over the aortic valve, the apex and the carotid area was heard; auscultation of both lungs revealed fine rales. Pretibial oedema was present. The chest X-ray showed an increased heart-thorax ratio and transoesophageal echocardiography (TEE) revealed a moderate decrease in left ventricular function, thickening

	TT 1 1 1 1 1 1 1 1 1 TT 4
1974	Hodgkin's disease stadium IIA Mantle field irradiation Irradiation of para-aortic lymph nodes and spleen Vinblastine sulphate therapy
1976	Total remission
1993	Unstable angina pectoris Coronary angiography: right-sided one-vessel disease Therapy: CABG (AO-RPL-RPD)
1998	Sick sinus syndrome Therapy: DDD-R pacemaker
2000	Progressive dyspnoea ECG: left bundle branch block (consistent with DDD-R pacemaker) Doppler/TEE: grade 3 mitral valve regurgitation. Coronary angiography: critical stenosis left main coronary artery Therapy: re-CABG (AO-MO-D-LIMA-LAD) + mitra valve repair
2003	Transient ischaemic attack of the brain
2005	Revision of pacemaker system to bi-ventricular pacemaker with one electrode in the right ventricle- outflow tract Admitted to hospital three times with signs and symptoms of right- and left-sided heart failure

of the mitral valve with grade 2 mitral valve regurgitation resulting from dilatation of the valve ring and severe calcifications of the aortic valve with an aortic valve area of 0.6 cm². Coronary angiography showed a 60% stenosis of the main stem of the left coronary artery (LCA) and severe proximal calcifications of the left anterior descending artery (LAD). The right coronary system showed several sites of severe stenosis of the grafts.

Although aortic valve replacement was indicated this would mean a third, high-risk operation on a patient with previous radiation therapy of the mediastinum, and the intervention was therefore postponed whilst conservative therapy was intensified.

Progressive dyspnoea and four episodes of collapse of cardiac origin led to readmission. Atrial fibrillation secondary to severe right- and left-sided cardiac failure with dilatation of both sides of the heart was diagnosed.

At this point surgery to undergo re-re-CABG, aortic and mitral valve replacement was considered inevitable to improve the patient's condition. The intervention was complicated because of a constrictive pericarditis, showing multiple sites of calcifications and adherence of previously constructed venous grafts. A new grafting procedure was therefore technically impossible. The aortic and mitral valves were replaced and an intra-aortic balloon pump was inserted.

The postoperative period was complicated by acute renal failure for which continuous veno-venous haemodiafiltration (CVVH) was started. During treatment on the ICU the patient developed pneumonia with *Streptococcus pneumoniae* and *Pseudomonas* bacteria. In spite of circulatory support with inotropic agents and treatment of the infectious complications, the patient developed a refractory cardiogenic shock and multiple organ failure. The patient died as a result of this condition.

Histopathology of both the aortic and mitral valves showed fibroid and mucoid degenerative changes and calcifications with sites of chronic infiltrations secondary to these changes.

DISCUSSION

Cardiovascular complications after treatment for Hodgkin's lymphoma can arise due to both radiation therapy and chemotherapy.

Cardiotoxicity following chemotherapy is mainly associated with the use of anthracycline. This drug causes direct damage to the myoepithelium and cardiotoxicity is strongly associated with the cumulative dose.¹

From the use of vinblastine sulphate alone, no direct toxic effects on the heart have been described.

Radiation injury may develop acutely or over the course of several years after exposure and typically leads to progressive

tissue fibrosis, necrosis, atrophy and vascular damage. The spectrum of mediastinal injury is wide, ranging from minor fibrosis to heavy scarring and fusion of mediastinal structures with extensive cardiac and great vessel disease.² Radiation-induced cardiac damage is the next most frequent cause of treatment-related morbidity after second malignancies in HL and accounts for 25% of mortality in cured patients. Cardiovascular complications depend upon the total radiation dose, the percentage of the heart that is being irradiated and the fractionation scheme, dose per fraction and field size.³⁻⁵

Aleman *et al.* studied the primary cause of death of patients who had been treated for HL before the age of 41, between 1965 and 1987. Increased absolute and relative risks (RRs) of death resulting from cardiovascular disease and myocardial infarction were found. The RRs were especially increased in patients treated before the age of 21. Consistent with other studies, a declining trend of these specific RRs was observed with advancing age. This may be due to the strong increase in baseline risk for cardiovascular disease and myocardial infarction with advancing age in the general population.⁵

This same group studied the risk factors for cardiovascular disease in patients who were treated for HL and who survived at least five years after treatment. Compared with the general population, the incidence of valvular disease, myocardial infarction and congestive heart failure was shown to be three- to five-fold increased after treatment for HL. Mediastinal radiotherapy is associated with a significant two- to seven-fold increase in the risk of myocardial infarction, angina pectoris, congestive heart failure and valvular disorders.⁶

Cardiovascular risk factors in general, such as hypertension, hyperlipidaemia, obesity, diabetes mellitus, (history of) smoking and a positive family history may contribute to the risk of developing cardiac complications. Also, cardiovascular complications can occur indirectly, as irradiation of the renal region whilst treating para-aortic nodes and spleen can cause hypertension.⁵

In the following section the cardiac complications after radiation therapy will be discussed in more detail.

Pericarditis

Approximately 20 to 40% of patients who have received mediastinal radiation therapy develop pericarditis; the incidence is proportional to dose and treatment volume.^{3,7} Acute radiation pericarditis usually develops a few weeks after treatment; chronic pericarditis can occur five to ten years after treatment even if the patient did not suffer from acute pericarditis.

The pericardium becomes thickened as a result of fibroid changes; the vasculature within the pericardium shows characteristic changes leading to increased vascular permeability.³ Constrictive pericarditis has been reported

to be a marker for greater radiation injury to the heart and is associated with ventricular diastolic dysfunction and high mortality.²

Pericarditis is treated with nonsteroidal anti-inflammatory agents and drainage of the pericardial effusion if the patient is severely compromised. For recurrent symptomatic pericardial effusion, pericardial fenestration or pericardiectomy may be indicated. In case of constrictive pericarditis, pericardiectomy seems to be an effective form of therapy.^{3,8}

Arrhythmias

A wide variety of arrhythmias either as a result of direct damage to the cardiac conduction system or as a result of dysfunction of the autonomic regulatory functions after chest irradiation have been described: QT-interval prolongation, sick sinus syndrome, all grades of heart block, and loss of circadian and respiratory phasic heart rhythms.³ Crestanello *et al.* reported a prevalence of 27% of patients requiring a pacemaker as a result of damage to the conduction system after irradiation of the mediastinum.²

Coronary vasculature

Cardiovascular calcification is a strong marker of the presence of atherosclerosis and occurs in patients after mediastinal radiotherapy for HL at a relatively young age. Coronary artery disease occurs almost exclusively in patients with other cardiac risk factors.⁹ A prevalence of 55% of patients with coronary artery disease after mediastinal irradiation has been reported.²

Osteal stenosis is typical for radiation-induced coronary artery disease. Subtle differences from common atherosclerosis are typical for radiation-induced atherosclerosis: subintimal fibrosis, proliferation and paucity of lipid in the atherosclerotic plaque.^{8,10}

Usually the right coronary and left anterior descending coronary arteries are included in a common mantle radiation field, typically resulting in stenosis of these vessels.

Percutaneous transluminal coronary angioplasty alone appears to have a high rate of restenosis.⁸ Surgical arterial revascularisation using one or both internal thoracic arteries has good long-term results.¹¹

In a retrospective analysis, early and late results of coronary artery bypass grafting for the treatment of ischaemic heart disease after mediastinal radiation therapy were studied. The mean interval between mediastinal radiation therapy and CABG was approximately 15 years. A substantial number of the included patients needed concomitant valve surgery. Early results such as operative mortality, sternal wound infection, and one to five year survival were good. Late survival was limited by malignancy, recurrent or new, and by the development of valvular disease (30%) and heart failure. No cases of re-CABG were mentioned in this study.¹²

Noncoronary atherosclerotic vascular disease

The overall estimated incidence of noncoronary atherosclerotic vascular disease in HL survivors after radiation therapy is 7.4%, including carotid artery stenosis and subclavian artery stenosis.

Aortic calcification secondary to atherosclerotic changes typically occurs in patients over 60 years of age, and is characteristically present in the aortic arch. In various studies, aortic calcification after radiation of the mediastinum has been described to occur typically in the ascending aorta, as this site is probably more vulnerable to radiation injury due to its location more anteriorly than the aortic arch.¹⁰

Valvular dysfunction

Cardiac valve disease develops in approximately 60% of patients with previous radiation therapy of the mediastinum and is an important source of long-term morbidity among HL survivors. This condition is progressive, with clinically important valvular dysfunction increasing with time after radiation and being more severe when radiation has taken place at a younger age. Most patients are asymptomatic with valve regurgitation being more prevalent than valve stenosis. Fibrosis and calcification are typical changes of the cardiac valves that have been reported after radiation therapy, often with progression to heart failure and death.^{2,9,10}

Left-sided valvular radiation disease is predominant.⁴ Heidenreich *et al.* reported that abnormalities of the aortic valve were more common than abnormalities of the mitral and tricuspid valves after irradiation of the mediastinum. The increased incidence of aortic valve involvement is most probably the result of its location nearer to the mediastinal radiation field than the other valves mentioned.⁷

In patients with cardiac valve disease and no previous radiation therapy of the mediastinum, preservation of the native valve by surgical repair is associated with better outcome in long-term survival, preservation of ventricular function, and freedom from reoperation, thromboembolism and anticoagulant-associated morbidity. Crestanello *et al.* were the first to examine whether these advantages of valve repair were also present in patients with radiation-associated mitral and tricuspid valve disease. They studied 22 patients who had mitral or tricuspid valve repair from 1976 to 2001.² Early results at five years after operation showed overall survival of 66%, freedom from cardiac death and from valve reoperation or cardiac valve transplantation of 85 and 88% respectively.

Durability of valve repair in long-term survivors was limited as severe dysfunction of the repaired valve developed in one third of the patients, resulting in reoperation in 16%. Progression of coronary artery disease and myocardial and valve fibrosis may contribute to progressive deterioration of cardiac valve function, irrespective of a successful initial repair. It was suggested that valve replacement might be preferable over valve repair in this specific group of patients.

Cardiac failure

Diffuse interstitial fibrosis occurring after relatively low doses of radiation alters the compliance of the myocardium. These changes will lead to both systolic and diastolic dysfunction, giving rise to dilated, restrictive or hypertrophic cardiomyopathy.³

Systolic function as measured by fractional shortening has been reported to be slightly lower in asymptomatic patients after irradiation compared with community controls.¹³ Nearly all patients with systolic dysfunction have some degree of concomitant diastolic dysfunction, specifically, impaired relaxation and variable decreases in ventricular compliance.¹⁴

In a study by Heindenreich *et al.* the prevalence of diastolic dysfunction in asymptomatic patients after mediastinal radiation was 14%. The authors showed that patients with diastolic dysfunction had decreased cardiac event-free survival and were more likely to have stress-induced ischaemia than patients with normal diastolic function.¹³ Both systolic and diastolic dysfunction may partially be explained by an increase in myocardial fibrosis after irradiation, but also by other factors contributing to cardiac failure such as ischaemic and valvular heart disease after irradiation of the mediastinum.

Heart transplantation for radiation-induced end-stage heart failure was reported in a study done by Handa *et al.* in 2000. The early results of this study were positive with all four patients surviving 48 months after transplantation. At that time all the patients were free from a new second malignancy and recurrence of the original disease as well.¹⁵

CONCLUSION

In our patient almost all the possible cardiac complications after radiation therapy of the mediastinum are represented.

Mediastinal irradiation for Hodgkin's disease can cause damage to all the different anatomic structures of the mediastinum, such as the chest wall, pleura, and lung, diaphragm, oesophagus and the heart and great vessels. Radiation-induced injury of the heart develops over the course of years and is usually more severe with high mediastinal doses (total dose and dose per fraction), minimal protective cardiac blocking and when radiation is given at younger age.

The attending physician should be aware of the possible acute and late cardiac complications of treatment for HL and distinguish them from cardiac disease with another underlying mechanism. Treatment should be tailored towards the experience given in the medical literature.

REFERENCES

- 1. Aleman BMP. In: Thesis Optimizing treatment of patients with Hodgkin's lymphoma. Amsterdam: Buijten en Schipperheijn, 2007. p. 19-20.
- 2. Crestanello JA, McGregor CGA, Danielson GK, et al. Mitral and tricuspid valve repair in patients with previous mediastinal radiation therapy. Ann Thorac Surg 2004;78:826-31.
- 3. Gaya AM, Ashford RFU. Cardiac complications of radiation therapy. Clin Oncol 2005;17:153-9.
- Katz NM, Hall AW, Cerqueira MD. Radiation induced valvulitis with late leaflet rupture. Heart 2001;86:20.
- Aleman BMP, Belt-Dusebout AW van den, Klokman WJ, Veer MB van 't, Bartelink H, Leeuwen FE van. Long-term cause-specific mortality of patients treated for Hodgkin's lymphoma. J Clin Oncol 2003;21:3431-9.
- Aleman BMP, Belt-Dusebout AW van den, Bruin ML de, et al. Late cardiotoxicity after treatment for Hodgkin's lymphoma. Blood 2007;109:1078-86.
- Heindenreich PA, Hancock SL, Lee BK, Mariscal CS, Schnittger I. Asymptomatic cardiac disease following mediastinal irradiation. J Am Coll Cardiol 2003;743-9.
- 8. Veeragandham R, Goldin M. Surgical management of radiation-induced heart disease. Ann Thorac Surg 1998;65:1014-9.
- Hull MC, Morris CG, Pepine CJ, Mendenhall NP. Valvular dysfunction and carotid, subclavian, and coronary artery disease in survivors of Hodgkin lymphoma treated with radiation therapy. JAMA 2003;290:2831-7.
- Apter S, Shemesh J, Raanani P, et al. Cardiovascular calcifications after radiation therapy for Hodgkin lymphoma: computed tomography detection and clinical correlation. Coron Artery Dis 2006;17:145-51.
- 11. Gansera B, Haschemi A, Angelis I, et al. Cardiac surgery in patients with previous carcinoma of the breast and mediastinal irradiation: is the internal thoracic artery graft obsolete? Thorac Cardiovasc Surg 1999;47:376-80.
- 12. Handa N, McGregor C, Danielson G, et al. Coronary artery bypass grafting in patients with previous mediastinal radiation therapy. J Thorac Cardiovasc Surg 1999;117:1136-42.
- Heidenreich PA, Hancock SL, Vagelos RH, Lee BK, Schnittger I. Diastolic dysfunction after mediastinal irradiation. Am Heart J 2005;150:977-82.
- Redfield M, Jacobsen SJ, Burnett JC, Mahoney DW, Bailey KR, Rodeheffer RJ. Burden of systolic and diastolic ventricular dysfunction in the community. Appreciating the scope of the heart failure epidemic. JAMA 2003;289:194-202.
- 15. Handa N, McGregor C, Daly R, et al. Heart transplantation for radiationassociated end-stage heart failure. Transpl Int 2000;13:162-5.

Van Rijswijk, et al. Cardiac complications after mediastinal irradiation for Hodgkin lymphoma.

Antithyroid drug regimens before and after ¹³¹I-therapy for hyperthyroidism: evidence-based?

G.S. Mijnhout^{*}, A.A.M. Franken

Department of Internal Medicine, Isala Clinics, Zwolle, the Netherlands, *corresponding author: tel.: + 31 (0)38-424 42 54, fax: +31 (0)38-424 33 67, e-mail: g.s.mijnhout@isala.nl

ABSTRACT

Background: In view of the new national guideline on thyroid dysfunction, the evidence base for current practice as well as the new guideline is assessed with regard to the use of antithyroid drugs (ATDs) before and after radioiodine (³¹I) therapy.

Methods: In December 2006, we surveyed 16 hospitals by telephone about different aspects of their antithyroid drug regimen: all eight academic centres and eight nonacademic teaching hospitals. The literature was searched for an evidence-based answer to each question in the inquiry.

Results: 13 of 16 hospitals (81%) use antithyroid drugs for pretreatment before ¹³¹I. ATDs are discontinued on average four days before 131 or diagnostic scan. However, 27% stop only three days beforehand, which may diminish the effect of ¹³¹I. Propylthiouracil (PTU) is also withdrawn four days before ¹³¹I, although the literature shows that PTU diminishes the effect of ¹³¹I even if it is stopped 15 days beforehand. Resumption of ATDs after ¹³¹I to prevent thyrotoxicosis is common practice (81%). One hospital (6%) never restarts ATDs, two (13%) only by indication. Adjunctive treatment consists of combination therapy in 93%, is usually resumed within two days after ¹³¹I therapy, and then continued for two to six months. Routine adjunctive treatment is not evidence-based and may be limited to a high-risk subset, especially elderly patients (>70 years) and patients with cardiac comorbidity. Resumption of ATDs within five to seven days after ¹³¹I may diminish the effect of ¹³¹I.

Conclusion: Antithyroid drug regimens in the Netherlands are heterogeneous. The evidence base of current practice and the new guideline are discussed.

KEYWORDS

Antithyroid drugs, hyperthyroidism, radioiodine therapy

BACKGROUND

In the Netherlands, Graves' hyperthyroidism is initially treated with antithyroid drugs (ATDs). In case of recurrence, radioactive iodine (131I) is usually the preferred definitive treatment. ATDs are often used before and after treatment with ¹³¹I for prevention of symptomatic hyperthyroidism. ATDs are withdrawn a few days before ¹³¹I therapy, because continuous use during ¹³¹I therapy diminishes radioiodine uptake into the thyroid gland by blocking the organification of iodine. This results in a substantial (up to 50%) reduction of the final cure rate, defined as hypothyroidism or euthyroidism 12 months after ¹³¹I therapy, based on fixed doses of radioiodine.¹⁻³ In most hospitals, resumption of ATDs following ¹³¹I therapy is common practice. Usually patients are treated for a period of two to three months after 131 I, because it can take six to eight weeks before the effect of ¹³¹I becomes noticeable. Between hospitals, ATD regimens appear to differ substantially, especially regarding the application of pretreatment, the withdrawal period before ¹³¹I therapy, resumption after 131 therapy and the time frame of the adjunctive treatment. The issue of a national guideline for treatment of hyperthyroidism, as well as the anticipated heterogeneity in ATD regimes used in the Netherlands, were reasons to audit the current practice. Our purpose is to compare current practice with the new guideline with regard to the use of antithyroid drugs before and after ¹³¹I, and to examine to what extent both practice and guideline are evidence-based.

MATERIALS AND METHODS

In December 2006, we surveyed 16 hospitals by telephone: all eight academic centres as well as eight nonacademic

teaching hospitals, each corresponding to a different academic region. The Chief of the Endocrinology Department was asked to answer the following questions:

- I. Do you use antithyroid drugs for pretreatment before or as adjunctive treatment after ¹³¹I therapy for hyperthyroidism?
- 2. Which antithyroid drug do you prefer?
- 3. How long before ¹³¹I therapy is methimazole withdrawn?
- 4. If propylthiouracil (PTU) is used, how long before ¹³¹I therapy is it withdrawn?
- 5. How long before ¹³¹I therapy is levothyroxine withdrawn?
- 6. Are antithyroid drugs resumed after ¹³I treatment? If yes, when? With or without levothyroxine? What is the time frame of the adjunctive treatment?
- 7. Does your hospital have its own guideline on this subject?
- 8. Are you in need of an evidence-based national guideline?

We made use of a standardised questionnaire, which was filled in for each telephone call.

In addition, the literature was searched for evidence-based answers to each question in the inquiry. PubMed was searched using the sensitive search strategy ((methimazole OR thiamazole OR carbimazole OR propylthiouracil OR antithyroid drug*) AND (radioiodine therapy OR radioactive iodine) AND (hyperthyroidism OR hyperthyroidism[mh])), which was limited by the therapy filter in 'clinical queries' and restricted to human and English. Reference lists of the identified studies were hand-searched for relevant publications. The retrieved articles were assessed for quality, resulting in levels of evidence and grades of recommendation.

RESULTS

Results of the inquiry

In 13 of 16 hospitals (81%) pretreatment with ATDs before ¹³¹I therapy is common practice. The ATD is discontinued three to 14 days before 131 or diagnostic scan (average 4 to 5 days), but 27% stop three days before ¹³¹I. Two hospitals (13%) use a withdrawal period longer than five days. There appear to be large differences between hospitals with regard to the withdrawal period of levothyroxine (from 3 days to 6 weeks, 77% stop less than four weeks before ¹³¹I). One hospital does not stop levothyroxine at all before ¹³¹I. The withdrawal period used for PTU does not differ from thiamazole. Resumption of ATDs after ¹³¹I therapy is standard practice in 13 hospitals (81%). One hospital (6%) never restarts ATDs, two (13%) only by indication. Adjunctive treatment after ¹³¹I consists of combination therapy in 93% and is usually resumed within two days after ¹³¹I therapy. Thereafter, ATDs are continued for six weeks to six months (very variable, on average four months). Eight hospitals (50%) do not have their own guideline on this subject. Twelve of 16 hospitals (75%) are in need of a national, evidence-based guideline.

Results of literature study

The extensive search in PubMed yielded 22 relevant articles. Four studies examined the influence of the withdrawal period of ATDs on the final outcome of 131I therapy.47 Examined withdrawal periods were 1, 4, 6 and 16 days. Only the studies assessing withdrawal periods of 4, 6 and 16 days before ¹³¹I were of sufficient methodological quality. Results show that a withdrawal period of four days is as good as no pretreatment, with regard to the final outcome of 131I. Another study, showing that a withdrawal period of three days is long enough to provide sufficient radioiodine uptake into the thyroid, was not taken into account because the final outcome of ¹³¹I was not a study endpoint.8 A recent meta-analysis suggests that antithyroid drugs increase failure rates of 131 When given in the week before or after ¹³¹I therapy, but no firm conclusions are drawn regarding the optimal interruption period of ATDs.9 Based on the available literature, we conclude that ATDs should be discontinued at least four days prior to ¹³¹I, otherwise the cure rate of ¹³¹I will be reduced. ¹³¹I dose regimens adapted to uptake rather than fixed doses of radioiodine may compensate for this effect. Five studies show that pretreatment with PTU is associated with a significant increase in the failure rate of ¹³¹I therapy, even if the drug is discontinued four to 15 days before ¹³¹I.¹⁰⁻¹⁴ The failure rate one year after a single dose of radioiodine is twofold when PTU is discontinued four to seven days before ¹³¹I, compared with no pretreatment or pretreatment with another antithyroid agent. A possible explanation may be that much higher doses of PTU are needed to achieve euthyroidism, resulting in larger radioprotective effects of PTU compared with thiamazole. However, thus far methimazole and PTU have never been compared head-to-head in a (randomised) clinical trial.

Little evidence is available on the withdrawal period of levothyroxine. Studies examining the effect of continuous use of levothyroxine during ¹³¹I therapy on the final cure rate are lacking. For patients it would be much easier if both thiamazole and levothyroxine could be stopped simultaneously. In toxic nodular goitre or toxic adenoma, stopping levothyroxine could even be harmful as this may lead to uptake of ¹³¹I in and radiation of healthy parts of the thyroid.

In most hospitals, resumption of ATDs following ¹³¹I therapy is common practice. Usually patients are treated for a period of two to three months after ¹³¹I, because it can take six to eight weeks before the effect of ¹³¹I becomes noticeable. Arguments in favour of this practice include prevention and treatment of symptomatic hyperthyroidism and thyrotoxicosis due to ATD withdrawal or radiation thyroiditis. The question arises if this is really necessary.

A small study shows that short-term increases in thyroid hormone levels occur primarily as a result of discontinuing antithyroid therapy rather than treatment with ¹³¹I itself.¹⁵ These results have been proved by two randomised controlled trials.^{16,17} The mean increase in free thyroxine (fT₄) levels after discontinuation of antithyroid therapy is 50 to 86%.15,16 Higher levels of thyroid-stimulating hormone (TSH) receptor autoantibodies at diagnosis are associated with increased worsening of thyrotoxicosis after stopping ATD treatment.16 Free T4 levels peak seven to 14 days after ¹³¹I therapy, after which the levels gradually decrease.^{17,18} Patients who are not pretreated do not experience an increase, but a 32% decrease in fT4 levels during the first two weeks after iodine treatment.¹⁶ Free T4 always stabilises during the first 30 days after ¹³¹I therapy.¹⁷ This period can be well bridged by a β -blocker, for example propranolol. We conclude that, based on the available literature, there is insufficient evidence for routine use of ATDs after ¹³¹I for prevention of symptomatic hyperthyroidism. We suggest limiting adjunctive treatment to a subset of patients with a high risk of thyrotoxicosis with clinical implications, especially elderly patients (above 70 years) and patients with cardiac comorbidity.

Several retrospective studies have consistently suggested that ATDs reduce therapeutic efficacy of ¹³¹I by their radioprotective properties, resulting in a greater rate of recurrence of hyperthyroidism.¹⁹ This finding is confirmed by a recent meta-analysis.9 The question is: how can ATDs inhibit the effect of 131 when the radioiodine has already been taken up by the thyroid? The mechanism is not fully understood. In vitro studies suggest that ATDs diminish the susceptibility of the thyroid to ionising radiation through their scavenger-like properties (inhibition of the production of hydrogen peroxide), which may hamper the intended cytogenetic damage induced by the ¹³¹I radiation.^{20,21} When ATDs can be resumed after ¹³¹I remains a matter of debate. It is not possible to draw firm conclusions based on the literature. The only randomised study on this subject shows that resumption of methimazole seven days after 131 therapy prevents the early and transient thyrotoxic phase, without interfering with the ultimate therapeutic efficacy of the ¹³¹I treatment.¹⁹ Resumption after five days may also be safe. Because studies examining a resumption period of three or four days are lacking, early resumption of ATDs within five days after ¹³¹I therapy should not be recommended as this may diminish the effect of ¹³¹I.

DISCUSSION

How evidence-based is the new guideline? Our study shows that ATD regimens before and after ¹³¹I for Graves' hyperthyroidism are very heterogeneous. The design of the inquiry may have limitations and it is obvious that we restricted our survey to endocrinologists. The results of the inquiry suggest that the new guideline on Thyroid Dysfunction will fulfil an important need. We hope that the guideline also contributes to more uniformity with regard to the use of ATDs around ¹³¹I therapy. The guideline pays attention to this subject in chapter II.3.3 (pages 28-29) with the following recommendations:²² I) Methimazole is preferred to PTU as pretreatment before ¹³¹I. If PTU is used, this should be withdrawn ten days before ¹³¹I treatment. 2) Methimazole (and levothyroxine) should be stopped from three days before to three days after ¹³¹I therapy. 3) Adjunctive treatment with ATDs is advised for a period of three months after ¹³¹I.

The message that PTU should be avoided as much as possible as pretreatment before ¹³¹I and, if used, should be stopped longer before ¹³¹I therapy than methimazole is important because current compliance to this relatively new evidence is poor. However, it is a matter of debate whether ten days is enough. Two studies show that the cure rate was still significantly reduced when PTU was discontinued 15 to 55 days before ¹³¹I therapy.^{12,13} Based on the available literature, our advice would be to stop PTU at least two weeks before ¹³¹I treatment.

With regard to withdrawal of methimazole before ¹³¹I, only a period of four days can be currently supported by good quality evidence. A withdrawal period of three days is advised in the new guideline. At the moment, it is not proven that a withdrawal period of only three days does not diminish the effect of the ¹³¹I therapy (without increasing the radioiodine dose). However, evidence that a three-day period is inferior to a four-day period is also lacking.

Evidence from two studies shows that resumption of ATDs seven days after ¹³¹I does not reduce the therapeutic efficacy of ¹³¹I;^{19,23} however a period shorter than five days may diminish the ultimate cure rate. A recent meta-analysis of RCTs shows that use of ATDs in the week before and after ¹³¹I is associated with an increased risk of treatment failure.⁹

Furthermore, the benefit of routine adjunctive treatment for a period of three months after ¹³¹I, which is common practice in the Netherlands, can be questioned. From a theoretical and practical point of view, this policy is effective for prevention of symptomatic hyperthyroidism. However, evidence from two randomised controlled trials suggests that ATDs after 131 have little additional value. The increase in fT4 occurs primarily as a result of discontinuing antithyroid therapy rather than ¹³¹I therapy and peaks within seven to 14 days. The incidence of exaggerated hyperthyroidism including thyroid storm after ¹³¹I is only 0.3%.9 The incidence of new onset atrial fibrillation after ¹³¹I is 0.2% with and 0.5% without ATDs.⁹ The number needed-to-treat for prevention of thyroid storm or atrial fibrillation would be 333. Instead of routine application of ATDs after 131 I, one may consider limiting adjunctive treatment to a subset of patients with a high risk of thyrotoxicosis with clinical implications, especially elderly

patients (>70 years) and patients with cardiac comorbidity. This would be a safe and cost-effective alternative, as most patients can be treated with a β -blocker only. An overview of our recommendations is shown in *table 1*.

Table 1. Evidence-based recommendations for improvement of antithyroid drug use around ¹³¹I therapy for hyperthyroidism (http://www.cebm.net/ levels_of_evidence.asp)

Grades	Recommendations	References
Grade A	Antithyroid drugs should be withdrawn at least 4 days before ¹³¹ I therapy in order to prevent treatment failure	5-7
Grade B	Pretreatment with propylthiouracil (PTU) diminishes the effectiveness of ¹³¹ I treatment, even if it is stopped 4 to 15 days before. If used, PTU should be stopped at least 2 weeks before ¹³¹ I therapy	10,11,13,14
Grade A	Routine adjunctive treatment with antithyroid drugs for prevention of symptomatic hyperthyroidism is not evidence-based	15-17
Grade A	Antithyroid drugs should not be restarted sooner than 7 days after ¹³¹ I therapy	9,20,22
Grade D	Resumption within 7 days may weaken the effect of ¹³¹ I, due to anti- oxidative properties and a decrease in thyroid metabolism	19

A C K N O W L E D G E M E N T S

We thank the following hospitals for their contribution to the inquiry: Academic Medical Center, Onze Lieve Vrouwe Gasthuis, VU Medical Center, Amsterdam; Medical Centre Alkmaar; University Medical Center Groningen; Medical Centre Leeuwarden; Leiden University Medical Center; Haga Hospital location Leyenburg, Den Haag; Maastricht University Hospital; Catharina Hospital, Eindhoven; Radboud University Nijmegen Medical Centre; Rijnstate Hospital, Arnhem; Erasmus MC location Dijkzigt, Rotterdam; University Medical Center Utrecht; Diakonessenhuis Utrecht.

REFERENCES

- Bonnema SJ, Bennedbaek FN, Veje A, Marving J, Hegedüs L. Continuous methimazole therapy and its effect on the cure rate of hyperthyroidism using radioactive iodine: an evaluation by a randomized trial. J Clin Endocrinol Metab 2006;91:2946-51.
- Walter MA, Christ-Crain M, Schindler C, Müller-Brand J, Müller B. Outcome of radioiodine therapy without, on or 3 days off carbimazole: a prospective interventional three-group comparison. Eur J Null Med Mol Imaging 2006;33:730-7.
- Eschmann SM, Thelen MH, Dittmann H, Bares R. Influence of short-term interruption of antithyroid drugs on the outcome of radioiodine therapy of Graves' disease: results of a prospective study. Exp Clin Endocrinol Diabetes 2006;114:222-6.

- Sabri O, Zimny M, Schreckenberger M, Reinartz P, Ostwald E, Buell U. Radioiodine therapy in Graves' disease patients with large diffuse goiters treated with or without carbimazole at the time of radioiodine therapy. Thyroid 1999;9:1181-8.
- Andrade VA, Gross JL, Maia AL. The effect of methimazole pretreatment on the efficacy of radioactive iodine therapy in Graves' hyperthyroidism: one-year follow-up of a prospective randomized study. J Clin Endocrinol Metab 2001;3488-93.
- Braga M, Walpert N, Burch HB, Solomon BL, Cooper DS. The effect of methimazole on cure rates after radioiodine treatment for Graves' hyperthyroidism: a randomized clinical trial. Thyroid 2002;12:135-9.
- Razvi S, Basu A, McIntyre EA, et al. Low failure rate of fixed administered activity of 400 MBq ¹³¹ with pre-treatment with carbimazole for thyrotoxicosis: the Gateshead protocol. Nucl Med Commun 2004;25:675-82.
- Walter MA, Christ-Crain M, Müller B, Müller-Brand J. Radioiodine uptake and thyroid hormone levels on or off simultaneous carbimazole medication: a prospective paired comparison. Nuklearmedizin 2005;44:33-6.
- 9. Walter MA, Briel M, Christ-Crain M, et al. Effects of antithyroid drugs on radioiodine treatment : systematic review and meta-analysis of randomised controlled trials. BMJ 2007;334:514.
- Tuttle RM, Patience T, Budd S. Treatment with propylthiouracil before radioactive iodine therapy is associated with a higher treatment failure rate than therapy with radioactive iodine alone in Graves' disease. Thyroid 1995;5:243-7.
- Hancock LD, Tuttle RM, LeMar H, Bauman J, Patience T. The effect of propylthiouracil on subsequent radioactive iodine therapy in Graves' disease. Clin Endocrinol 1997;47:425-30.
- Imseis RE, Vanmiddlesworth L, Massie JD, Bush AJ, Vanmiddlesworth NR. Pretreatment with propylthiouracil but not methimazole reduces the therapeutic efficacy of iodine-131 in hyperthyroidism. J Clin Endocrinol Metab 1998;83:685-7.
- Santos RB, Romaldini JH, Ward LS. Propylthiouracil reduces the effectiveness of radioiodine treatment in hyperthyroid patients with Graves' disease. Thyroid 2004;14:525-30.
- Bonnema SJ, Bennedbaek FN, Veje A, Marving J, Hegedüs L. Propylthiouracil before ¹³I therapy of hyperthyroid diseases: effect on cure rate evaluated by a randomized clinical trial. J Clin Endocrinol Metab 2004;89:4439-44.
- Burch HB, Solomon BL, Wartofsky L, Durman KD. Discontinuing antithyroid drug therapy before ablation with radioiodine in Graves disease. Ann Int Med 1994;121:553-9.
- Burch HB, Solomon BL, Cooper DS, Ferguson P, Walpert N, Howard R. The effect of antithyroid drug pretreatment on acute changes in thyroid hormone levels after ¹³¹ ablation for Graves' disease. J Clin Endocrinol Metab 2001;86:3016-21.
- Andrade VA, Gross JL, Maia AL. Effect of methimazole pretreatment on serum thyroid hormone levels after radioactive treatment in Graves' hyperthyroidism. J Clin Endocrinol Metab 1999;84:4012-6.
- Koornstra JJ, Kerstens MN, Hoving J, et al. Clinical and biochemical changes following ¹³¹I therapy for hyperthyroidism in patients not pretreated with antithyroid drugs. Neth J Med 1999;55:215-21.
- Nakazato N, Yoshida K, Mori K, et al. Antithyroid drugs inhibit radioiodine-induced increases in thyroid autoantibodies in hyperthyroid Graves' patients. Thyroid 1999;9:775-9.
- Bonnema SJ, Bennedbaek FN, Gram J, Veje A, Marving J, Hegedüs L. Resumption of methimazole after ³³I therapy of hyperthyroid diseases: effect on thyroid function and volume evaluated by a randomized clinical trial. Eur J Endocrinol 2003;149:485-92.
- Imamura M, Aoki N, Saito T, et al. Inhibitory effects of antithyroid drugs on oxygen radical formation in human neutrophils. Acta Endocrinologica 1986;112:210-6.
- 22. Muller AF, Berghout A, Wiersinga WM, Kooy A, Smits JW, Hermus AR; working group Thyroid Function Disorders of the Netherlands Association of Internal Medicine. Thyroid function disorders - Guidelines of the Netherlands Association of Internal Medicine. Neth J Med 2008;66:134-42.
- Bazzi MN, Bagchi N. Adjunctive treatment with propylthiouracil or iodine following radioactive therapy for Graves' disease. Thyroid 1993;3:269-72.

Mijnhout, et al. Antithyroid drug use around ¹³¹I: evidence based?

Clinical course and prognostic factors of clinically early IgA nephropathy

P. Shen, L. He^{*}, D. Huang

Department of Nephrology, ShuGuang Hospital, Shanghai University of Traditional Chinese Medicine, 528 ZhangHeng Road, Shanghai 201203, China, ^{*}corresponding author: e-mail: spc720216@yahoo.com.cn

ABSTRACT

Background: Immunoglobulin A nephropathy (IgAN) is prevalent in many countries including China. At the time of diagnosis many IgAN patients present with normal renal function, proteinuria of 0.4 g/d or less, and normal blood pressure and they are classified as clinically early IgAN patients. However, the natural history of clinically early IgAN and prognostic factors has not yet been clarified.

Methods: We investigated 177 early IgAN patients (108 males and 69 females) followed up for a mean period of 111 ± 43 months.

Results: During the follow-up period among 177 clinically early IgAN patients, urinary abnormalities disappeared in 9% of the patients; increased proteinuria was present in 79 patients (46%). The prevalence of hypertension was 38% (68 patients), and 24% (43 patients) developed renal insufficiency. Poor renal outcome was associated with haematuria, urinary protein excretion index (UPEI, the product of urinary protein excretion at the time of renal biopsy and prebiopsy duration), and tubulointerstitial lesions.

Conclusion: Renal outcome is dismal in patients with clinically early IgAN. Haematuria, UPEI, and tubulointerstitial lesions could be useful markers of a progressive course.

K E Y W O R D S

IgA nephropathy, histological lesion, proteinuria, renal progression

BACKGROUND

Primary immunoglobulin A nephropathy (IgAN) is the most prevalent glomerular disease throughout the world. At the time of diagnosis many patients with IgAN present with normal renal function, a proteinuria of 0.4 g/d or less, and normal blood pressure, and these patients are classified as clinically early IgAN patients.¹⁻⁴ In the absence of progressive factors such as renal insufficiency, heavy proteinuria, and hypertension, patients with clinically early IgAN may be expected to have a benign and nonprogressive course, and may therefore not receive the attention they need. However, even IgAN patients with a seemingly benign presentation may show a slowly progressive course, develop renal failure and eventually progress to end-stage renal disease (ESRD) after long-term follow-up.⁵⁻⁸ It would be important to identify these patients at an early stage to allow early treatment directed at slowing or halting progression.

We studied 177 patients with clinically early IgAN, defined by the above criteria. This study was aimed at finding useful markers that allow discrimination between patients with a progressive νs a nonprogressive course.

PATIENTS AND METHODS

Patients

In the present study, the patients were selected on the basis of findings from dipstick urinalysis at the periodical physical check-up during a period of ten years from January 1987 to May 1996. In our area, the majority of employees aged 18 to 65 years participate in periodical physical check-ups (usually twice a year). For evaluation of microscopic haematuria and/or proteinuria found by routine examination, patients are referred to the Department of Nephrology at our hospital. Next, patients are screened to rule out known causes of haematuria and/or proteinuria other than glomerular disease, such as urolithiasis and tumours as well as lesions from the lower urinary tract by performing urological investigations.

If the urinary abnormalities persist for more than three months, the patients are advised to undergo a renal biopsy. None of the patients underwent biopsies during bouts of macroscopic haematuria: at least six weeks passed between the last bout of macroscopic haematuria and the renal biopsy. For this study, the patients had to meet the following criteria: 1) the diagnosis of IgAN was established by the presence of immunohistochemical IgA deposition and electron-dense deposits predominantly in the glomerular mesangium. The amount of tissue collected for light microscopy was sufficient for diagnosis in all cases, samples with <10 glomeruli were excluded. Secondary glomerular diseases (systemic lupus erythematosus, diabetes mellitus, Schönlein-Henoch purpura, liver cirrhosis, renal allograft etc.) were excluded; 2) clinical criteria included normal renal function (defined as a glomerular filtration rate \geq 90 ml/min/1.73m², estimated using the modification of diet in renal disease (MDRD) formula), proteinuria of 0.4 g/d or less, and absence of hypertension; 3) participation in healthcare tests including dipstick urine tests at least twice a year, which could help us to estimate the onset of chronic kidney disease with an error of less than six months. Controls were formed by: 1) subjects with no dipstick abnormalities (normal dipstick group) matched for age and sex; 2) subjects with dipstick abnormalities derived from the same 2023 patients and who had biopsies for the same indication as the IgAN patients, but without abnormalities in their biopsies (normal biopsy group), again matched for age and sex.

Clinical definitions

Prebiopsy duration was defined as the time from the first abnormal urinary finding to renal biopsy. The definition of haematuria was >3 red blood cells per high-power field in the urinary sediment. Proteinuria was defined as total urinary protein excretion >0.15 g/d, using 20% sulphosalicyclic acid. Microalbuminuria was defined as the ratio of urinary albumin concentration to urinary creatinine with levels between 30 to 299 mg/mmol creatinine. We defined the product of urinary protein excretion (g/d) at the time of renal biopsy and prebiopsy duration (months) as UPEI. A patient was regarded as hypertensive if resting systolic blood pressure was >140 mmHg and/or diastolic blood pressure was >90 mmHg. Normal renal function was defined as a GFR \geq 90 ml/ min/1.73 m², estimated using the MDRD formula.

Renal biopsy evaluation

Renal biopsy specimens were divided into three parts for light microscopy, indirect immunofluorescence, and electric microscopy, respectively. To consider the association of IgAN with thin basement membrane nephropathy, the thickness of glomerular basement membrane (GBM) was measured by the orthogonal intercept method.⁹ Glomerular lesions included mesangial proliferation, mesangial matrix widening, and glomerular sclerosis. Tubulointerstitial lesions included interstitial cell infiltration, tubular atrophy, and interstitial fibrosis. Besides, pathological evaluation also included hyaline arteriolosclerosis. All lesions were divided into normal, mild, moderate or marked (graded semiquantitatively from o to 3, respectively).^{7,10,11}

Follow-up assessment

During the follow-up period, the patients visited the clinic every two months. Clinical parameters taken into consideration for each patient were as follows: haematuria, proteinuria, serum creatinine level, and arterial pressure. All parameters were recorded at each clinic visit. The outcome of haematuria was divided into three categories: 1) disappearance; 2) persistent; 3) persistent with development of proteinuria. The outcome of proteinuria was divided into three groups: 1) increased, persistently more than I g/d; 2) remission, urinary protein excretion rate decreased to <0.15 g/d; 3) stable. Patients were classified as progressive by the development of renal insufficiency (GFR <60 ml/min/1.73 m² in the absence of therapy that reduces GFR). Patients with an urine protein >0.15 g/d and/or hypertension were treated with angiotensin-converting enzyme inhibitors (ACEI) and/ or angiotensin receptor blockers (ARB). The indication for prednisone therapy was proteinuria >1 g/d during the follow-up period. The initial dose of oral prednisone was 40 mg/day and reduced to 20 mg/day at the end of the second month, and then slowly tapered over a two-month period. Response to prednisone treatment was defined as follows: 1) responsive: complete remission of urinary abnormalities persisting for at least two months after termination of therapy; 2) dependent: complete remission during prednisone therapy, but recurrence when the dosage was reduced under a critical level or within two months after discontinuing the treatment; and 3) resistant: no remission during ten consecutive weeks of treatment. Remission is defined as a reduction in urine protein <0.15 g/d and reduction of erythrocytes to <3 red blood cells per high-power field.

Statistical analysis

The statistical analysis was run on SPSS 10.0 software for windows. All results are expressed as mean \pm SD. Student t-test or the χ^2 test was used in comparisons between individual groups. Logistic regression analysis was used to determine the risk factors of renal progression. Variables included were gender, age, haematuria, proteinuria at biopsy, UPEI, and pathological lesions. A p<0.05 was considered to be statistically significant.

RESULTS

Clinical and histological findings at biopsy

In the study period, 2698 patients were referred to the Department of Nephrology for evaluation of urinary abnormalities. Of these, 2602 were screened to rule out urological causes. In 280 patients the urinary abnormalities disappeared. Eventually, 2023 patients underwent a renal biopsy. *Table 1* provides an overview of the renal biopsy diagnosis in relation to the urine abnormalities.

Overall 177 patients with IgAN fulfilled the clinical criteria, and were classified as clinically early IgAN. Clinical characteristics of the patients and the controls are listed in *table 2*. There were no statistical differences. Per definition no patients had hypertension or renal insufficiency. In the early IgAN group, 50 patients (28%) presented with pure haematuria, 28 patients (16%) with isolated proteinuria,

whereas concomitant haematuria and proteinuria was the most common manifestation, in 99 patients (56%). Microalbuminuria was more common in IgAN patients.

For the early IgAN group and normal biopsy group, the interval between the first detection of a urinary abnormality and the biopsy was 28 ± 14 (4 to 58) months. In the IgAN patients the thickness of GBM was 359 ± 44 nm for males and 332 ± 39 nm for females. There were no differences in GFR between patients with and without tubular atrophy, and none of the patients had hyaline arteriolosclerosis.

Postbiopsy course

The clinical course during postbiopsy follow-up is listed in *table 3*. The mean follow-up duration from renal biopsy to the last outpatient check-up was 111 ± 43 (109 to 205) months. Out of 149 IgAN patients with haematuria

	PH (n)	IP (n)	CHU (n)	Proteinuria (g/d)	Hypertension (n)	GFR (ml/min/1.73 m²)
Immunoglobulin A nephropathy	255	176	318	1.3 ± 0.4	165	87 ± 39
Thin basement membrane nephropathy	218	0	4	0.1 ± 0.06	49	99 ± 41
Membranous nephropathy	3	142	43	1.6 ± 0.5	98	80 ± 37
Non-IgA mesangioproliferative glomerulonephritis	109	19	45	0.8 ± 0.4	36	95 ± 36
Focal segmental glomerular sclerosis	10	53	68	1.9 ± 0.7	77	74 ± 35
Systemic lupus erythematosus	5	22	70	1.2 ± 0.4	18	86 ± 36
Diabetic nephropathy	0	74	5	1.7 ± 0.8	72	79 ± 37
Hypertensive nephropathy	I	51	3	0.9 ± 0.4	65	82 ± 38
Schönlein-Henoch purpura	13	9	33	1.0 ± 0.5	16	90 ± 38
Focal segmental proliferative glomerulonephritis	8	13	15	0.7 ± 0.3	6	89 ± 40
Minimal change disease	0	30	4	1.2 ± 0.6	I	93 ± 37
Sclerosing glomerulonephritis	0	12	8	2.5 ± 0.9	18	42 ± 20
Membranoproliferative glomerulonephritis	0	7	II	2.1 ± 0.8	15	64 ± 31
Normal biopsy	88	25	30	0.I ± 0.05	2	98 ± 39

PH = pure haematuria; IP = isolated proteinuria; CHU = concomitant haematuria and proteinuria; GFR = glomerular filtration rate; \pm values = \pm SD.

	Early IgAN	Normal biopsy	Normal dipstick
Patients (n)	177	135	120
Female /male (n)	69/108	40/95	37/83
Age (years)	38 ± 16	38 ± 15	37 ± 16
Prebiopsy duration (months)	27 ± 15	28 ± 14	
Presentation:Pure haematuriaIsolated proteinuriaCombined haematuria and proteinuria	50 28 99	35 23 77	- - -
Systolic blood pressure (mmHg)	$I24 \pm II$	123 ± 10	127 ± 12
Diastolic blood pressure (mmHg)	73 ± 10	74 ± 11	72 ± 10
Urinary protein excretion (g/d)	0.24 ± 0.11	0.23 ± 0.09	0.08 ± 0.05
Microalbuminuria (n)	133	76	46
Normoalbuminuria (n)	44	59	74
Glomerular filtration rate (ml/min/1.73 m²)	100 ± 23	$IO2 \pm 22$	$IO2 \pm 2I$

Table 3. Clinical data	at the end of	follow-up	
	Early IgAN	Normal biopsy	Normal dipstick
Patients (n)	177	135	120
Haematuria: • Disappearance • Persistent	18 (10%) 135 (76%)	67 (50%) 41 (38%)	0 (0%) 5 (4%)
Proteinuria: • Remission • Stable • Increased	10 (6%) 50 (28%) 79 (46%)	90 (67%) 14 (10%) 3 (3%)	0 (0%) 0 (0%) 2 (2%)
Hypertension	68 (38%)	11 (8%)	8 (7%)
Renal insufficiency	43 (24%)	0 (0%)	0 (0%)

at presentation, the haematuria disappeared in 18 and persisted in 131 patients. In addition, four patients with isolated proteinuria developed haematuria. Twelve patients with IgAN and isolated haematuria developed proteinuria, and proteinuria increased to values >1 g/d in 14 out of 28 patients with isolated proteinuria and in 53 of 99 patients with combined haematuria and proteinuria. Proteinuria disappeared in only two out of 28 and eight out of 99 patients respectively. From *table 3* it is evident that urine abnormalities disappeared in more than half of the patients with a normal biopsy.

Patients with IgAN developed hypertension more frequently. Renal insufficiency was only observed in patients with IgAN and developed in 43 (24%) of the patients. No patient thus far has reached ESRD. The initial presentation of patients with renal insufficiency was pure haematuria in eight, concomitant haematuria and proteinuria in 27, and isolated proteinuria in eight patients. All patients with renal insufficiency had proteinuria; in 39 the urine protein was >I g/d.

During the follow-up period, 138 patients with urine protein >0.15 g/d and/or hypertension were treated with ACEI and/or ARB. Of the 138 patients, 130 patients were in the early IgAN group, five patients were in the normal biopsy group, and three patients were in the normal dipstick group.

During the course of the follow-up, 79 early IgAN patients with increasing proteinuria (proteinuria increased to more than I g/d) were advised to start treatment with prednisone, and 52 of the 79 patients agreed to receive immunosuppressive therapy. Of the 52 patients, four complained of some unbearable side effects of the medication such as gastric discomfort, two patients had severe complications such as serious infections. Finally, seven patients were forced to abandon immunosuppressive therapy, and the 45 patients left were completely followed up. Regarding the response to prednisone therapy, 30 patients responded, nine patients were prednisone-dependent, and six patients were resistant.

Risk factors for renal progression

As indicated, 43 patients with early IgAN developed renal insufficiency and were considered progressive. Regression analysis was performed to establish useful prognostic indicators for clinically early IgAN patients. All variables including gender, age, haematuria, proteinuria at biopsy, UPEI, and pathological lesions were analysed separately. The renal outcome was not correlated with gender, age, proteinuria at biopsy, and glomerular lesions; whereas poor outcome was correlated with haematuria, UPEI, and tubulointerstitial lesions (*table 3*). The UPEI in the progressive group was significantly higher than that in the nonprogressive group ($25 \pm 14 \nu s 13 \pm 10 \text{ g/d} \cdot \text{m}$, p<0.01).

DISCUSSION

In mass screening of healthy adults, the positive rate of urinary abnormalities is extremely high. For haematuria, 1.2 to 21.1% of the subjects were positive, and 0.4 to 4.9% of the subjects were positive for proteinuria using dipstick analysis of urine.12-14 In our area, 8.5% of the subjects were positive for haematuria and 3.1% were positive for proteinuria. Our policy has been to perform a renal biopsy in a patient with persistent urinary abnormalities for more than three months after exclusion of nonglomerular diseases. Most of these patients in our cohort would not have undergone renal biopsy in many parts of the world. However, our patients fulfil the definition of chronic kidney disease (CKD) stage I, since the duration of urinary abnormalities was more than three months. Primary chronic glomerulonephritis is the most common cause of primary renal disease worldwide. Ultimately up to 40% of patients may progress to chronic renal failure, and spontaneous remission is distinctly uncommon.14 The clinical onset of primary chronic glomerulonephritis can be silent, and is often manifested by asymptomatic urinary abnormalities. However, even patients with

Table 4. Risk factors for res	nal progression	
Variables	Odds ratio	P value
Gender	0.616	0.897
Age	1.387	0.742
Haematuria	2.734	0.041
Proteinuria at biopsy	2.035	0.356
Urinary protein excretion index	3.127	0.038
Mesangial proliferation	1.495	0.656
Mesangial matrix widening	0.839	0.762
Glomerular sclerosis	1.996	0.352
Interstitial cell infiltration	5.317	0.014
Tubular atrophy	4.235	0.028
Interstitial fibrosis	2.096	0.091

mild renal symptoms at the onset may carry a risk for severe long-term complications.^{7,15} Also, there are often discrepancies between the clinical symptoms and the severity of histological lesions.^{4,16} Performing a renal biopsy until more overt signs of progressive nephropathy occur may cause inappropriate delay of management.

The natural history of patients with IgAN is not completely understood, although it is useful to establish a profile of clinicopathological features in order to determine whether a patient is at high risk for renal insufficiency. In the present study, the patients periodically had a urinary examination which enabled investigation of the natural history with an error of less than six months. So, we had a good chance to observe the natural history of the patients with clinically early IgAN. In our study the interval between the detection of urine abnormalities and renal biopsy was 28 ± 14 months. The reason is that either these patients did not seek medical attention in time or they hesitated to undergo renal biopsy. On the other hand, we wanted to follow up the urinary abnormalities for some time to evaluate if the urinary abnormalities were transient or chronic.

Spontaneous remission and permanent disappearance of all abnormal urinary findings are distinctly uncommon in IgAN patients. Patients with seemingly benign presentation can become azotaemic or even develop end-stage renal insufficiency after long-term follow-up.3,17 None of our patients had poor prognostic factors such as heavy proteinuria, hypertension, and renal insufficiency at presentation due to the inclusion criteria of this study. However, during the follow-up period, we did find that proteinuria increased and hypertension developed in 46 and 38% of the patients, and 24% of the patients suffered from a certain degree of renal function deterioration, as observed in several previous studies.7,18 Proteinuria and hypertension are considered to be two of the most important factors responsible for accelerating the progression of renal lesions.¹⁹ Thus, life-long follow-up with regular monitoring of blood pressure, proteinuria and renal function is recommended for the patients with clinically early IgAN.

With respect to the association between the number of urinary erythrocytes and renal outcome, there is no firm conclusion. Our results suggested that haematuria played an unfavourable role in the course of IgAN. The rising level of urinary erythrocytes might indicate a high degree of glomerular inflammation in the early course of renal disease. Association of haematuria with renal function progression was only observed in patients with initially normal renal function.¹⁶ It seems that the prognostic value of haematuria is greater in the early stage of IgAN. Of note, we observed that four patients with initially an isolated proteinuria developed haematuria, and finally three of them were classified into the progressive group.

It has been well documented that high-grade proteinuria is a risk factor for poor outcomes.^{20,21} However, in the present study, the level of proteinuria at the time of renal biopsy was no more than 0.4 g/d, so it had limited value in predicting probability of developing renal progression. On the other hand, we found that UPEI (defined as the product of urinary protein excretion at the time of renal biopsy and prebiopsy duration) may be a valuable marker for predicting renal progression. Considering that proteinuria contributes to renal damage, we speculated that this result might depend on the amount of proteinuria from the onset of the disease to the time of renal biopsy. Moreover, it has been reported that patients with progressive proteinuria during the course were more liable to have renal function deterioration than those with proteinuria at the beginning.14,22,23 As mentioned above, in our research, we could identify the time of onset of IgAN with an error of less than six months. Hence, the accumulation of proteinuria could be an important prognostic factor for renal progression in IgAN, and we are able to approximately estimate it by UPEI.

In the present study, the interstitial lesions, mainly interstitial cell infiltration and tubular atrophy, were better prognostic indicators for renal outcome as compared with the glomerular lesions. Our data are in agreement with those of other authors.^{7,19,24,25} They advocate tubulointerstitial changes as the most reliable predictor of chronic and irreversible renal damage in chronic glomerular diseases, as were some other parameters such as proteinuria. In this regard, it has been well documented that tubular lesions reflect the ability of interstitial processes to damage normal glomeruli and to contribute to a greater nephron loss.²⁶

The prevalence of IgAN differs greatly between geographic locations, being 29.2% of the biopsied population in Asia, 12% in Australia, 10.7% in Europe and 5% in North America, so IgAN is more prevalent in Asian countries including China. Moreover, unlike in developed countries, primary chronic glomerulonephritis other than hypertensive nephropathy and diabetic nephropathy is the leading cause of ESRD in developing countries. Therefore, it is uncertain how applicable the results in Chinese subjects are for people from other regions in the world.

CONCLUSION

Our observations suggest that renal progression may occur in a considerable number of patients with clinically early IgAN. We further highlight that haematuria, UPEI or tubulointerstitial lesions might be useful markers to identify high-risk patients with renal progression. It may add extra information to identify people at a high risk for developing renal insufficiency, who may benefit from preventive strategies, early therapy and closer follow-up.

ΝΟΤΕ

The article was supported by Shanghai Leading Academic Discipline Project (project number: Y0302).

REFERENCES

- Li LS, Liu ZH. Epidemiologic data of renal diseases from a single unit in China: analysis based on 13,519 renal biopsies. Kidney Int 2004;66:920-3.
- Nozawa R, Suzuki J, Takahashi A, et al. Clinicopathological features and the prognosis of IgA nephropathy in Japanese children on long-term observation. Clin Nephrol 2005;64:171-9.
- Lai FM, Szeto CC, Choi PC, et al. Characterization of early IgA nephropathy. Am J Kidney Dis 2000;36:703-8.
- Nieuwhof C, Kruytzer M, Frederiks P, van Breda Vriesman PJ. Chronicity index and mesangial IgG deposition are risk factors for hypertension and renal failure in early IgA nephropathy. Am J Kidney Dis 1998;31:962-70.
- Usui J, Yamagata K, Kai H, et al. Heterogeneity of prognosis in adult IgA nephropathy, especially with mild proteinuria or mild histological features. Intern Med 2001;40:697-702.
- Tomson C, Porter T. Asymptomatic microscopic or dipstick haematuria in adults: which investigations for which patients? A review of the evidence. BJU Int 2002;90:185-98.s.
- Shu KH, Ho WL, Lu YS, Cheng CH, Wu MJ, Lian JD. Long-term outcome of adult patients with minimal urinary abnormalities and normal renal function. Clin Nephrol 1999;52:5-9.
- 8. Donadio JV, Grande JP. IgA nephropathy. N Engl J Med 2002;347:738-48.
- Fioretto P, Steffes MW, Mauer M. Glomerular structure in non-proteinuric IDDM patients with various levels of albuminuria. Diabetes 1994;43:1358-64.
- D'Amico G. Natural history of idiopathic IgA nephropathy: Role of clinical and histologic prognostic factors. Am J Kidney Dis 2000;36:227-37.
- Sezto C, Lai F, To K, et al. The natural history of immunoglobulin: A nephropathy among patients with hematuria and minimal proteinuria. Am J Med 2001;110:434-7.

- Simon P, Ramee MP, Autuly V, Laruelle E, Charasse C, Cam G. Epidemiology of primary glomerular diseases in a French region: variations according to period and age. Kidney Int 1994;46:1192-8.
- 13. House A, Cattran C. Evaluation of asymptomatic hematuria and proteinuria in adult primary care. CMAJ 2002;166:348-59.
- Yamagata K, Takahashi H, Tomida C, Yamagata Y, Koyama A. Prognosis of asymptomatic hematuria and/or proteinuria in men. Nephron 2002;91:34-42.
- Shen P, Ding X, Ten J, Ji J, Zou J, Fang Y. Clinicopathological characteristics and outcome of adult patients with hematuria and/or proteinuria found during routine examination. Nephron Clin Pract 2006;103:c149-56.
- Rauta V, Finne P, Fagerudd J, Rosenlof K, Tornroth T, Riska C. Factors associated with progression of IgA nephropathy are related to renal function – a model for estimating risk progression in mild disease. Clin Nephrol 2002;58:85-94.
- 17. 17.Ibels LS, Gyory AZ. IgA nephropathy: analysis of the natural history, important factors in the progression of renal disease, and a review of the literature. Medicine 1994;73:79-102.
- Yamagata K, Yamagata Y, Kobayashi M, Koyama A. A long-term follow-up study of asymptomatic hematuria and/or proteinuria in adults. Clin Nephrol 1996;45:281-8.
- 19. Fofi C, Pecci G, Galliani M, et al. IgA nephropathy: multivariate statistical analysis aimed at predicting outcome. J Nephrol 2001;14:280-5.
- 20. Hunley TE, Kon V. IgA nephropathy. Curr Opin Pediatr 1999;11:152-7.
- 21. Mera J, Uchida S, Nagase M. Clinicopathologic study on prognostic markers in IgA nephropathy. Nephron 2000; 84:148-57.
- Hall CL, Bradley R, Kerr A. Clinical value of renal biopsy in patients with asymptomatic microscopic hematuria with and without low-grade proteinuria. Clin Nephrol 2004;62:267-72.
- 23. Chow KM, Kwan BC, Li PK. Asymptomatic isolated microscopic haematuria: long-term follow-up. QJM 2004;97:739-45.
- 24. Remuzzi G, Bertani T. Pathophysiology of progressive nephropathies. N Engl J Med 1998;339:1448-56.
- D'Amico G. Tubulointerstitium as predictor of progression of glomerular diseases. Nephron 1999;83:289-95.
- Daniel L, Saingra Y, Giorgi R, Bouvier C, Pellissier J, Berland Y. Tubular lesions determine prognosis of IgA nephropathy. Am J Kidney Dis 2002;35:13-20.

Papillary carcinoma in struma ovarii: an unusual presentation

J.F.C. Tomee¹, P.F.M. van der Heijden², J.H.W. van den Hout³, M. Brinkhuis⁴, Th.F. Veneman^{1*}

Departments of ¹Internal Medicine, ²Gynaecology, ³Radiology and ⁴Pathology, Twenteborg Hospital, Almelo, the Netherlands, ^{*}corresponding author: tel.: +31 (0)546-69 34 46, fax: +31 (0)546-69 34 18, e-mail: t.veneman@zgt.nl

ABSTRACT

Struma ovarii is the presence of thyroid tissue as the major cellular component in an ovarian tumour. Papillary carcinoma in struma ovarii is exceptionally rare. We report a case of papillary carcinoma in struma ovarii in a postmenopausal 51-year-old female who initially presented clinically with hyperthyroidism. Serology, however, did not confirm hyperthyroidism. During a re-admission to our hospital later that year she appeared to have had periods of postmenopausal vaginal haemorrhage. An abdominal mass was located by radiography and pathological investigation revealed a papillary carcinoma in struma ovarii. Some striking features of this unusual presentation of importance to the internal medicine physician are discussed.

KEYWORDS

Papillary carcinoma, review, struma ovarii

INTRODUCTION

Struma ovarii is defined as a teratoma of the ovary, totally or predominantly composed of thyroid tissue.¹ Approximately 2.5% of cystic teratomas are struma ovarii.¹ Teratomas, by definition, may contain endodermal and mesodermal tissue, which can also involve endocrine tissue. Generally this endocrine tissue does not secrete significant amounts of thyroxine. However, in 5 to 10% of cases patients may present with manifest hyperthyroidism due to a thyroid adenoma in the struma.² Functional struma ovarii should be considered as a possible cause of thyrotoxicosis in a woman with hyperthyroidism who has no goitre.³ As with cervical thyroid tissue, ectopic thyroid tissue can undergo carcinomatous changes. Thyroid

carcinoma in struma ovarii is extremely rare.⁴ The patient we report here presents with rare complications of struma ovarii. In addition, the atypical presentation misled us when making our diagnosis.

CASE REPORT

A 51-year-old female first came to our attention with the clinical suspicion of hyperthyroidism, diabetes mellitus type 2 *de novo* and postmenopausal vaginal haemorrhage. At that time she was admitted to our hospital because of respiratory failure following pneumococcal pneumonia. Her medical history revealed chronic obstructive pulmonary disease (COPD) and premature menopause at 38 years of age. Four years later she had undergone curettage because of postmenopausal vaginal haemorrhage.

There was suspicion of hyperthyroidism since she had unwillingly lost over 10 kg in a three-month period, suffering from fatigue, generalised anxiety and depression. Clinical examination of the thyroid showed no abnormalities. Laboratory findings showed normal haematology, liver and kidney function testing. Biochemically there was no evidence of hyperthyroidism with free thyroxine (fT₄) 11 pmol/l (normal 10 to 25 pmol/l); triiodothyronine (T3) 1.3 nmol/l (normal 1.3 to 3.0 nmol/l) and antithyroid peroxidase antibody (anti-TPO) <10 U/ml (normal o to 35 U/ml). The thyroid-stimulating hormone (TSH), however, was surprisingly low at 0.01 mU/l (normal 0.2 to 4.2 mU/l). The hyperglycaemia proved to be steroid related and was treated with glimepiride 2 mg once daily. The postmenopausal vaginal haemorrhage was regarded secondary to discontinuing tibolone, which she had been using for several years since the menopause. Digital pelvic

examination, speculum examination and transvaginal ultrasound were unremarkable. CA-125 was 15.7 kU/l (normal <20 kU/l) and the carcinoembryonic antigen was 3.3 μ g/l (normal <5 μ g/l). Tibolone was restarted.

One year later she was readmitted to our hospital suffering from an exacerbation of chronic obstructive pulmonary disease. A short episode of postmenopausal vaginal haemorrhage reoccurred during her admission. Transvaginal ultrasound revealed a large mass in the left lower posterior abdomen originating from the left adnexum. Some ascites was detected. A computed tomography (CT) scan of the abdomen showed a large, lobed, multicystic, nodular pelvic mass with contrast enhancement in the small pelvis, associated with either the left or the right adnexum, or both. The tumour may have been connected to the sigmoid colon. Locally as well as para-aortally small nonpathological lymph nodes were seen (figure 1). No other abnormalities were found. Ultrasound of the thyroid showed normal thyroid dimensions and an irregular aspect of the left thyroid lobe. Scintigraphy revealed some 'cold' areas in the right and left lobe.

Figure 1. CT scan of the abdomen showing a large multilobed mass with contrast enhancement in the small pelvis, associated with either the left or the right adnexum, or both, with diffuse lymphadenopathy locally and para-aortally

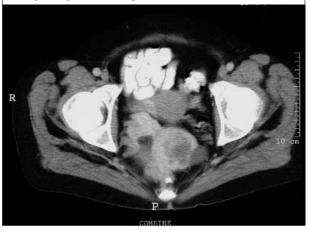

During laparotomy exploration of the uterus and left adnexum showed no abnormalities. The right adnexum was enlarged at 10 x 8 x 6 cm and right adnexal torsion was found. Curettage of the uterus showed no abnormalities but the vagina canal was atrophic and bleed easily. Frozen section analysis of the right adnexum was performed. On pathological macroscopic examination the right ovary appeared to be enlarged (diameter 10 cm) with a nodular surface. On the cut surface it had a brown-red spongy, partly cystic appearance. Frozen section analysis showed struma ovarii. There was no indication of malignancy at that time. Further analysis (postoperatively), however, showed struma ovarii with a focus of papillary carcinoma (*figure 2*). Furthermore, a benign Brenner tumour was found in both adnexa. The partially resected omentum showed no evidence for malignancy.

Figure 2. Low power photomicrograph demonstrates the papillary character of the carcinoma with normal colloid follicles in the right upper corner; $H \ll 5 \propto (A)$ and high power photomicrograph shows nuclear overlapping, the typical groundglass appearance of the nuclei, nuclear grooves and pseudoinclusions; $H \ll E \neq 0 \propto (B)$

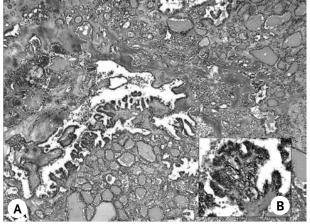

When the final diagnosis was reached the patient was informed about the diagnosis of malignant struma ovarii, the necessary re-staging procedure, and the prognosis of her disease. Taking her clinical condition with low pulmonary reserve into account and in accordance with the patient's wishes no further surgical intervention or chemotherapy was performed.

In the follow-up period she did not have any vaginal haemorrhage or signs of hyperthyroidism. Levels of TSH, T3 and T4 normalised swiftly (*table 1*). Four years later she died of respiratory failure due to severe chronic obstructive pulmonary disease and persistent smoking. High-resolution CT scanning of the lungs and repeated X-rays of the thorax in the past four years had still not shown evidence of malignancy.

DISCUSSION

This case showed an unusual presentation of malignant struma ovarii with postmenopausal haemorrhage. To our knowledge this has only been described once before.⁴

Although there was some suspicion clinically for hyperthyroidism at an earlier stage this could not be confirmed by biochemical testing. At first presentation subnormal plasma TSH levels were repetitively measured.

Tomee, et al. Unusual presentation of papillary carcinoma in struma ovarii.

							Ovariectomy	
Date	29-07-99	29-12-99	04-02-00	10-02-00	25-02-00	29-01-02	28-01-03	10-02-04
T SH	0.03	0.04	0.01	0.33 (TRH test)	0.01	0.44	1.63	0.97
fT4	19	14	II		-	20	-	13
Т3	-	-	1.3		-	-	-	-
Signs and symptoms	Weight loss, depression, anxiety							

A thyroid-releasing hormone (TRH) test appeared to be normal. This may have indicated ectopic thyroglobulin production which could not be detected in our immunoassay. Therefore T₃ and fT₄ might have appeared to be in the normal range. Discordant findings of serum thyroglobulin in patients with papillary thyroid carcinoma have been described before.⁵ After bilateral ovariectomy the TSH, T₃ and fT₄ levels completely normalised (*table 1*).

Retrospectively, our patient had had a previous episode of vaginal haemorrhage five months before. Physical examination as well as transvaginal ultrasound at that time had shown no abnormalities. This suggests that the tumour, which was large at the time of surgery, had progressed rapidly.

Malignant struma ovarii is exceptionally rare. It generally occurs in the fifth decade of life and preferentially affects the left rather than the right ovary for unknown reasons.^{2,6} Recently all reported cases, a total of 39 cases up till 2004, were reviewed.⁶ The average age at presentation was 44. Patients predominately presented with a pelvic mass (45%), abdominal pain (40%), menstrual irregularities (9%) and hyperthyroidism (5%). Papillary carcinoma was the most common (44%) histopathological finding followed by follicular carcinoma (26%). Metastasis was seen in nine cases (23%), recurrence occurred in six cases (15%). The average time to detection of recurrence was four years.⁶

Owing to its rarity, there has been some controversy about the diagnosis and treatment of patients with malignant struma ovarii.^{1,2} The preoperative diagnosis of struma ovarii may be possible through thyroglobulin measurement or scanning in patients affected by hyperthyroidism,⁷ but the majority of patients are diagnosed postoperatively as was the case in our patient. The histological criteria for malignancy include increased cellularity and cellular atypia. Thyroid carcinoma metastasised to the ovary can be confused with true struma ovarii.⁸ Struma ovarii may cause elevated CA-125 and ascites, as was the case in our patient, which is usually nonmalignant.¹

Because of the rarity of such cases and the difficulties related to preoperative diagnosis, the management of malignant struma ovarii has not been clearly defined. Some authors have suggested a management as used for other germ cell tumours.⁹ Others have proposed that malignant struma ovarii should be treated like its thyroid counterpart.¹⁰ For women of childbearing age, conservative management could be warranted, although there are not enough data available.

After completion of childbearing, treatment should consist of total abdominal hysterectomy, bilateral salpingo-oophorectomy and staging in the usual fashion.7 Our patient, however, suffered from severe COPD and was a persistent smoker. In 1999 she was admitted to the intensive care unit and needed mechanical ventilation due to respiratory insufficiency following pneumococcal pneumonia and sepsis. In the following four months she was readmitted to our hospital four times with an exacerbation of COPD and had developed steroid-induced diabetes. When the final diagnosis was reached the patient was informed about the diagnosis of malignant struma ovarii, the necessary re-staging procedure, and the prognosis of her disease. Taking her clinical condition with low pulmonary reserve into account and in accordance with the patient's wishes no further surgical intervention or chemotherapy was performed.

A variety of postoperative treatments can be considered;¹⁷ however, most patients do not undergo adjuvant therapy following initial surgery.¹⁷ Thyroidectomy and ablation with radioiodine (¹³¹I) are necessary for treating advanced disease. Malignant struma ovarii appears to have a good prognosis. The metastatic potential is low.¹⁷

CONCLUSION

Malignant struma ovarii is a medical rarity. This is the second report of a presentation with postmenopausal vaginal haemorrhage. Although no biochemical evidence was found there was clinical suspicion for hyperthyroidism, due to ectopic thyroglobulin production by the struma ovarii. Radiographic follow-up suggests that the tumour had progressed very rapidly, which has not been described before. The postmenopausal vaginal haemorrhage may have been partially due to vaginal atrophy as was observed during surgical exploration. More likely this presentation is caused by tumour progression in the small pelvis without overt uterus pathology.

ACKNOWLEDGEMENT

We thank Dr A.H.L. Mulder, clinical chemist, Twenteborg Hospital Almelo for her contributions.

REFERENCES

- Devaney K, Snyder R, Norris HJ, Tavassoli FA. Proliferative and histologically malignant struma ovarii: a clinicopathologic study of 54 cases. Int J Gynecol Pathol 1993;12:333-43.
- 2. Matsuda K, Maehama T, Kanazawa K. Malignant struma ovarii with thyrotoxicosis. Gynecol Oncol 2001;82:575-7.

- Ross DS. Syndromes of thyrotoxicosis with low radioactive iodine uptake. Endocrinol Metab Clin North Am 1998;27:169-85.
- 4. Griffiths AN, Jain B, Vine SJ. Papillary thyroid carcinoma of struma ovarii. J Obstet Gynaecol 2004;24:92-3.
- Ma C, Kuang A, Xie J, Ma T. Possible explanations for patients with discordant findings of serum thyroglobulin and 1311 whole-body scanning. J Nucl Med 2005;46:1473-80.
- Makani S, Kim W, Gaba AR. Struma Ovarii with a focus of papillary thyroid cancer: a case report and review of the literature. Gynecol Oncol 2004;94:835-9.
- 7. Bolat F, Erkanli S, Kayaselcuk F, Aslan E, Tuncer I. Malignant struma ovarii: a case report. Pathol Res Pract 2005;201:409-12.
- Young RH, Jackson A, Wells M. Ovarian metastasis from thyroid carcinoma 12 years after partial thyroidectomy mimicking struma ovarii: report of a case. Int J Gynecol Pathol 1994;13:181-5.
- Ayhan A, Yanik F, Tuncer R, Tuncer ZS, Ruacan S. Struma ovarii. Int J Gynaecol Obstet 1993;42:143-6.
- Kabukcuoglu F, Baksu A, Yilmaz B, Aktumen A, Evren I. Malignant struma ovarii. Pathol Oncol Res 2002;8:145-7.
- 11. DeSimone CP, Lele SM, Modesitt SC. Malignant struma ovarii: a case report and analysis of cases reported in the literature with focus on survival and I131 therapy. Gynecol Oncol 2003;89:543-8.



Tomee, et al. Unusual presentation of papillary carcinoma in struma ovarii.

Malignant aldosterone-producing adrenal tumour: reoccurrence with glucocorticoid excess without hyperaldosteronism

E.M. Abma¹, P.M. Kluin², R.P.F. Dullaart^{1*}

Departments of ¹Endocrinology and ²Pathology, University Medical Center Hospital Groningen, University of Groningen, Groningen, the Netherlands, ^{*}corresponding author: tel.: +31 (0)50-361 37 31, fax: +31 (0)50-361 93 92, e-mail: r.p.f.dullaart@int.umcg.nl

ABSTRACT

We describe a case of hypokalaemic hypertension due to hyperaldosteronism caused by a unilateral adrenocortical tumour with unfavourable histopathology suggestive of malignancy. After removal, the aldosterone excess disappeared. The patient's clinical course was uneventful, until she presented with extensive metastases of adrenal carcinoma four years later. Biochemical abnormalities were now consistent with glucocorticoid excess without hyperaldosteronism. She died four months later. Although malignant aldosterone-producing adrenal tumours are very rare, the present case underscores that clinicians should be aware that primary hyperaldosteronism can occur in the context of adrenocortical carcinoma.

KEYWORDS

Adrenal carcinoma, aldosterone, hypertension, hypokalaemia

INTRODUCTION

As the criteria for evaluation of hyperaldosteronism are being broadened, aldosterone excess is increasingly diagnosed as the cause of hypertension.¹ Hyperaldosteronism is generally due to an aldosterone-producing adenoma of the adrenal gland (APA) or to bilateral adrenal hyperplasia.¹ Adrenocortical carcinomas are rare with an estimated incidence of only 0.5 to 2 per one million people per year,^{2,3} and the occurrence of hyperaldosteronism due to a malignant adrenal tumour is even less frequent. In a large series of adrenocortical carcinomas, only 2.5% had developed hyperaldosteronism.³ Conversely, it has been estimated that hyperaldosteronism is due to adrenocortical carcinoma in only 1% of patients.¹ When a malignant adrenocortical carcinoma is suspected, surgical removal should be performed as early as possible, and postoperative adjuvant medical therapy may be warranted in case of malignancy.²

We describe a case of hyperaldosteronism due to a unilateral adrenocortical tumour with unfavourable histopathology. The aldosterone excess disappeared postoperatively, but the patient subsequently presented with metastatic adrenocortical carcinoma and biochemical signs of glucocorticoid excess without reoccurrence of hyperaldosteronism. The case presented here underscores that clinicians should be aware that aldosterone-producing adrenal tumours can bear malignant potential.

CASE REPORT

A 52-year-old woman without clinical signs suggestive of Cushing's syndrome was referred for evaluation of hypokalaemic hypertension. Her blood pressure was 190 mmHg systolic and 100 mmHg diastolic. Laboratory investigation showed hypokalaemia (3.0 mmol/l), increased urinary potassium and elevated serum aldosterone (0.80 (normal: <0.60) nmol/l) with suppressed plasma renin activity (0.14 nmol/l/h). Urinary aldosterone-glucuronide excretion after salt loading was increased (51 nmol/24 h; normal <34 nmol/24 h). Morning serum cortisol as well as urinary excretion of cortisol metabolites and metanephrines were not elevated. Magnetic resonance imaging showed a 4 cm inhomogeneous mass of the right adrenal (*figure 1*). APA was suspected.

Netherlands The Journal of Medicine

Figure 1. Appearance of right-sided adrenal tumour on MRI

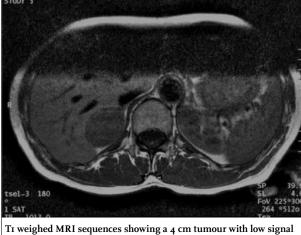

intensity compared with the liver parenchyma surrounding it. On a T2 weighed image the signal intensity increased significantly.

At surgery, an adrenal mass (51 grams) was removed, which was encapsulated and lobulated, with a small margin of normal adrenal tissue. Histopathological examination showed fields of tumour cells, separated by strands of fibrovascular stroma with focal necrosis and calcification. Completely diffuse (40%) areas were present. The tumour infiltrated its capsule and sinusoidal invasion was present. Generally, 13 to 16 mitotic cells/50 high power fields were seen (*figure 2*). The hypokalaemia resolved postoperatively and her blood pressure decreased. The serum aldosterone normalised. One year later, an abdominal ultrasound did not reveal any abnormalities. After two years, the patient appeared healthy and was then referred to her primary physician.

Four years postoperatively, she developed hepatomegaly and her blood pressure had increased. There were no signs of virilisation. Serum potassium, aldosterone (0.2 nmol/l) and plasma renin activity (1.4 nmol/l/h) were normal. Serum cortisol at 8 a.m. was rather high (740 nmol/l), as were serum levels of the cortisol precursor 11-deoxycortisol and testosterone. Plasma ACTH was low. Urinary free cortisol (864 (normal <270) nmol/ 24 h) and androgen metabolite excretion were increased, and abnormal steroid metabolites were present. These findings were consistent with glucocorticoid and androgen excess without hyperaldosteronism. Computer tomography demonstrated a large right-sided adrenal tumour growing into the liver and possibly the right kidney, multiple metastases in the liver and lungs and mediastinal lymphadenopathy. Histopathological investigation showed hepatic metastasis of adrenal carcinoma. Palliative therapy with mitotane was initiated, which was poorly tolerated and not effective. Ascites developed which had to be removed. There were no malignant cells on cytological investigation. The patient died four months later.

DISCUSSION

Consequent to more frequent use of abdominal imaging techniques, adrenocortical tumours, including those bearing malignant potential, are increasingly recognised. Nonetheless, adrenocortical carcinomas are not yet being diagnosed earlier, nor has their survival improved.^{4,5} Adrenal carcinomas producing excess aldosterone are very rare, with only 58 patients being reported.⁶ Adrenocortical carcinomas have a bi-modal age distribution,³ and occur more frequently in women.^{2,3} In a review comprising 6o2 cases of adrenocortical carcinomas, Ng stated that 62% of these tumours are functional.³ Glucocorticoid excess was found most frequently.³ In 114 sporadic adrenal tumours,

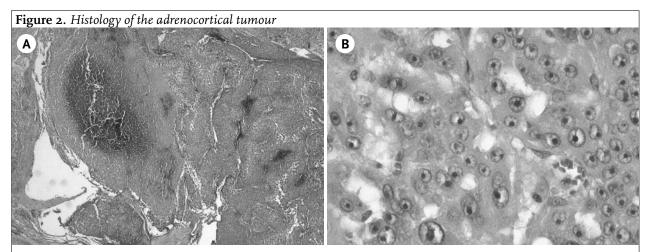

A. Overview with necrosis, sinusoidal invasion and a solid growth pattern (2 x). B. Area with hepatoid appearance. The tumour cells have very large nuclei and nucleoli and abundant somewhat granular eosinophilic cytoplasm. In between the tumour cells many thin walled vessels are present (40 x).

Abma, et al. Malignant aldosterone-producing adrenal tumour.

The Journal of Medicine

mineralocorticoid excess as the only sign of hormonal overproduction was observed in none of 18 malignant tumours.7 In the patient presented here hyperaldosteronism was demonstrated at presentation. There were no clinical signs of Cushing's syndrome initially, and limited laboratory studies did not show glucocorticoid excess. Upon recurrence of the tumour, serum aldosterone was not elevated and plasma renin activity was not suppressed. Urinary excretion of free cortisol and glucocorticoid metabolites were now increased, whereas plasma ACTH was low. Furthermore, high plasma and urinary levels of abnormal glucocorticoid metabolites were demonstrated, as were increased concentrations of androgens and urinary androgen metabolites. These findings are consistent with the possibility that the type of adrenal hormonal overproduction can change during the course of the disease. This phenomenon has only been described a few times before, and could be due to modifications in the expression of specific steroidogenic enzymes during tumour dedifferentiation, together with (relative) blocks of enzymes involved in adrenal hormonogenesis.8-10

Whether an adrenal cortical tumour is malignant can only be ascertained unequivocally in case of metastases. Of the histological classification systems,^{11,12} the (modified) Weiss criteria have been used most widely. Using this classification, three findings were only found in malignant tumours: venous invasion, mitotic rate >5 per 50 HPFs and atypical mitotic figures, two of three criteria being present in the current tumour. The Weiss score was found to be a prognostic factor for disease-free survival, independently of tumour size and functional status. This system has been modified, resulting in a sensitivity of 96% for malignancy.¹² According to these criteria, the present tumour had a very high score (table 1). Tumour size is also helpful to predict malignancy. Adrenal carcinomas are larger,^{11,12} and a cut-off size of 4 to 6 cm has been proposed as criterion for removal in incidentally discovered tumours.13 At presentation, mean size of adrenocortical carcinoma has been reported to be 11.8 to 14 cm, $^{\!\!\!\!\!^{4,12}}$ and 84% of these tumours weigh >100 g. $^{\!\!\!^{14}}$ In comparison, mean maximal tumour diameter is 7.0 cm in aldosterone-producing adrenocortical carcinomas,⁶ whereas in APA mean tumour size is 2.2 cm. Thus, in general malignant aldosterone-producing tumours appear to be larger than APAs and smaller than adrenal cortical carcinomas. Finally, an algorithm has been proposed using tumour density to ascertain the likelihood of malignancy.15 An irregular shaped tumour >4 cm, with intermediate to high-signal intensity on T2-weighted MRI or high unenhanced CT attenuation values is most likely malignant. Benign tumours are usually <4 cm in diameter, have a smooth, round appearance, are homogeneous and have a low density value.

The patient reported here corroborates that clinicians should be aware that primary hyperaldosteronism can occur in the context of adrenocortical carcinoma.

Table 1. Modified Weiss classification system with
scoring for the tumour of the present patient ¹⁶

	Weight of criteria (value 0-2 points)	Present case	Present case score
Mitotic rate >5/50 HPF	2	13 mitotic cells per 50 high power fields	2
≤25% clear cells	2	<5%	2
Abnormal mitoses	I	Absent	0
Capsular invasion (tumour capsule)	I	Present	Ι
Necrosis	I	Present	I
Nuclear grade Fürhmann III/IV	-	Grade IV	-
> ¹ / ₃ diffuse architecture	-	Present	-
Venous invasion	-	Absent	-
Sinusoidal invasion	-	Present	-
Total score	0-7*		6

Remarkably, metastases may develop without re-occurrence of hyperaldosteronism. Whether postoperative adjuvant medical treatment and close long-term follow-up beneficially affect prognosis is still uncertain.

REFERENCES

- Mattsson C, Young WF Jr. Primary aldosteronism: diagnostic and treatment strategies. Nat Clin Pract Nephr 2006;2:198-208.
- Allolio B, Fassnacht M. Clinical review: Adrenocortical carcinoma: clinical update. J Clin Endocrinol Metab 2006;91:2027-37.
- Ng L, Libertino JM. Adrenocortical carcinoma: diagnosis, evaluation and treatment. J Urology 2003;169:5-11.
- Paton BL, Novitsky YW, Zerey M, et al. Outcomes of adrenal cortical carcinoma in the United States. Surgery 2006;140:914-20.
- Kebebew E, Reiff E, Duh QY, et al. Extent of disease at presentation and outcome for adrenocortical carcinoma: Have we made progress? World J Surg 2006;30:872-8.
- Seccia TM, Fassina A, Nussdorfer GG, et al. Aldosterone-producing adrenocortical carcinoma: an unusual cause of Conn's syndrome with an ominous clinical course. Endocrine-Related Cancer 2005;12:149-59.
- Gicquel C, Bertagna X, Gaston V, et al. Molecular markers and long-term recurrences in a large cohort of patients with sporadic adrenocortical tumors. Cancer Res 2001;6:6762-7.
- Barzon L, Fallo F, Sonino N, et al. Adrenocortical carcinoma: experience in 45 patients. Oncology 1997;54:490-6.
- Arteaga E, Biglieri EG, Kater CE, et al. Aldosterone-producing adrenocortical carcinoma. Preoperative recognition and course in three cases. Ann Int Med 1984;101:316-21.
- Hisamatsu H, Sakai H, Irie J, et al. Adrenocortical carcinoma with primary aldosteronism associated with Cushing syndrome during recurrence. BJU Int 2002;90:971-2.
- Weiss LM. Comparative histologic study of 43 metastasizing and nonmetastasizing adrenocortical tumors. Am J Surg Pathol 1984;8:163-9.

Abma, et al. Malignant aldosterone-producing adrenal tumour.

Netherlands The Journal of Medicine

- 12. Aubert S, Wacrenier A, Leroy X, et al. Weiss System Revisited: a clinicopathologic and immunohistochemical study of 49 adrenocortical tumors. Am J Surg Path 2002;26:1612-9.
- NIH state-of-the-science statement on management of the clinically inapparent adrenal mass ("incidentaloma"). NIH Consens State Sci Statements 2002;19(2):1-25.
- Luton JP, Cerdas S, Billaud L, et al. Clinical features of adrenocortical carcinoma, prognostic factors, and the effect of mitotane therapy. N Engl J Med 1990;322:1195-201.
- McNicholas MM, Lee MJ, Mayo-Smith WW, Hahn PF, Boland GW, Mueller PR. An imaging algorithm for the differential diagnosis of adrenal adenomas and metastases. AJR 1995;165:1453-9.

MONTHLY NJM ONLINE HITLIST

The table lists online hits for all articles published in the March issue of the *Netherlands Journal of Medicine* (available online on Pubmed since 18 March 2008).

Article	Hits
EDITORIAL	
Hypoandrogenism in obese men: pathophysiological implications versus practical consequences	82
REVIEW	
HPV-related anogenital disease and HIV infection: not always 'ordinary' condylomata acuminata	126
ORIGINAL ARTICLES	
High prevalence of hypogonadotropic hypogonadism in men referred for obesity treatment	103
Deteriorating glucose tolerance status is associated with left ventricular dysfunction - the Hoorn Study	75
CASE REPORTS	
Goitre and hearing impairment in a patient with Pendred syndrome	144
A young woman with a severe bilateral pneumonia as the presenting sign of an adrenal carcinoma	180
Progressive renal disease despite immunosuppressive therapy in a patient with Wegener's granulomatosis	92
PHOTO QUIZZES	
Pituitary failure due to postpartum DIC: reversible diabetes insipidus and hypogonadism	124
Small black spots in the stomach and duodenum	123
LETTER TO THE EDITOR	
Nephrogenic systemic fibrosis in stage 4 kidney disease, what is the alternative?	104
SPECIAL REPORTS	
Thyroid function disorders - Guidelines of the Netherlands Association of Internal Medicine	218
50 years Netherlands Journal of Medicine - The next 10 years: 1986-1995	77
MONTHLY NJM ONLINE HITLIST	48
For all articles published in December 2007	
Total	1496

Abma, et al. Malignant aldosterone-producing adrenal tumour.

Goserelin-induced transient thyrotoxicosis in a hypothyroid woman on L-thyroxine replacement

A.C. van Bon^{*}, W.M. Wiersinga

Department of Endocrinology and Metabolism, Academic Medical Center, University of Amsterdam, the Netherlands, *corresponding author: tel.: +31 (0)20-566 60 71, fax: +31 (0)20-691 76 82, e-mail: a.c.vanbon@amc.nl

ABSTRACT

An increase in free thyroxine (fT4) and a decrease in thyroidstimulating hormone (TSH) was observed in a hypothyroid woman on levothyroxine treatment after implantation of goserelin, a gonadotropin-releasing hormone (GnRH) analogue. In the literature no data are available that describe a drug interaction between GnRH analogues and thyroid hormone replacement. Our hypothesis to explain this observation is that goserelin decreased serum thyroxinebinding-globulin (TBG), resulting in an increase in fT4 and thereby a decrease in serum TSH.

KEYWORDS

GnRH analogue, hypothyroidism, sex hormones, thyroid function

INTRODUCTION

Sometimes patients ask their doctors questions about drug interactions, which are hard to answer because the literature contains insufficient data on the particular topic. In our case, the question was if there was a known drug interaction between thyroxine and goserelin, a gonadotropin-releasing hormone (GnRH) analogue. Nothing could be found in the literature on such an interaction. Subcutaneous implantation of goserelin will suppress luteinising hormone (LH) and follicle-stimulating hormone (FSH) via sustained delivery of GnRH, resulting in a decrease in oestrogens and chemical castration. The question from our patient, who was on levothyroxine replacement because of primary hypothyroidism, led us to hypothesise that in her case goserelin administration could indeed have an adverse interaction with thyroxine treatment. For, the fall in serum oestrogens will decrease the serum concentration of thyroxine-binding globulin (TBG), the major transport protein for thyroid hormones in serum. Consequently less thyroid hormone is needed for TBG binding. If the thyroid gland is unable to decrease its thyroxine secretion (as in our patient), continuation of the exogenous dose of thyroxine might result in an increase of serum free thyroxine (fT4). This case report tests our hypothesis that this indeed might happen.

CASE REPORT

A 41-year-old woman with Hashimoto's hypothyroidism, euthyroid on 100 mg thyroxine for several years, was seen at our outpatient clinic. She suffered from metrorrhagia and had tried several hormonal treatment modalities without success. The next step would be subcutaneous implantation of goserelin to induce chemical castration. She was concerned about a possible interaction between thyroxine and goserelin (Zoladex), a GnRH analogue. In view of our hypothesis that the thyroxine replacement dose might become too high we decided to control her thyroid function two weeks after implantation and planned a visit one week thereafter. The thyroxine replacement dose was not changed. One week after administration of goserelin, she complained of tingling in arms and neck, flushes and hyperhydrosis. The general practitioner administered nitroglycerine, the tingling in the arms wore off and she was admitted to a cardiac care unit elsewhere. Ischaemic cardiac disease was not diagnosed; thyroid function was not measured.

Figure 1 shows the results of her thyroid function during a follow-up of 12 weeks after implantation of goserelin. Two weeks after implantation the fT4 had increased to 27.4 pmol/l with a fall of thyroid-stimulating hormone (TSH) to 0.31 mU/l. The TBG was reduced from 330 nmol/l to 290 nmol/l and serum oestradiol was suppressed below 0.04 nmol/l. Three weeks after implantation of goserelin, the fT4 was normal (20 pmol/l); TSH was still decreased and normalised later. TBG and oestradiol were not measured at that time. After seven weeks of implantation, the TBG concentration was 300 nmol/l and the oestradiol normalised to 0.16 nmol/l. Triiodothyronine (T3) did not change during the observation period. The goserelin implantation was not repeated because of her symptoms.

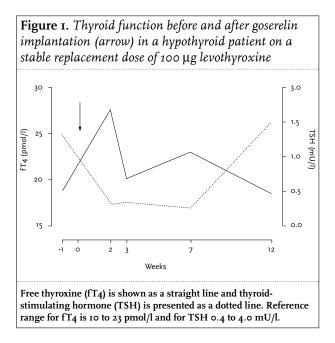

DISCUSSION

We hypothesised that an elevated fT4 might occur after implantation of goserelin which might necessitate a lowering of the thyroxine replacement dose. Our observation in the patient supported the hypothesis: fT4 levels increased and TSH became suppressed. The causal role of the decrease in serum TBG is supported by data from the literature. Baha and Arafah studied two groups of women with breast cancer: women with normal thyroid function and hypothyroid women who were adequately substituted with levothyroxine replacement.¹ Both groups were treated with the oral androgen, fluoxymesterone. Serum TBG and total T4 decreased significantly in both groups within four and two weeks, respectively. In the control group fT4 levels remained unchanged and TSH decreased slightly. In the hypothyroid group on levothyroxine replacement fT4 levels increased and TSH decreased within two weeks. These biochemical changes were associated with complaints of tachycardia, hyperhydrosis and insomnia. Thyroid hormone doses had to be reduced by between 25 and 50% to maintain euthyroidism. After discontinuation of the androgens, the TSH levels increased and fT4 levels decreased when patients continued on the same thyroxine dose. TBG levels returned to normal after eight to ten weeks after therapy was discontinued.

The opposite study was done several years later.² Thirty-six postmenopausal women were given oral oestrogens. In both groups TBG and total T₄ became significantly elevated after 12 weeks but in the healthy group TSH and fT₄ did not change. In the hypothyroid women on thyroxine replacement fT₄ and TSH were significantly decreased and elevated, respectively, at 12 weeks; one woman had symptoms of hypothyroidism and needed an increase in levothyroxine replacement dose. This effect persisted during the whole study period. No data were shown after discontinuation of oestrogens.

The difference in fT₄ and TSH between the control groups and the women on thyroxine is explained by the notion that subjects on levothyroxine replacement are not able to adjust their serum fT4 concentration via changes in the TSH secretion. For example, administration of androgens will decrease TBG, in all likelihood due to a decrease of glycosylation of TBG and thereby an increase in the clearance of TBG.3 According to the law of mass action, the reduction in TBG will increase the free fraction of circulating thyroxine (fT₄), followed by a decrease in TSH secretion. Under physiological conditions the lower TSH secretion will reduce thyroxine secretion by the thyroid gland, and the equilibrium between bound and fT4 in the circulation is restored under normalisation of serum fT4. In hypothyroid patients on a fixed dose of exogenous thyroxine the adaptation to changes in serum TBG via the negative feedback of thyroid hormones on the pituitary is failing.

Upon administration of androgens to women the decrease in TBG concentration as reported by Arafah is between 9 to 13 mg/l (167 to 241 nmol/l).¹ The TBG level in our patient decreased by only 40 nmol/l upon suppression of endogenous oestrogens. Thus the decrease in our patient was modest and may explain the limited increase in fT4 and minimal decrease in TSH. The effect of sex hormone therapy on thyroid function depends on the route of administration. Transdermal oestrogens or testosterone therapy do not raise serum TBG and therefore do not alter the fT4 level, because transdermal sex hormones do not have a hepatic first-pass effect in contrast to oral sex hormones.^{4,5} Thus the transdermal route is preferable in women receiving thyroid-hormone replacement.

TBG and T₄ are also influenced by tamoxifen, droloxifene⁶ and by intramuscular testosterone⁷ (*table 1*). No data of alterations in fT_4 due to tamoxifen or intramuscular

	TBG	T4	Free T ₄	TSH
Oral oestrogens	Ţ	Ţ	= ↓ (Hypo on T4)	
Transdermal oestrogens	=	=	=	=
Tamoxifen, droloxifene	\uparrow	\uparrow	No data	No data
Oral androgens	\downarrow	\downarrow	= ↑ (Hypo on T4)	
Intramuscular testosterone	\downarrow	\downarrow	=	=
Transdermal testosterone	=	=	No data	No data
Goserelin	\downarrow	\downarrow	↑ (Hypo on T4)	()1

testosterone are known in patients with hypothyroidism. But it can be assumed that fT4 levels would change in substituted hypothyroidism. The clinical relevance of these changes is minor in many but not all patients as shown by Arafah.^{1,2} The symptoms in our patient after goserelin implantation are, in our opinion, non-thyroid-related side effects. First TSH was not completely suppressed and second, T3 remained unchanged.

CONCLUSION

Our advice is to check thyroid function regularly in patients on thyroid hormone substitution therapy who are being treated with sex hormones.

R E F E R E N C E S

- Baha M, Arafah MD. Decreased levothyroxine requirement in woman with hypothyroidism during androgen therapy for breast cancer. Ann Intern Med 1994;121:247-51.
- Baha M, Arafah MD. Increased need for thyroxine in woman with hypothyroidism during estrogen therapy. N Engl J Med 2001;344:1743-9.
- Ain KB, Mori Y, Refetoff S. Reduced clearance rate of thyroxine-binding globulin (TBG) with increased sialylation: a mechanism for estrogeninduced elevation of serum TBG concentration. J Clin Endocrinol Metab 1987;65:689-96.
- Chetkowski RJ, Meldrum DR, Steingold KA, et al. Biological effects of transdermal estradiol. N Engl J Med 1986;314:1615-20.
- Shifren JL, Braunstein GD, Simon JA, et al. Transdermal testosterone treatment in women with impaired sexual function after oophorectomy. N Engl J Med 2000;343:682-8.
- Marqusee E, Braverman LE, Lawrence JE, Carroll JS, Seely EW. The effect of droloxifene and estrogen on thyroid function in the postmenopausal women. J Clin Endocrinol Metab 2000;85:4407-10.
- Bisschop PH, Toorians AW, Endert E, Wiersinga WM, Gooren LJ, Fliers E. The effects of sex-steroid administration on the pituitary-thyroid axis in transsexuals. Eur J Endocrinol 2006;155:11-6.

Van Bon, et al. Goserelin-induced transient thyrotoxicosis.

Insulin requirement after one year of insulin therapy in type 2 diabetic patients dependent on fasting C-peptide

Dear Editor,

The aim of our study was to evaluate any relationship between fasting C-peptide level and insulin requirement in newly insulin-treated type 2 diabetic patients with sulphonylurea failure. Additionally, we determined the predictive value of C-peptide as a parameter for insulin requirement. A total of 110 patients with secondary failure of sulphonylurea were investigated.

Patients were divided into four groups: patients with C-peptide <1.0 ng/ml (n=16), 1.0 to 1.9 ng/ml (n=44), 2.0 to 3.4 ng/ml (n=36) and >3.5 ng/ml (n=14) as groups with low, normal, moderately high and very high peptide. We measured insulin requirement, fasting blood glucose (FBG), HbA_{1c} and body weight at the beginning of insulin therapy and one year later. In addition, the C-peptide/FBG quotient was calculated in all patient groups.

Patients with higher C-peptide showed a higher body weight, the difference was significant (p<0.01). At the beginning as well as at the end of the study, insulin requirement was greater in the group with low C-peptide after adjustment for the body weight.

The insulin requirement was IU/kg/day 0.52 ± 0.21 in the low C-peptide group and 0.37 ± 0.15 in patients with

Figure 1. Insulin requirement – weight adjusted – at the beginning (4 weeks insulin therapy) and at the end (12 months insulin therapy) – dependent on the *C*-peptide levels before the start of insulin therapy

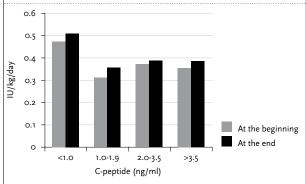

normal C-peptide (p<0.01) as can be seen in *figure 1*. HbA1c decreased similarly (1.5 to 1.8%) and the gain in body weight was also the same in each group (on average 2.5%) All the data are summarised in *table 1*. The ratio of C-peptide/FBG <0.01 was the most sensitive predictor for

Table 1. Insulin requirement, weight gain and metabolic control dependent on the basal C-peptide one year after the start of insulin therapy

	C-peptide			
	<1.0 ng/ml	1.0-1.9 ng/ml	2.0-3.4 ng/ml	≥3.5 ng/ml
Body weight (kg)	$73 \pm 134^*$	$76 \pm 12^{*}$	78 ± 14	$95 \pm 17^{*}$
Gain in body weight (%)	2.8	2.9	2.5	2.3
HbA _{1c} (5)	7.9 ± 1.2	7.8 ± 1.2	8.1 ± 1.1	7.9 ± 1.4
Decrease (%)	I.7	1.8	1.5	1.8
Triglycerides (mg/dl)	188 ± 82	198 ± 99	$202 \pm I02$	212 ± 96
Decrease (%)	11.3	20.I	16.5	19.1
Cholesterol (mg/dl)	199 ± 56	202 ± 64	204 ± 69	199 ± 54
Decrease (%)	6.8	9.8	12	13.1
Insulin dose (IU/day)	$38 \pm 16^*$	28 + 12 [*]	31 ± 15	$37 \pm 13^{*}$
Increase (%)	11.7	8.4	6.4	8.3
Insulin dose (IU/kg/day)	$0.52 \pm 0.21^{**}$	0.37 + 0.15**	0.40 ± 0.17	0.40 ± 0.13
Increase (%)	8.3	2.7	5.2	7.5

insulin requirement in the groups with low and normal C-peptide (100 and 93%, respectively), but not in patients with higher C-peptide (67 and 21% respectively).

In earlier years, basal as well as stimulated C-peptide (after glucagon stimulation) were used as an indicator for insulin requirement in type 2 diabetic patients undergoing oral antidiabetic therapy.¹⁻³ In several studies it has been shown that low C-peptide concentrations demonstrate insulin deficiency, and high concentrations insulin resistance.⁴⁻⁵ The relation between fasting C-peptide and fasting blood sugar has been described as a more potent marker for insulin dependency.^{1,4,6} In our study a ratio of C-peptide/NBG <0.01 was found in all patients with low and in nearly all subjects with normal C-peptide. Thus, this quotient was only a potent predictor for insulin requirement in patients with low and normal C-peptide (<2.0 ng/ml).

In summary, insulin requirement was significantly higher in the low C-peptide group, though the body weight increases with the rising C-peptide levels. The ratio C-peptide/FBG <0.01 has a predictive potency only in patients with low and normal C-peptide.

G. Biesenbach^{*}, G. Bodlaj, H. Pieringer, A. Raml

2nd Department of Medicine, General Hospital, Krankenhausstrasse 9, Linz Kinz 4020, Austria, *corresponding author: e-mail: georg.biesenbach@akh.linz.at

R E F E R E N C E S

- Keller U, Pasquel M, Berger W. C-peptide determination in diabetics for the evaluation of insulin requirement. Schweiz Med Wschr 1987;117:187-92.
- Lee A, Morley. Classification of type 2 diabetes by clinical response to metformin-troglitazone combination and C-peptide criteria. Endoc Pract 1999;5:305-13.
- Wolffenbuttel BH, Sels JP, Rondas-Colbers GJ, Menheere PP. Prognostic factors for successful insulin therapy in subjects with type 2 diabetes. Neth J Med 1999;54:63-9.
- 4. Relimpio F, Losada F, Pumar A, et al. Relationships of C-peptide levels and the C-peptide/blood sugar ratio with clinical/biochemical variables associated with insulin resistance in orally-treated, well-controlled type 2 diabetic patients. Diabetes Res Clin Pract 1997;36:173-80.
- Grant PJ, Barlow E, Milles DW. Plasma C-peptide levels identify insulin-treated diabetic patients suitable for oral hypoglycaemic therapy. Diabet Med 1984;1:284-6.
- Rigalleau V, Baillet-Blanco L, Perlemoine C, Salmi LR, Gin H. Lower plasma triglycerides are associated with increased need for insulin requirement in poorly controlled type 2 diabetic patients. Diabet Med 2005;22:877-81.

The utility of genetic testing in the diagnosis of familial Mediterranean fever

Dear Editor,

In their otherwise excellent review of familial Mediterranean fever (FMF), Lidar and Livneh argue against testing for Mediterranean fever gene (MEFV) mutations both in their diagnostic algorithm and in their subsequent discussion of the case.¹ Although the clinical criteria for FMF are highly sensitive and specific, incorporation of genetic testing will not only confirm the diagnosis but adds valuable information about prognosis as the frequency of secondary amyloidosis varies between genotypes.²

Moreover, identifying the MEFV mutations in affected cases is crucial if genetic testing is to be offered to other family members. The FMF phenotype can show considerable intrafamilial variation and siblings of affected cases could be asymptomatic but still develop amyloidosis (type II FMF) which is potentially avoidable if treatment is instigated in a timely manner. Finally, mutation analysis for the common FMF mutations is inexpensive and readily available. For these reasons genetic testing should be an integral part of the diagnostic work-up of suspected cases, even when the clinical picture is obvious.

M. Tischkowitz

Department of Medical Genetics, Jewish General Hospital, A802, 3755 Cote St Catherine, Montreal Quebec H2T 1E2, Canada, e-mail: marc.tischkowitz@mcgill.ca

REFERENCES

- 1. Lidar M, Livneh A. Familial Mediterranean fever: clinical, molecular and management advancements. Neth J Med 2007;65:318-24.
- Shohat M, Magal N, Shohat T, et al. Phenotype-genotype correlation in familial Mediterranean fever: evidence for an association between Met694Val and amyloidosis. Eur J Hum Genet 1999;7:287-92.

ANSWER TO LETTER TO THE EDITOR

Dear Editor,

We agree with Dr Tischkowitz's comment regarding the importance of MEFV mutation analysis in assessing the prognosis of a patient with FMF. The presence of the M694V genotype has indeed been associated with a phenotypically more severe disease as well as an increased risk of developing amyloidosis. We also affirm Dr Tischkowitz's contention that identification of this genotype should prompt screening of family members for the presence of asymptomatic amyloidosis (phenotype II). Our difference of opinion, therefore, is merely semantic.¹ While we do not routinely recommend MEFV mutation analysis in the diagnostic work-up of a patient, as the finding of one, two or null mutations will not add or distract from the clinical diagnosis when the patient fulfills the Tel-Hashomer criteria, we do propose genetic testing, a priori, in clinically equivocal cases

in which identification of two MEFV mutations serves to confirm the diagnosis of FMF. We also believe that mutation analysis has an important role in the prognostic work-up of a clinically diagnosed patient, for the reasons mentioned above.

M. Lidar^{*}, A. Livneh

Heller Institute of Medical Research, Sheba Medical Center, Israel, ^{*}corresponding author: e-mail: merav.lidar@ sheba.health.gov.il

REFERENCE

1. Lidar M, Livneh A. Familial Mediterranean fever: clinical, molecular and management advancements. Neth J Med 2007;65:318-24.

Aims and scope

The Netherlands Journal of Medicine publishes papers in all relevant fields of internal medicine. In addition to reports of original clinical and experimental studies, reviews on topics of interest or importance, case reports, book reviews and letters to the editor are welcomed.

Manuscripts

Manuscripts submitted to the Journal should report original research not previously published or being considered for publication elsewhere. Submission of a manuscript to this Journal gives the publisher the right to publish the paper if it is accepted. Manuscripts may be edited to improve clarity and expression.

Language

The language of the Journal is English. English idiom and spelling is used in accordance with the Oxford dictionary. Thus: Centre and not Center, Tumour and not Tumor, Haematology and not Hematology.

Submission

All submissions to the *Netherlands Journal of Medicine* should be submitted online through Manuscript Central at http:// mc.manuscriptcentral.com/nethjmed. Authors should create an account and follow the instructions. If you are unable to submit through Manuscript Central contact the editorial office at g.derksen@aig.umcn.nl, tel.: +31 (0)24-361 04 59 or fax: +31 (0) 24-354 17 34.

Preparation of manuscripts

Type all pages with double spacing and wide margins on one side of the paper. To facilitate the reviewing process, number the lines in the margin and the pages.

Subheadings should not exceed 55 characters, including spaces.

Abbreviations: Measurements should be abbreviated according to SI units. All other abbreviations or acronyms should be defined on the first appearance in the text. Use a capital letter for generic names of substances and materials.

A *Covering letter* should accompany the manuscript, identifying the corresponding person (with the address, telephone number, fax number and e-mail address). Conflicts of interest, commercial affiliations, consultations, stock or equity interests should be specified. In the letter one to three sentences should be dedicated to what this study adds. The letter should make it clear that the final manuscript has been seen and approved by all authors. All authors should sign the letter. The letter should either be submitted through http://mc.manuscriptcentral.com/nethjmed or faxed to the editorial office (+31 (0)24-354 17 34).

Divide the manuscript into the following sections: Title page, Abstract, Keywords, Introduction, Materials and Methods, Results, Discussion, Acknowledgements, References, Tables and Figures with Legends.

The *Title page* should include authors' names, degrees, academic addresses, correspondence address, including telephone number, fax number, e-mail address and grant support. Also the contribution of each author should be specified.

The title should be informative and not exceed 90 characters, including spaces. Avoid use of extraneous words such as 'study', 'investigation' as well as priority claims (new, novel, first). Give a running title of less than 50 characters. If data from the manuscript have been presented at a meeting, list the name, date and location of the meeting and reference and previously published abstracts in the bibliography. Give a word count (including references, excluding tables and legends) at the bottom of this page.

The *Abstract*, not exceeding 250 words, should be written in a structured manner and with particular care. In original articles, the Abstract should consist of the following paragraphs: Background, Methods, Results and Conclusion. They should briefly describe the problem being addressed in the study, how the study was performed and which measurements were carried out, the most relevant results, and what the authors conclude from the results.

Keywords: Include three to five keywords.

The *Introduction* should be brief and set out the purposes for which the study has been performed.

The *Materials and methods* should be sufficiently detailed so that readers and reviewers can understand precisely what has been done without studying the references directly. The description may be abbreviated when well-accepted techniques are used.

The *Results* should be presented precisely, without discussion.

The *Discussion* should directly relate to the study being reported. Do not include a general review of the topic, but discuss the pertinent literature.

Acknowledgement: All funding sources should be credited here. Also a statement of conflicts of interest should be mentioned.

References should be numbered consecutively as they appear in the text (after the punctuation and in square brackets). Type the reference list with double spacing on a separate page. References should be in the language they are published in, conform the 'Vancouver' style for biomedical journals (N Engl J Med 1991;324:424-8).

Journal abbreviations should conform to the style used in the Cumulated Index Medicus. Examples:

- Smilde TJ, van Wissen S, Wollersheim H, Kastelein JJP, Stalenhoef AFH. Genetic and metabolic factors predicting risk of cardiovascular disease in familial hypercholesterolemia. Neth J Med 2001;59:184-95.
- Kaplan NM. Clinical Hypertension. 7th ed. Baltimore: Williams & Wilkins; 1998.
- Powell LW, Isselbacher KJ. Hemochromatosis. In: Braunwald E, Fauci AS, Kasper DL, et al., editors. Harrison's Principles of Internal Medicine. 15th edition. New York: McGraw-Hill; 2001. p. 2257-61.

Please note that all authors should be listed when six or less; when seven or more, list only the first three and add et al. Do not include references to personal communications, unpublished data or manuscripts either 'in preparation' or 'submitted for publication'. If essential, such material may be incorporated into the appropriate place in the text. Recheck references in the text against the reference list after your manuscript has been revised.

The use of bibliographic software programmes that are designed to generate reference lists such as Reference Manager[®] or Endnote[®] is highly encouraged. Authors can use the predefined output 'Vancouver' style from these programmes.

Tables should be typed with double spacing each on a separate page, numbered consecutively with Arabic numerals, and should contain only horizontal lines. Provide a short descriptive heading above each table with footnotes and/or explanation underneath.

Figures must be suitable for high-quality reproduction (>300 DPI). Submit line drawings made in Word or other computer programmes but not in a PowerPoint file. Colour figures are occasionally possible and will be charged to the authors.

Legends for figures should be typed, with double spacing, on a separate page.

Case reports

Case reports containing concise reports on original work will be considered for publication. Case reports which are relevant for understanding the pathophysiology or clinical presentation of disease may also be accepted under this heading. Selection of case reports will be based on criteria as outlined in a special report by the editors (Drenth et al. The case for case reports in the Netherlands Journal of Medicine. Neth J Med 2006;64(7):262-4). We advise potential authors to take notice of the instructions in this report. Articles published in this section should be no longer than 1000 words, and supplied with a summary of about 60 words, preferably no more than two figures and/or tables, and no more than 15 references.

Mini reviews

Mini reviews are concise notes that bring the reader up to date with the recent developments in the field under discussion. The review article should mention any previous important reviews in the field and contain a comprehensive discussion starting with the general background of the field. It should then go on to discuss the salient features of recent developments. The authors should avoid presenting material which has already been published in a previous review. The manuscript should be divided as follows: title page, abstract and main text. The text may be subdivided further according to the areas to be discussed. The text should not exceed 2500 words.

Letters to the editor (correspondence)

Letters to the editor will be considered by the editorial board. Letters should be no more than 400 words. Please use SI units for measurements and provide the references conform the Vancouver style (N Engl J Med 1991;324:424-8). No more than one figure is allowed. For letters referring to articles previously published in the Journal, the referred article should be quoted in the list of references.

Photo quiz

A photo quiz should not exceed 500 words and include no more than two figures and four references conform the Vancouver style. Abbreviations of measurements should be quoted in SI units.

Book reviews

The editorial board will consider articles reviewing books.

Reviewing process

After external and editorial review of the manuscript the authors will be informed about acceptance, rejection or revision. We require revision as stated in our letter.

Proofs

Proofs will be sent to the authors to be carefully checked for printer's errors. Changes or additions to the edited manuscript cannot be allowed at this stage. Corrected proofs should be returned to the editorial office within two days of receipt.

Offprints

These are not available. The first author receives a sample copy of the Journal with the published article.

An unusual cause of cervical lymphadenopathies

M. Sagit^{1*}, I. Akin¹, B.O. Elverici¹, C. Yurdakul²

Departments of ¹ENT and ²Pathology, Diskapi Yıldırım Beyazıt Training and Research Hospital, Yakacık Mahallesi Bulut Sokak No:40/13, Keçiören- Ankara 06310, Turkey, ^{*}corresponding author: tel.: +90 312359 38 83, fax: +90 312318 66 90, e-mail: musagit@yahoo.com

CASE REPORT

A 41-year-old female presented to our department with a three-week history of fever, and painful and tender swelling in the right side of her neck. After several cycles of antibiotherapy no improvement was observed.

On admission, her general condition was good, with an axillary temperature of 38° C, which usually increased at night. On physical examination, she had multiple and tender lymphadenopathies located in the right upper and middle jugular chain and posterior triangle of the neck; the largest was 2 x 2 cm in diameter. Physical examination revealed no other abnormalities.

Laboratory studies showed no abnormalities. A purified protein derivative (PPD) test was negative. Blood, urine, and throat cultures grew no organisms. Serology titres for Ebstein-Barr virus, cytomegalovirus, herpes simplex virus, *Toxoplasma, Rubella* and *Brucella* were negative. A cervical magnetic resonance imaging (MRI) scan demonstrated multiple lymphadenopathies which were 1.5 x 2 cm in

diameter in the right upper and lower anterior cervical region and posterior cervical region (*figure 1*).

Due to the persistence of fever and swelling for three weeks, a fine-needle aspiration cytology was performed. Cytological features suggested a reactive lymphadenitis, but a proliferative disease could not be excluded. Thus, an excisional biopsy was performed, with removal of one of the enlarged cervical nodes. Histopathological examination of cervical lymph node biopsy disclosed necrotic areas, histiocytic accumulation, lymphocyte and immunoblast infiltration. Immunohistochemical study showed positive staining for CD68 on histyoctes (*figure 2*).

WHAT IS YOUR DIAGNOSIS?

See page 263 for the answer to this photo quiz.

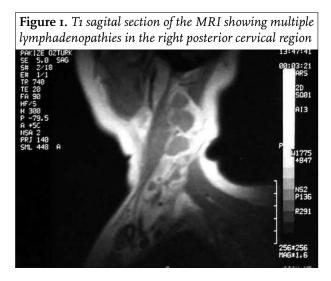

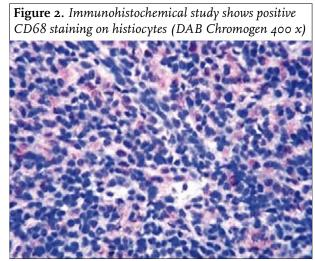

Netherlands The Journal of Medicine

ANSWER TO PHOTO QUIZ (ON PAGE 262) AN UNUSUAL CAUSE OF CERVICAL LYMPHADENOPATHIES

DIAGNOSIS

Based upon these histopathological findings, the diagnosis of Kikuchi-Fujimoto histiocytic necrotising lymphadenitis was made. There are no definite laboratory tests available for the diagnosis of Kikuchi-Fujimato disease (KFD). Definitive diagnosis of KFD can only be made on direct histopathological examination of a lymph node biopsy. The typical histopathological features of the KFD include lymph node necrosis with karyorrhexis surrounded by histiocytes, without granuloma, neutrophil or plasma cell infiltration.¹ Its recognition is crucial, especially because this disease can be mistaken for systemic lupus erythematosus and malignant lymphoma.²

There is no radiographic finding specific for KFD. Computed tomography and MRI do not yield features that distinguish KFD from other diseases which commonly involve lymph nodes such as lymphoma, tumour metastases, or tuberculosis.³

The characteristic clinical presentation is cervical lymphadenopathy, which is often painful or tender on palpation. Occasionally the sole symptom of the disease is a fever of unknown origin without other associated clinical features. Additional complaints include nausea, diarrhoea, headache, dermatological lesions and constitutional disturbances.²

There is no specific treatment for KFD, analgesicsantipyretics, nonsteroidal anti-inflammatory drugs and corticosteroids may be used to relieve distressing local and systemic complaints. Spontaneous recovery occurs in one to four months. However, a small percentage of cases may have a recurrence within a few weeks from the first event and relapses have been described many years after the initial episode.⁴ Together with the high risk for development of an autoimmune disease or malignancy such as lymphoma, these characteristics mean that long-term follow-up is mandatory for these patients.

Cervical lymph node enlargement with a prolonged fever requires a careful differential diagnosis which should include the possibility of KFD.

REFERENCES

- Dorfman RF, Berry GJ. Kikuchi's histiocytic necrotizing lymphadenitis: an analysis of 108 cases with emphasis on differential diagnosis. Semin Diagn Pathol 1988;5:329-45.
- Yılmaz M, Camcı C, Sari I, et al. Histiocytic necrotizing lymphadenitis mimicking systemic lupus erythematosus: a review of two cases. Lupus 2006;15:384-7.
- Na DG, Chung TS, Byun HS. Kikuchi disease: CT and MR findings. Am J Neuroradiol 1997;18:1729-32.
- 4. Mohanty SK, Arora R, Saha M. Kikuchi-Fujimoto disease: an overview. J Dermatol 2002;29:10-4.

Skin lesions as a first presentation

A.J.G. Jansen¹, M.B.L. Leijs², H.F.G.M. van den Ingh³, T.T. Tio^{1*}

Departments of ¹Dermatology, ²Haematology and ³Pathology, Medical Center Rijnmond Zuid, Rotterdam, the Netherlands, ^{*}corresponding author (currently Department of Internal Medicine): tel.: +31 (0)10-291 15 56, e-mail: tiot@mcrz.nl/ajgjansen@yahoo.com

CASE REPORT

A healthy 79-year-old man presented to the Department of Dermatology in September 2003 with purple-red, swollen lesions involving the whole body for a period of five weeks (*figure 1*). The eyebrows of the right eye were swollen, the upper more than the lower. At that time laboratory results were: haemoglobin 7.2 mmol/l, platelet count 162 x 10^{9} /l, white blood cell count 6.9 x 10^{9} /l with a monocytosis of 20.9% and C-reactive protein of 255 mg/l. Skin biopsy is shown in *figure 2*.

WHAT IS YOUR DIAGNOSIS?

See page 265 for the answer to this photo quiz.

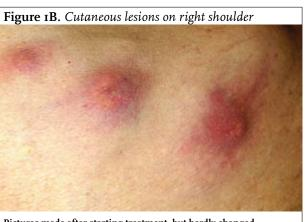

Pictures made after starting treatment, but hardly changed compared with moment of presentation.

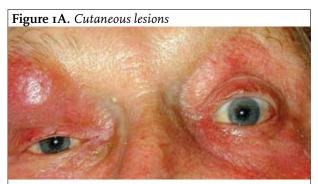

Pictures made after starting treatment, but hardly changed compared with the moment of presentation.

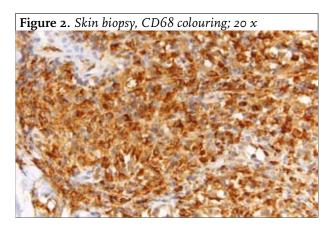

ANSWER TO PHOTO QUIZ (ON PAGE 264) SKIN LESIONS AS A FIRST PRESENTATION

DIAGNOSIS

Bone marrow aspiration showed a hypercellular bone marrow with an increase of atypical myeloid blasts. The skin and bone marrow biopsy were negative for CD79a CD20, CD 3 and S-100 and positive for Lysozyme, CD43, CD13 and CD68. The diagnosis of chronic myelomonocytic leukaemia (CMML) was made and he was treated with etoposide 50 mg daily. Due to toxicity, the etoposide treatment had to be stopped and the patient died in November 2003 of respiratory insufficiency.

CMML is a haematological malignancy characterised by a wide heterogeneity of clinical presentations and course of disease. In 2001 the World Health Organisation (WHO) re-classified acute myeloid leukaemia (AML), including myelodysplastic syndrome (MDS), chronic myeloproliferative disease (CMPD) and the myelodysplastic/ myeloproliferative (MDS/MPD) clonal haematopoietic stem cell diseases.¹ The features of MDS/MPD overlap with those of MDS and CMPD, and CMML was re-classified into MDS/MPD by the WHO. The incidence of CMML is 0.46/100,000. The natural course of CMML is variable, with a median three-year survival of 29%.²

The most common presenting symptoms in CMML are caused by bone marrow dysfunction and the resultant peripheral blood cytopenia. CMML has been associated with various dermatological conditions, but rarely involves the skin directly.³ Skin involvement is often a late stage of the disease. The clinical appearance of leukaemia cutis is highly variable and described as an erythematous

maculopapular rash, numerous widespread skin nodules of less than I mm in diameter, an unusual localised bullous lesion, and a widespread itchy rash. The most important treatment for CMML is systemic chemotherapy. For cutaneous lesions, however, the addition of whole-body electron-beam irradiation followed by consolidation chemotherapy may be advised.⁴

A C K N O W L E D G M E N T

The authors thank J.M.L. Stouthard, MD, PhD, for critically reading the manuscript.

REFERENCES

- Jaffe ES, Harris, NL, Stein H, Vardiman, JW. World Health Organisation Classification of tumours: pathology & genetics: tumours of haematopoietic and lymphoid tissues. 3rd ed. Lyon: World Health Organisation, 2001.
- Phekoo KJ, Richards MA, Møller H, Schey SA. South Thames Haematology Specialist Committee. The incidence and outcome of myeloid malignancies in 2,112 adult patients in South East-England. Haematologica 2006;91:1400-4.
- Longacre TA, Smoller BR. Leukemia cutis. Analysis of 50 biopsy-proven cases with an emphasis on occurrence in myelodysplastic syndromes. Am J Clin Pathol 1993;100:276-84.
- Baer MR, Barcos M, Farrell H, Raza A, Preisler HD. Acute myelogenous leukemia with leukemic cutis. Eighteen cases seen between 1969 and 1986. Cancer 1989;63:2192-200.

Netherlands The Journal of Medicine

SPECIAL REPORT

50 years Netherlands Journal of Medicine

The history of covers and publishers

