A case of late-onset systemic sclerosis with ruptured silicone breast implants

J. Meijs^{1*}, J.K. de Vries-Bouwstra¹, J.W. Cohen Tervaert², K. Hoogenberg³

¹Department of Rheumatology, Leiden University Medical Center, Leiden, the Netherlands, ²Department of Internal Medicine and Immunology, Maastricht University, Maastricht, the Netherlands, ³Department of Internal Medicine, Martini Hospital, Groningen, the Netherlands, *corresponding author: email: J.Meijs@lumc.nl

ABSTRACT

Background: It is still unresolved whether there is a relationship between silicone breast implants (SBIs) and late-onset systemic sclerosis (SSc).

Case description: A 83-year-old female was diagnosed with limited cutaneous SSc. During follow-up the presence of ruptured SBIs was confirmed. We provide a literature review concerning SBIs and development of SSc, particularly in relation to age of onset.

Conclusion: Data about age of onset are incomplete and no details on the rupture of SBIs are reported; however, an association between SSc and SBIs possibly exists.

KEYWORDS

Systemic sclerosis, scleroderma, silicone breast implants, connective tissue diseases, late onset

INTRODUCTION

The aetiology of systemic sclerosis (SSc) is unknown, but interactions between environmental factors, including silicone and silica, and epigenetic features are reported to be important.¹ At present, although many studies have been performed concerning this relationship it is still a matter of discussion whether the association between SSc and silicone breast implants (SBIs) is causal. The interest in this association started in 1964 and 290 case reports had been published by 1998.² However, epidemiological findings concerning this relationship are controversial.³ Individual studies suggested an increased relative risk,^{4.5} but meta-analyses only found an increased occurrence of rheumatoid arthritis and Sjogren's syndrome in patients with SBIs, but no increased risk of development of SSc.^{3.6-8}

What is known about this topic?

The evidence whether there is an association between SSc and SBIs is inconclusive, since individual studies are rarely adequately adjusted for potential confounders.

What does this add?

We have presented a patient with late-onset SSc and ruptured SBIs. The published data reporting on age of SSc onset in relation to time since implantation and possible rupturing of SBIs are incomplete. In patients with suspected SBI ruptures, MRI is the most accurate test to confirm SBI rupture. Replacement or removal of ruptured SBIs may result in a better health status in patients with SSc.

Importantly, however, most studies were too small and the duration of observation too short, so no firm conclusions can be drawn as to whether an association between SSc and SBIs exists. In a recent systemic review 11 studies that examined SSc were analysed.³ The authors concluded that the evidence remains inconclusive about any association between SSc and SBIs, since studies were rarely adequately adjusted for potential confounders.

Occurrence of SSc beyond 75 years of age is rare and called late-onset SSc.⁹ The clinical course of late-onset SSc differs as compared with the clinical course in younger patients. Late-onset SSc patients more frequently present with limited cutaneous SSc (LcSSc), more often have anti-centromere antibodies (ACA) and pulmonary arterial hypertension and less often digital ulcers.⁹ Late-onset SSc is associated with progressive disease and higher mortality. We observed a patient with late-onset SSc and SBIs.

The aim of our study was to describe a case of late-onset SSc in a female with ruptured SBIs and to provide a review

© MacChain. All rights reserved.

of the literature concerning SBIs and SSc and in particular late-onset SSc.

METHODS

Selection of studies

We carried out a PubMed search of the English language literature from 1999 to 2016. The literature before 1999 (historical studies) was considered as having been thoroughly reviewed.^{6,10} In addition, we obtained the results of studies cited in meta-analyses^{3,57,11} and other reviews.^{2,10,12-15} Studies concerning SBIs and connective tissue diseases (CTDs) were selected if patients with SSc were evaluated as a separate entity.

Literature review

A review of the literature revealed six published studies, comprising four cohort studies, two case series and two case reports.^{2,14,16-21} The relevant patient characteristics of these studies and previously performed studies are summarised in *table 1*. The studies mainly included Caucasian females with LcSSc. The mean age of SSc onset ranged from 35 to 83 years (current case); however, age of onset was not reported in most studies. Only one case report included a case with late-onset SSc. Levy et al. reported a case of a 79-year-old female patient with SSc and ruptured SBIs.²

Concerning the association of SSc and SBIs, two studies calculated relative risks, adjusted for age. Both studies performed a nested case-control study within a large cohort of females who underwent plastic surgery. Kjoller et al. performed a case-control study within a large Danish cohort and did not find an association between CTDs and SBIs, nor between SSc and SBIs (RR 3.6, 95% CI 0.3-49.7).¹⁷ Englert et al. also did not find an association between SSc and SBIs (RR 1.5, 95% CI 0.09-23.96).¹⁶ However, due to small sample sizes, the confidence intervals are large.

The prevalence of ruptured SBIs was not mentioned in most studies. Only five studies reported whether the SBIs were ruptured,^{2,13,18,22,23} and rupturing of the SBIs occurred with a prevalence of 9-50% in SSc patients with SBIs. No studies are available concerning the follow-up of SSc patients after removal of the ruptured SBIs. The time between implantation and development of SSc was mentioned in six studies.^{2,4,19,22,24,25} Mean time since implant in patients with SSc ranged from 4 months to 12.8 (SD 8.9) years.

CASE PRESENTATION

In 2010, a 83-year-old female was referred to the gastroenterologist with abdominal complaints and disturbed **Figure 1.** New onset sclerodactyly and telangiectasia on the hands of an 83-year-old female

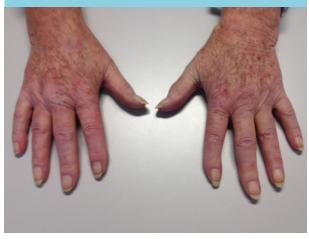

Figure 2. New onset microstomia in an 83-year-old female

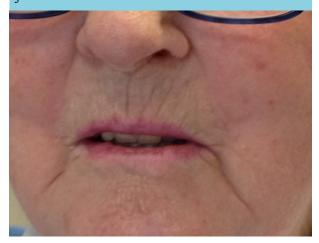

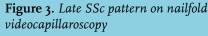

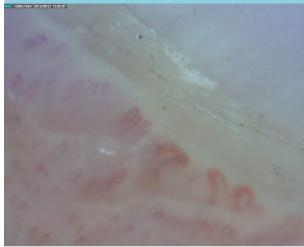

The Netherlands Journal of Medicine

Study	Year	Country	Study design	Outcome	Systemic sclerosis					Silicone breast implants				RR (95% CI)
					No. of patients		Age onset mean (SD)		ANA N (%)	No. of patients	Age implant mean (SD)	Ruptured N (%)	Time since implant mean (SD)	of SSc
McLaughlin	1994	Denmark	Cohort study	Medical records	2	Unknown	Unknown	Unknown	Unknown	2	Unknown	Unknown	7.5 (4.9) years	27.7 (3.1-99.8)
Claman	1994	USA	Case- control	Self- reported	6	Unknown	49·9 (10.7)*	3 (50)	4 (67)	6	unknown	Unknown	15.3 (4.3) years*	NA
Burns	1996	USA	Case- control	Medical records	274	228 (83.2)	49.9	Unknown	Unknown	2	Unknown	1 (50)	6.5 (7.7) years	1.30 (0.27-6.23)
Englert	1996	Australia	Case- control	Medical records	556	Unknown	47.3 (9.5)	3 (100)	Unknown	3	41.3 (10.2)	Unknown	6 (3.6) years	1.00 (0.16-6.16)
Hennekens	1996	USA	Cohort study	Self- reported	324	Unknown	Unknown†	Unknown	Unknown	IO	Unknown†	Unknown	Unknown	1.84 (0.98-3.46)
Hochberg	1996	USA	Case- control	Clinical diagnosis	837	757 (90.4)	55.3 (12.9)	Unknown	Unknown	II	Unknown†	1 (9)	Unknown	1.08 (0.53-2.17) ⁵
Englert	2001	Australia	Cohort study	classifica- tion criteria	2	Unknown	Unknown	Unknown	Unknown	2	Unknown	Unknown	Unknown	1.50 (0.09- 23.96)
Brown	2001	USA	Cohort study	Self- reported	6	Unknown	Unknown	Unknown	Unknown	6	Unknown	3 (50)	Unknown	NA
Kjoller	2001	Denmark	Cohort study	Medical records	6	Unknown	Unknown	Unknown	Unknown	6	Unknown	Unknown	Unknown	3.6 (0.3-49.7)
Levy	2009	Israel	Case series	Clinical diagnosis	4	4 (100)	57.5 (17.2)	3 (75)	4 (100)	4	44.8 (10)	I (25)	12.8 (8.9) years	NA
Maijers	2013	NL	Cohort study	Self- reported	I	Unknown	Unknown	Unknown	Unknown	I	Unknown	Unknown	Unknown	NA
Tervaert	2013	NL	Case series	Classifica- tion criteria	I	1 (100)	60	0 (0); DcSSc 1 (100)	1 (100)	I	Unknown	Unknown	Unknown	NA
Aranji	2014		Case report	Clinical diagnosis	I	Unknown	47	0 (0)	1 (100)	I	Unknown	I (IOO)	Unknown	NA
Psarras	2014	Greece	Case report	Classifica- tion criteria	I	Unknown	35	I (IOO)	0 (0)	I	35	Unknown	4 months	NA
Colaris	2016	NL	Cohort study	Unknown	2	Unknown	Unknown	Unknown	Unknown	2	Unknown	Unknown	Unknown	NA
Meijs	2017	NL	Case report	Classifica- tion criteria	I	1 (100)	83	I (IOO)	1 (100)	I	40	I (IOO)	43 years	NA

Table 1 Studies concerning SSc and runtured silicone breast implants with respect to the age of onset

No = number; LcSSc = limited cutaneous SSc; ANA = antinuclear antibodies; ACA = anticentromere antibodies; Anti-Scl-70 = anti-topoisomerase; RR = relative risk; SSc = systemic sclerosis; NL = the Netherlands; NA = not applicable. * Mean of 11 women including 5 cases with SSc ⁷ Adjusted for age, race and date of birth ⁶ Adjusted for socioeconomic status, age, ethnicity ¹ Not negrible to calculate

[†] Not possible to calculate
[‡] Adjusted for age
[§] Adjusted for age, race and geographic site

defecation. Endoscopic examination did not show any abnormalities, but the gastroenterologist noticed typical clinical features of SSc and referred the patient to one of us [K.H.]. During clinical evaluation it was noticed that she had Raynaud's phenomenon, which had been present since 2006, telangiectasia, puffy fingers, sclerodactyly (*figure 1*), scleroderma of the face, microstomia (*figure 2*) and arthralgia. Antinuclear antibody (fine speckled pattern) and anti-ENA were positive, while auto-antibodies against SS-A (anti-RO60), ACA and anti-Scl-70 (anti-topoisomerase) were negative. Sicca complaints were absent, but she used eye drops twice a day because of a previous cornea transplantation as indicated for bilateral corneal degeneration based on Fuchs endothelial corneal dystrophy.

The diagnosis LcSSc was made based on Raynaud's phenomenon, limited skin involvement, positive auto-antibodies, and a late SSc pattern on nailfold videocapillaroscopy (NVC) (*figure 3*). Furthermore, she fulfilled the ACR/EULAR criteria²⁶ based on the presence of sclerodactyly (score 4), telangiectasia (score 2), abnormal NVC pattern (score 2) and Raynaud's phenomenon (score 3).

Treatment with nonsteroidal anti-inflammatory drugs and low-dose prednisone was started.

In 2012, during a regular visit to the hospital, the patient said that she had followed a discussion on national television about SBIs and a possible association with SSc. She wondered if in her case an association could be present since she had had SBIs implanted at the age of 40 for cosmetic reasons. A mammography was performed and showed a ruptured SBI on the left side, whereas the SBI on the right side was still intact. Both SBIs were removed by a plastic surgeon. Afterwards regular follow-up was continued by her referring and treating internist.

Three years after ablation of the SBIs, the patient was doing very well, with stable disease and no cardiopulmonary involvement. In January 2016, however, she died due to old age at 89 years; an autopsy was not performed.

DISCUSSION

We describe a patient with late-onset SSc and ruptured SBI. A literature search was performed concerning age of onset of SSc and time since implant in patients with SSc and SBIs (*table 1*).

Based on case reports a causal relation between the occurrence of SSc and SBIs is suspected. A causal relation between either polyarthritis or lupus and silicone implants has been suggested in animal models.^{27,28} However, such studies are lacking for SSc. Furthermore, cohort studies on this topic could not demonstrate a significant association.^{16,17} Also meta-analyses did not demonstrate

a significant association.^{3,6-8,11} The role of ruptured SBIs could not, however, be established in these meta-analyses since the individual studies did not provide adequate data on rupture or leakage of implants.⁶ Furthermore, critical remarks can be made on the quality of these studies, e.g., the lack of quality and power to demonstrate an association. In addition, most studies used the number of self-reported SSc as outcome parameter, without using any classification criteria. In our case, the diagnosis of SSc was clinically confirmed and the patient fulfilled the ACR/ EULAR 2013 criteria.²⁶

Importantly, we have additionally collected data from all SSc patients included in the Leiden Systemic Sclerosis Cohort, which is a prospective cohort study in patients with SSc who participate in an annual two-day multidisciplinary healthcare program aiming to structure screening for organ involvement and to provide multidisciplinary care for patients with SSc.29 Patients were included if they had a diagnosis of SSc according to either the American Rheumatism Association,3° the LeRoy criteria,31 or the ACR/EULAR 2013 classification criteria.²⁶ Between April 2009 and January 2014, 278 females were referred, including nine with SBIs, mean age 57 (ranged 22-69) years. In eight patients the SBIs were placed before the development of SSc; the time since SBIs and development was a mean of 16 (ranged 1-40) years. We consider a prevalence of 3% (8 out of 278 female patients) as a high frequency.

Rupture is a well-known complication of SBIs. It is known that the risk of implant rupture increases with implant age.³² Whereas in the past about 50% of SBIs were ruptured after a mean follow-up of 10 years,³³ in 2002 about 15% of the modern implants rupture between the third and tenth year after implantation.³⁴ The prevalence of rupture among the controversial Poly Implant Prothèse, however, was higher than that of other SBIs suggesting that SBI products are not completely comparable.³⁵ The data reported on age of SSc onset in relation to time since implantation and possible rupturing of SBIs are incomplete. This could be important since rupture increases silicone exposure to the body. Leakage of silicones i.e. so-called 'bleeding' through intact implants, however, also occurs and may also result in the development in symptomatic disease.³⁶

Several case reports describing SBI rupture from compression during a mammogram have been described.³³⁻³⁵⁻³⁷⁻⁴⁴ Brown et al. collected data on adverse events reported to the Food and Drug Administration (FDA) concerning mammography and found 41 cases that experienced rupture during mammography.³³ It is likely that in women who had intracapsular ruptures before their mammogram, compression during mammography results in breaking of the fibrous capsule around the implant. Therefore, if a rupture is expected, magnetic resonance imaging seems to be the most accurate method for identification of the SBI rupture.¹² Also the FDA advises follow-up MRIs in patients with SBIs. Our patient did very well after removal of the SBIs. Her disease did not progress and the patient felt well.

Few reports are available concerning the follow-up of SSc patients after removal of SBIs.⁴⁵ In a recent review, it was found that removal of SBIs in symptomatic patients resulted in an improvement of 76% (457 of 603 patients).⁴⁶ In patients with SBIs and autoimmune diseases, however, improvement occurred in only 16% of the patients. Therefore, it is still unknown if replacement or removal of ruptured SBIs leads to a better health status in patients with SSc.¹⁵ The current advice is to remove damaged SBIs, regardless of whether a leakage or rupture is present.⁴⁶ However, more studies on this subject are needed.

In summary, ruptured SBIs are reported in a low number of published SSc cases. It is still unclear whether an association between SSc and ruptured SBIs is present since epidemiological studies are inconclusive. Here, we present a case of a patient with late-onset SSc and ruptured SBIs. The advanced age of our patient and the absence of disease progression after removal of the SBIs raised the suspicion of a possible association. More research is warranted to clarify the putative relation between SBIs and late-onset SSc and the follow-up of the disease status within SSc females after removal of ruptured SBIs.

A C K N O W L E D G E M E N T S

We would like to thank our colleague M.D. van Haastert, gastroenterologist, in the Martini Hospital Groningen, the Netherlands, for referral of the patient.

DISCLOSURES

Jessica Meijs was supported by an unrestricted educational grant of Actelion Pharmaceuticals Nederland BV (Woerden, the Netherlands).

REFERENCES

- 1. Nietert PJ, Silver RM. Systemic sclerosis: environmental and occupational risk factors. Curr Opin Rheumatol. 2000;12:520-6.
- Levy Y, Rotman-Pikielny P, Ehrenfeld M, Shoenfeld Y. Silicone breast implantation-induced scleroderma: description of four patients and a critical review of the literature. Lupus. 2009;18:1226-32.
- Balk EM, Earley A, Avendano EA, Raman G. Long-Term Health Outcomes in Women With Silicone Gel Breast Implants: A Systematic Review. Ann Intern Med. 20162;164:164-75.
- Hennekens CH, Lee IM, Cook NR, et al. Self-reported breast implants and connective-tissue diseases in female health professionals. A retrospective cohort study. JAMA. 1996;275:616-21.
- McLaughlin JK, Fraumeni JF, Jr., Olsen J, Mellemkjaer L. Re: Breast implants, cancer, and systemic sclerosis. J Natl Cancer Inst. 1994;86:1424.

- Hochberg MC, Perlmutter DL. The association of augmentation mammoplasty with connective tissue disease, including systematic sclerosis (scleroderma): a meta-analysis. Curr Top Microbiol Immunol. 1996;210:411-7.
- Janowsky EC, Kupper LL, Hulka BS. Meta-analyses of the relation between silicone breast implants and the risk of connective-tissue diseases. N Engl J Med. 2000;342:781-90.
- Perkins LL, Clark BD, Klein PJ, Cook RR. A meta-analysis of breast implants and connective tissue disease. Ann Plast Surg. 1995;35:561-70.
- Hugle T, Schuetz P, Daikeler T, et al. Late-onset systemic sclerosis--a systematic survey of the EULAR scleroderma trials and research group database. Rheumatology (Oxford). 2011;50:161-5.
- Holmich LR, Lipworth L, McLaughlin JK, Friis S. Breast implant rupture and connective tissue disease: a review of the literature. Plast Reconstr Surg. 2007;120:62S-9S.
- Whorton D, Wong O. Scleroderma and silicone breast implants. West J Med. 1997;167:159-65.
- Di Benedetto G, Cecchini S, Grassetti L, et al. Comparative study of breast implant rupture using mammography, sonography, and magnetic resonance imaging: correlation with surgical findings. Breast J. 2008;14:532-7.
- Lipworth L, Tarone RE, McLaughlin JK. Silicone breast implants and connective tissue disease: an updated review of the epidemiologic evidence. Ann Plast Surg. 2004;52:598-601.
- Al Aranji G, White D, Solanki K. Scleroderma renal crisis following silicone breast implant rupture: a case report and review of the literature. Clin Exp Rheumatol. 2014;32:262-6.
- Lidar M, Agmon-Levin N, Langevitz P, Shoenfeld Y. Silicone and scleroderma revisited. Lupus. 2012;21:121-7.
- Englert H, Joyner E, McGill N, et al. Women's health after plastic surgery. Intern Med J. 2001;31:77-89.
- Kjoller K, Friis S, Mellemkjaer L, et al. Connective tissue disease and other rheumatic conditions following cosmetic breast implantation in Denmark. Arch Intern Med. 2001; 9;161:973-9.
- Lipworth L, Holmich LR, McLaughlin JK. Silicone breast implants and connective tissue disease: no association. Semin Immunopathol. 2011;33:287-94.
- Brown SL, Pennello G, Berg WA, Soo MS, Middleton MS. Silicone gel breast implant rupture, extracapsular silicone, and health status in a population of women. J Rheumatol. 2001;28:996-1003.
- Psarras A, Gkougkourelas I, Tselios K, Sarantopoulos A, Boura P. Systemic sclerosis and silicone breast implant: a case report and review of the literature. Case Rep Rheumatol. 2014;2014:809629.
- Maijers MC, de Blok CJ, Niessen FB, et al. Women with silicone breast implants and unexplained systemic symptoms: a descriptive cohort study. Neth J Med. 2013;71:534-40.
- 22. Burns CJ, Laing TJ, Gillespie BW, et al. The epidemiology of scleroderma among women: assessment of risk from exposure to silicone and silica. J Rheumatol. 1996;23:1904-11.
- Hochberg MC, Perlmutter DL, Medsger TA, Jr., et al. Lack of association between augmentation mammoplasty and systemic sclerosis (scleroderma). Arthritis Rheum. 1996; 39:1125-31.
- 24. Claman HN, Robertson AD. Antinuclear antibodies and breast implants. West J Med. 1994;160:225-8.
- Englert H, Morris D, March L. Scleroderma and silicone gel breast prostheses--the Sydney study revisited. Aust N Z J Med. 1996;26:349-55.
- 26. Van den Hoogen F, Khanna D, Fransen J, et al. 2013 classification criteria for systemic sclerosis: an American college of rheumatology/European league against rheumatism collaborative initiative. Ann Rheum Dis. 2013;72:1747-55.
- 27. Schaefer CJ, Wooley PH. The influence of silicone implantation on murine lupus in MRL lpr/lpr mice. J Rheumatol. 1999;26:2215-21.
- Schaefer CJ, Lawrence WD, Wooley PH. Influence of long term silicone implantation on type II collagen induced arthritis in mice. Ann Rheum Dis. 1999;58:503-9.
- Meijs J, Schouffoer AA, Ajmone MN, et al. A prediction model for progressive disease in systemic sclerosis. RMD Open. 2015;1:e000113.
- 30. Preliminary criteria for the classification of systemic sclerosis (scleroderma). Subcommittee for scleroderma criteria of the American

Rheumatism Association Diagnostic and Therapeutic Criteria Committee. Arthritis Rheum. 1980;23:581-90.

- Leroy EC, Medsger TA, Jr. Criteria for the classification of early systemic sclerosis. J Rheumatol. 2001;28:1573-6.
- 32. Holmich LR, Friis S, Fryzek JP, et al. Incidence of silicone breast implant rupture. Arch Surg. 2003;138:801-6.
- Brown SL, Todd JF, Luu HM. Breast implant adverse events during mammography: reports to the Food and Drug Administration. J Womens Health (Larchmt). 2004;13:371-8.
- Kjoller K, Holmich LR, Jacobsen PH, et al. Epidemiological investigation of local complications after cosmetic breast implant surgery in Denmark. Ann Plast Surg. 2002;48:229-37.
- Maijers MC, Niessen FB. Prevalence of rupture in poly implant Prothese silicone breast implants, recalled from the European market in 2010. Plast Reconstr Surg. 2012;129:1372-8.
- Cohen Tervaert JW, Kappel RM. Silicone implant incompatibility syndrome (SIIS): a frequent cause of ASIA (Shoenfeld's syndrome). Immunol Res. 2013;56:293-8.
- 37. James NJ. Mammography as a cause of firmness after augmentation mammaplasty. Plast Reconstr Surg. 1989;83:577.
- Andersen B, Hawtof D, Alani H, Kapetansky D. The diagnosis of ruptured breast implants. Plast Reconstr Surg. 1989;84:903-7.

- Hawes DR. Collapse of a breast implant after mammography. AJR Am J Roentgenol. 1990;154:1345-6.
- 40. Renfrew DL, Franken EA, Jr., Berbaum KS, Weigelt FH, Abu-Yousef MM. Error in radiology: classification and lessons in 182 cases presented at a problem case conference. Radiology. 1992;183:145-50.
- De Camara DL, Sheridan JM, Kammer BA. Rupture and aging of silicone gel breast implants. Plast Reconstr Surg. 1993;91:828-34.
- Pickford MA, Webster MH. Implant rupture by mammography. Br J Plast Surg. 1994;47:512.
- Beraka GJ. Rupture of implants following mammography. Plast Reconstr Surg. 1995;95:936-7.
- 44. Pay AD, Kenealy J. Breast implant rupture following contralateral mammography. Plast Reconstr Surg. 1997;99:1734-5.
- 45. Cohen Tervaert JW, Colaris MJ, Van der Hulst RR. Silicone breast implants and autoimmune rheumatic diseases: myth or reality. Curr Opin Rheumatol. 2017 Apr 4. doi: 10.1097/BOR.000000000000391. [Epub ahead of print]
- 46. De Boer M, Colaris M, Van der Hulst R, Cohen Tervaert JW. Is explantation of silicone breast implants useful in patients with complaints? Immunol Res. 2017;65:25-36.