## Air is everywhere

## A.C. Westgeest<sup>1</sup>, T. van Wesemael<sup>1</sup>, M. Groenendijk<sup>2</sup>

Departments of <sup>1</sup>Internal Medicine, <sup>2</sup>Intensive Care Unit, Alrijne Hopital, Leiderdorp, the Netherlands, \*corresponding author: email: annettewestgeest@gmail.com

## CASE REPORT

A 71-year-old female presented to the emergency department with bloody diarrhoea and lower abdominal pain. Her past medical history included a hysterectomy and hypertension for which she took bisoprolol and felodipine. She was a non-smoker and did not use any alcohol or illicit drugs. On examination she was in pain. Her vital signs included a temperature of 35.6 °C, blood pressure 149/91 (110) mmHg, pulse rate 75/min and respiration rate 28/min. Oxygen saturation on ambient air was 98%. Physical examination revealed tenderness over the lower abdomen with muscular rigidity. Rectal examination yielded bright red blood with no palpable masses.

The laboratory results showed elevated inflammation parameters (WBC 15.8 x 10<sup>9</sup>/l; CRP 350 mg/l), slightly elevated liver enzymes (ASAT 132 U/l; ALAT 158 U/l; AP 78 U/l; gGT 133 U/l; LDH 844 U/l) and an amylase of 1524 U/l. Arterial blood gas showed a metabolic acidosis with a lactate of 10 mmol/l. The differential diagnosis included pancreatitis, (ischaemic) colitis and perforated diverticulitis. A CT abdomen was subsequently performed.

## WHAT IS YOUR DIAGNOSIS?

See page 461 for the answer to this photo quiz.

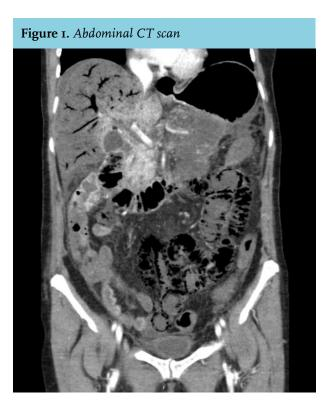

© Van Zuiden Communications B.V. All rights reserved.