REVIEW

Human metapneumovirus in haematopoietic stem cell transplantation recipients: a case series and review of the diagnostic and therapeutic approach

B.P.C. Hoppe¹*, E. de Jongh², A. Griffioen-Keijzer¹, J.M. Zijlstra-Baalbergen², E.P.F. IJzerman³, F. Baboe²

The first two authors contributed equally to this work

Departments of ¹Internal Medicine and ³Microbiology, Spaarne Hospital, Hoofddorp, the Netherlands, ²Department of Hematology, VU Medical Center, Amsterdam, the Netherlands, *corresponding author: tel.: +31 (0)6-17784192, fax: +31 (0)71-5266927, email: b.p.c.hoppe@lumc.nl

ABSTRACT

Human metapneumovirus (hMPV) is a paramyxovirus that causes respiratory tract infections ranging from mild upper airway infection to severe pneumonia. Patients with haematological disease, especially haematopoietic stem cell transplantation (HSCT) recipients, are more likely to develop more severe infections. We describe three cases of hMPV infection in HSCT patients. The most reliable diagnostic procedure for hMPV is multiplex ligation-dependent probe amplification (MLPA) on a nasopharyngeal swab. Sensitivity and specificity of MLPA to detect hMPV is high and time to diagnosis is short. A number of other respiratory pathogens can be tested in one test run. Treatment is mainly supportive and only a few antiviral agents are available for treating paramyxovirus infections. Ribavirin and immunoglobulins were reported to be effective in cases of HSCT patients with hMPV pneumonia but their efficacy has not been studied in randomised trials.

KEYWORDS

Infectious diseases, haematopoietic stem cell recipients, viral infection

INTRODUCTION

Human metapneumovirus (hMPV) is an enveloped, single-stranded RNA virus that was first detected in 2001.¹

However, according to serological studies the virus has already been circulating in humans for more than 50 years. It is a member of the Paramyxoviridae family, including respiratory syncytial virus (RSV) and parainfluenza virus. The virus contains eight genes, encoding nine proteins. Two of these proteins are the attachment protein G and the fusion protein F. There are four subtypes of hMPV: A1, A2, B1, B2, classified by the genotypes of the F and G proteins.2 Human MPV is distributed worldwide and thought to be transmitted by direct or close contact with contaminated secretions, such as saliva, droplets or large particle aerosols,3 with an incubation period estimated to be 4-6 days.⁴ Seroprevalence studies indicate that by the age of 5, most children have been infected with hMPV. In a retrospective study over a 25-year period, 20% of nasal-wash specimens from children with acute respiratory illness contained hMPV RNA.5 The mean age of infected children was 11.6 months. Human MPV appears second to RSV as a cause of lower respiratory tract infections in children.6 What seems less common is the attribution of hMPV to childhood upper airway infection (I to 5%) which is lower than that observed for influenza, parainfluenza, adenovirus and RSV. In adults hMPV associated respiratory disease is also found. Human MPV was detected in 3.4% of adult patients with respiratory tract illness and can occur in adults of all ages.7 Several outbreaks of hMPV infections related to healthcare facilities have been described.^{8,9} Possible vectors of infection in these outbreaks were residents, as well as asymptomatic shedding of the virus in non-residents. Outbreaks were followed up by molecular subtyping of

Table 1. Haematopoietic stem cell recipients infected with human metapneumovirus in VU Medical Center and Spaarne Hospital

-											
Age	Haemato- logic disease	Treat- ment	Date of hMPV diagnosis	ANC count at diagnosis	Diagno- sis with MLPA/ BAL	Pulmonary characteristics	ICU Admis- sion	ICU Indi- cation	Treatment	Status	Cause of death
57	ММ	Auto- logous SCT	24-2-2014	3.18x10(9)	MLPA	Bilateral consolidations	Yes	Decreased conscious- ness	No	Died (3-3- 2014)	Death of disease
62	AML	Induction therapy 1st cycle	7-3-2014	8.86x10(9)	BAL	Bilateral consolidations	Yes	Respira- tory insuf- ficiency	Ribavirin/ IVIG	Died (7-4- 2014)	Relapse of CVA
67	PCL	Alloge- neic SCT	4-2-2014	0.42x10(9)	BAL	Bilateral consolidations	Yes	Respira- tory insuf- ficiency	ribavirin/ IVIG	Alive	No
60	AML	Induction therapy 2nd cycle	26-2-2014	0.00x10(9)	MLPA	Bilateral consolidations	No	No ICU admission	No	Alive	No
65	ММ	Auto- logous SCT	11-3-2014	0.92x10(9)	MLPA	Interstitial pneumonia	No	No ICU admission	No	Alive	No
66	AML	Induction therapy 1st cycle	20-2-2014	0.01X10(9)	BAL	Pneumonia right lower lobe	No	No ICU admission	No	Died (17-4- 2014)	Relapse of leu- kaemia
62	AML	Autolo- gous SCT	27-2-2014	0.00x10(9)	MLPA	Pneumonia right lower lobe	No	No ICU admission	No	Alive	No
70	AML	induction therapy 2nd cycle	17-3-2014	0.00x10(9)	BAL	Bilateral c onsolidations	Yes	Respira- tory insuf- ficiency	Ribavirin/ IVIG	Died (02-04- 2014)	Lung bleed- ing
62	ALL	Con- solidation therapy	3-3-2014	3.77x10(9)	MLPA	Pneumonia middle lobe	No	No ICU admission	No	Alive	No
66	AML	Induction therapy 1st cycle	17-4-2014	0.01X10(9)	BAL	Bilateral con- solidations	Yes	Respira- tory insuf- ficiency	Ribavirin/ IVIG	Died (17-05- 2014)	Herpes encepha- litis
61	ММ	Poma- lidomide/ dexa- metha- sone	2-5-2014	2.84x10(9)	MLPA	Pneumonia right lower lobe	No	No ICU admission	No	Alive	No
76	AML	Poloki- nase phase II study	8-5-2014	0.04x10(9)	MLPA	Upper respiratory symptoms	No	No ICU admission	No	Alive	No
69	ММ	Auto- logous SCT	19-2-2014	0.00x 10(9)	MLPA	Pneumonia right lower lobe	Yes	Respira- tory insuf- ficiency	No	Died (13-03- 2014)	Multi- organ failure, sepsis

MM = multiple myeloma; AML = acute myeloid leukaemia; PCL = plasma cell leukaemia; ALL = acute lymphocytic leukaemia; SCT = stem cell transplantation; MLPA = multiplex ligation-dependent probe amplification; BAL = Bronchoalveolar lavage; IVIG = intravenous immunoglobulin.

the virus in the respiratory specimen. Multiple subtypes can circulate at the same time and in the same location. Repeated infections are common. The clinical symptoms of hMPV are similar to those of RSV and range from mild upper respiratory tract infection to severe pneumonia requiring mechanical ventilation,

depending on age and health status of the host. Patients with haematological diseases, especially haematopoietic stem cell transplantation (HSCT) recipients are likely to be at increased risk of infection with a prolonged clinical course and risk of respiratory failure.^{10,11} We describe our experience with three HSCT patients diagnosed with respiratory infection with hMPV. These three patients were part of a much larger group of patients diagnosed with hMPV infection in that same time frame in our hospital (*table 1*).

CASE 1

A 61-year-old male was diagnosed with acute myeloid leukaemia (monocytic, M5), with a good prognosis because of his NPM1 mutation status. He had no prior medical history, especially no respiratory conditions, and was a non-smoker. He was treated with two courses of induction chemotherapy and after the first cycle a complete remission was achieved. According to our national guidelines a third course of treatment was given, consisting of busulphan/ cyclophosphamide followed by autologous transplantation. Nine days after stem cell reinfusion, with an absolute neutrophil count of < 0.1 x 109/l, the patient developed fever and a dry cough. Lung auscultation revealed inspiratory crackles in the right lung and a chest X-ray showed signs of pneumonia in the right upper and lower lobe (figure 1). After performing sputum culture, blood cultures and a nasal swab for respiratory viral infections, treatment with the broad-spectrum antibiotic imipenem-cilastatin was started. The fever subsided but a non-productive cough persisted for over a week. After two days, multiplex ligation-dependent probe amplification (MLPA) of the throat showed a positive result for hMPV, while bacterial cultures of blood and sputum stayed negative. We decided not to start antiviral treatment because of the mild symptoms and signs of recovery. The clinical course was uneventful and the patient was discharged 17 days after stem cell reinfusion.

C A S E 2

A 67-year-old female, with a history of asthmatic bronchitis, was diagnosed with plasma cell leukaemia in May 2013. She received four cycles of bortezomib, cyclophosphamide and dexamethasone and consolidation treatment with an autologous stem cell transplantation after high-dose melphalan. In January 2014 she was admitted for an allogenic stem cell transplantation with a sibling donor because of a poor cytogenetic risk profile. The conditioning regimen consisted of fludarabine, cyclophosphamide and total body irradiation (2 Gy), with cyclosporine A during a 30-day period after transplantation. Four days after transplantation, with an absolute neutrophil count of 0.42×10^9 /l, the patient developed fever and dyspnoea. A computed tomography (CT) scan of the chest showed areas of alveolar consolidations, tree-in-bud and bilateral pleural effusion (figure 2). Under suspicion of bacterial pneumonia, imipenem-cilastatin was started. After three days, voriconazole was added because of persistent dyspnoea and fever. On day 8 after transplantation, her clinical condition worsened and the patient was transferred to the intensive care unit for respiratory support. Bronchial alveolar lavage was performed. MLPA showed a positive result for hMPV, other pathogens all tested negative. We started treatment with intravenous ribavirin with a loading dose of 30 mg/ kg followed by 16 mg/kg/day for four days and intravenous immunoglobulin 500 mg/kg for five days. One month after

Figure 1. Chest X ray showing signs of pneumonia in the right upper and lower lobe

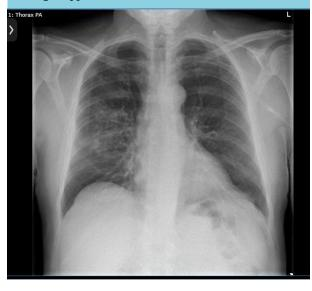

Figure 2. *CT* scan of the chest showing areas of alveolar consolidations, tree-in-bud and bilateral pleural effusion

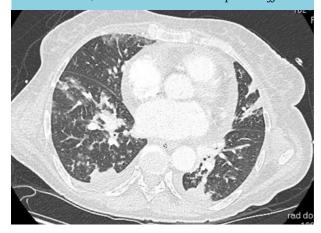

admission to the ICU she was successfully extubated and transferred to the haematology ward. Six months after the hMPV infection, she is recovering in a nursing facility, with up till now no signs of graft-versus-host disease or plasma cell leukaemia activity.

CASE 3

A 68-year-old man was diagnosed with progressive multiple myeloma. He received autologous stem cell transplantation in 2007 leading to complete remission. Further medical history included coronary artery disease. After six years of remission he developed progressive disease of his multiple myeloma for which he was treated with five cycles of velcade-dexamethasone followed by a second autologous stem cell transplantation after conditioning with high-dose melphalan. He developed fever, cold chills and non-productive cough the day before reinfusion of the stem cells, for which imipenemcilastatin was started. During stem cell reinfusion he developed an anaphylactic reaction, probably because of the dimethyl sulfoxide given with the cells, which was treated with clemastine and prednisolone. One day after stem cell transplantation he had progressive symptoms of non-productive cough, dyspnoea and fever. Lung auscultation revealed expiratory wheezing. Laboratory examination demonstrated an absolute neutrophil count of 0.1 x 109/l and chest X-ray showed a small infiltrate in the right upper lobe. Cultures of blood and sputum stayed negative. Because of persisting fever we added voriconazole empirically after three days. MLPA showed a positive result for hMPV, other respiratory pathogens all tested negative. Because of respiratory insufficiency the patient was admitted to the ICU. Intubation followed eight days after stem cell transplantation because of acute respiratory distress syndrome. A bronchial alveolar lavage was performed and hMPV still tested positive. No other pathogens could be demonstrated. Treatment was stopped on day 26 because of his progressive worsening condition and the patient died shortly afterwards.

IMMUNITY

The first line of defence in the lung is based on innate immune responses, activated upon recognition of a pathogen-associated molecular pattern by cell receptors on neutrophils, macrophages, natural killer cells and dendritic cells. These pathogen recognition receptors activate signalling pathways which leads to cytokine production and regulation of the inflammatory and immune responses in the infected host.¹⁰ The adaptive immune response (humoral and cellular) is the most important facet of protective immunity. Animal models have shown that passive transfer of antibodies protects from hMPV replication and have also demonstrated the essential role of T-lymphocytes in protection in hMPV infection. Recent observations indicate that CD8+ T cell response is impaired during hMPV infection.¹⁰ What is not clear is whether this defect is responsible for the commonly observed reinfections. Other studies suggest that repeated infections are likely due to waning immunity and limited cross-reactive antibodies.²

DIAGNOSIS

Patients with hMPV infection usually present with aspecific symptoms of a respiratory infection. The infection is associated with coughing, nasal congestion, dyspnoea, wheezing and fever. Older people (> 65 years) more frequently suffer from dyspnoea and wheezing than young people.^{13,14} More than 70% of virus infections occur in the winter months and over 80% of infections affect young children (< 5 years) or elderly patients. The virus can induce bronchitis, bronchiolitis and even pneumonitis. Pneumonitis is mainly seen in very young patients and patients with an immunosuppressive condition.¹⁴ In patients with haematological disease, stem cell recipients are at high risk to develop an infection. More than 40% of the stem cell recipients who develop hMPV infection also develop lower respiratory infection.¹⁵

Viral pneumonia is often not detected with conventional chest radiography. In patients with febrile neutropenia, 50% showed a pulmonary lesion on CT which was not detected with conventional radiography.¹⁶ Although different in type, viral infections have the same underlying pathogenic mechanism. Therefore, it is difficult to detect the type of viral agent with CT-based imaging. However, high-resolution CT of the chest is the technique with best discriminatory potential between different viral infections.¹⁶ In hMPV infections the most common findings are patchy areas of ground glass opacity, centrilobular nodules, bronchial wall thickening and multifocal areas of consolidation in a bilateral asymmetric distribution.¹⁶⁻¹⁹

Human MPV can be diagnosed most reliably by molecular techniques. In our laboratory, we use MLPA technology on nasopharyngeal swabs. MLPA uses a multiplex polymerase chain reaction method which can detect changes in the copy numbers of specific chromosomal regions of the virus.²⁰ The sensitivity and specificity of MLPA to detect hMPV is high, 100% and 96% respectively.^{21,22} Haematological patients can suffer from various respiratory pathogens because of their immunosuppressed

condition. With the technique of MLPA a number of respiratory pathogens including hMPV can be detected in one test run. The time to diagnosis is short for MLPA, as results can be available within six hours.²³

TREATMENT

Few antiviral agents are available for treating paramyxovirus infections in general and treatment of hMPV infection is still mainly supportive. Although the natural course of this viral infection is associated with full recovery within 1-3 weeks, immunocompromised patients may benefit from early intervention.²⁴

To date, experience has been gained from individual case reports and case series,25-27 with only ribavirin and immunoglobulins used in humans. Ribavirin inhibits RNA polymerase and demonstrated in vitro inhibition of tumour necrosis factor-alfa, interferon-gamma and interleukin-10.28 This suggests that ribavirin may influence and terminate T-cell immune-mediated damage caused by viral infections. Ribavirin can be administered intravenously, but aerosol therapy is also available. Aerosol ribavirin does have many disadvantages, because of its high cost and because it has direct teratogenic effects on healthcare workers. Especially healthcare providers who are pregnant or are attempting to become pregnant should avoid contact with patients receiving treatment with aerosolised ribavirin.²⁹ Ribavirin in combination with intravenous immunoglobulin was reported to be effective in treating hMPV pneumonia in immunocompromised patients,^{30,31} but no randomised controlled trials in humans have been performed. Immunoglobulins for therapeutic goals can be divided into specific and non-specific immunoglobulin and currently human monoclonal antibodies with biological activity against hMPV are under investigation in vitro and in vivo.32 These new antibodies could be administered as a preventive measure but are also promising for use after infection. More innovative treatments concern the use of fusion inhibitors and RNA interference treatment modalities. Fusion inhibitors target the first steps of the viral replication cycle and are currently under investigation because of possible prophylactic use, particularly in post-exposure treatment of contacts of infected individuals.33 RNA interference depends on the action of small non-coding endogenous micro RNAs or exogenous small interfering RNA, which inhibit the translation of the mRNA or induce their cleavage, respectively. Several of these small interference RNAs were tested in vitro, and showed strong inhibitory activity.34 Another approach in the prevention or treatment of infection with hMPV is vaccine modalities. This is a challenging field because of the difficulty to induce a strong and long-lasting immune response, especially

in immunocompromised individuals. Human MPV expresses the major surface glycoproteins F and H and immunisation strategies have been targeted against these surface proteins. Results of studies performed in rodent and non-human primate models look promising, with a variety of live-attenuated, virus vectored, inactivated virus and subunit vaccines.35 The primary strategy is to develop a live-attenuated virus for intranasal immunisation, generated by reverse genetics or recombinant proteins. The use of inactivated viruses for immunisation showed an enhanced immune response coupled to the absence of neutralising antibody production, which led to an increase in lung diseases in animal models. Research into inactivated vaccines for all paramyxoviruses has therefore been abandoned.36 Live attenuated vaccines also mimic natural infection, but have a considerably reduced ability to replicate, thus avoiding the development of disease.37

CONCLUSION

Human MPV is an important pathogen causing respiratory tract infections. Especially immunocompromised patients are at risk of developing severe respiratory complications, with considerable morbidity and mortality. Here we report three adult patients with hMPV infection after haematopoietic stem cell transplantation with a distinctly different disease course and outcome. While considerable progress has been made at the diagnostic level, proven treatment is still lacking. Ribavirin remains the only drug that has been used in humans to treat hMPV infection, but in the absence of randomised studies it is impossible to conclude with certainty on the efficacy of ribavirin. The development of a vaccine is desirable and ongoing studies are promising.

DISCLOSURES

The authors declare no conflict of interest. No funding or financial support was received.

REFERENCES

- Van den Hoogen BG, de Jong JC, Groen J, et al. An newly discovered human pneumovirus isolated from young children with respiratory tract disease. Nat Med. 2001;7:719-24.
- Wena SC, Williams JV. New Approaches for Immunization and Therapy against Human Metapneumovirus. Clin Vaccine Immunol. 2015;22:858-66.
- Kim S, Sung H, Im HJ, Hong SJ, Kim MN. Molecular epidemiological investigation of a nosocomial outbreak of human metapneumovirus infection in a pediatric hemato-oncology patient population. J Clin Microbiol. 2009;47:1221-24.

- Peiris JS, Tang WH, Chan KH, et al. Children with respiratory disease associated with metapneumovirus in Hong Kong. Emerg Infect Dis. 2003;9:628-33.
- Williams JV, Harris PA, Tollefson SJ, et al. Human metapneumovirus and lower respiratory tract disease in otherwise healthy infants and children. N Engl J Med. 2004;350:443-50.
- Van den Hoogen BG, Doornum GJJ, Fockens JC, et al. Prevalence and clinical symptoms of Human Metapneumovirus infection in hospitalized patients. J Infect Dis. 2003;188:1571-7.
- Kahn JS. Epidemiology of Human Metapneumovirus. Clin Microbiol Rev. 2006;19:546-57.
- Yang Z, Suzuki A. Watanabe O, et al. Outbreak of Human Metapneumovirus Infection in a Severe Motor-and-Intellectual Disabilities Ward in Japan. Jpn J Infect Dis. 2014;67:318-21.
- Hoellein A, Hecker J, Hoffmann D, et al. Serious outbreak of human metapneumovirus in patients with hematologic malignancies. Leuk Lymphoma. 2016;57:623-7.
- Huck B, Egger M, Bertz H, et al. Human metapneumovirus infection in a hematopoietic stem cell transplant recipient with relapsed multiple myeloma and rapidly progressing lung cancer. J Clin Microbiol. 2006;44:2300-3.
- Kamble RT, Bollard C, Demmler G, LaSala PR, Carrum G. Human metapneumovirus infection in a hematopoietic transplant recipient. Bone Marrow Transplant. 2007;40:699-700.
- Cheemarla NR, Guerrero-Plata A. Immune Response to Human Metapneumovirus Infection: What We Have Learned from the Mouse Model. Pathogens. 2015;4:682-96.
- Falsey AR, Erdman D, Anderson LJ, Walsh EE. Human metapneumovirus infections in young and elderly adults. J Infect Dis. 2003;187:785-90.
- 14. Boivin G, Abed Y, Pelletier G, et al. Virological features and clinical manifestations associated with human metapneumovirus: a new paramyxovirus responsible for acute respiratory tract infections in all age groups. J Infect Dis. 2002;186:1330-4.
- Williams JV, Martino R, Rabella N, et al. A prospective study comparing human metapneumovirus with other respiratory viruses in adults with hematologic malignancies and respiratory tract infections. J Infect Dis. 2005;192:1061-5.
- Franquet T. Imaging of pulmonary viral pneumonia. Radiology. 2011;260:18-39.
- Syha R, Beck R, Hetzel J, et al. Human metapneumovirus (HMPV) associated pulmonary infections in immunocompromised adults- initial CT findings, disease course and comparison to respiratory-syncytial-virus (RSV) induced pulmonary infections. Eur J Radiol. 2012;81:4173-8.
- Wong CK, Lai V, Wong YC. Comparison of initial high resolution computed tomography features in viral pneumonia between metapneumovirus infection and severe acute respiratory syndrome. Eur J Radiol. 2012;81:1083-7.
- Franquet T, Rodríguez S, Martino R, Salinas T, Giménez A, Hidalgo A. Human metapneumovirus in hematopoietic stem cell transplant recipients: high-resolution computed tomography findings. J Comput Assist Tomogr. 2005;29:223-7.
- Haas LEM, de Rijk NX, Thijsen SFT. Human metapneumovirus infections on the ICU: a report of three cases. Ann Intensive Care. 2012;2:30.

- 21. Panda S, Mohakud NK, Pena L, Kumar S. Human metapneumovirus: review of an important respiratory pathogen. Int J Infect Dis. 2014;25:45-52.
- Reijans M, Dingemans G, Klaasen CH, et al. RespiFinder: a new multiparameter test to differentially identify fifteen respiratory viruses. J Clin Microbiol. 2008;46:1232-40.
- 23. Berning L, Aberle SW, Simon B, et al. Evaluation of a multiplex ligationdependent probe amplification assay for the detection of respiratory pathogens in oncological patients. J Clin Virol. 2014;60:141-6.
- 24. Safdar A. Immune modulatory activity of ribavirin for serious human metapneumovirus disease: early i.v. therapy may improve outcomes in immunosuppressed SCT recipients. Bone Marrow Transplant. 2008;41:707-8.
- 25. Mori T, Nakamura Y, Kato J, et al. Oral ribavirin therapy for lower respiratory tract infection of respiratory syncytial virus complicating bronchiolitis obliterans after allogeneic hematopoietic stem cell transplantation. Int J Hematol. 2011;93:132-4.
- 26. Shima T, Yoshimoto G, Nonami A, et al. Successful treatment of parainfluenza virus 3 pneumoniae with oral ribavirin and methylprednisolone in a bone marrow transplant recipient. Int J Hematol. 2008;88:336-40.
- 27. Shahda S, Carlos WG, Kiel PJ, Khan BA, Hage CA. The human metapneumovirus: A case series and review of literature. Transplant Infect Dis. 2011;13:324-8.
- Sookoian S, Castaño G, Flichman D, Cello J. Effects of ribavirin on cytokine production of recall antigens and phytohemagglutininstimulated peripheral blood mononuclear cells. Ann Hepatol. 2004;3:104-7.
- 29. Ito S, Koren G. Exposure of pregnant women to ribavirin-contaminated air: risk assessment and recommendations. Pediatr Infect Dis J. 1993;12:2-5.
- Raza K, Ismailjee SB, Crespo M, et al. Successful outcome of human metapneumovirus pneumonia in a lung transplant recipient treated with intravenous ribavirin. J Heart Lung Transplant. 2007;26:862-4.
- Kamboj M, Gerbin M, Huang CK, et al. Clinical characterization of human metapneumovirus infection among patients with cancer. J Infect. 2008;57:464-71.
- 32. Williams JV, Chen Z, Cseke G, et al. A recombinant human monoclonal antibody to human metapneumovirus fusion protein that neutralizes virus in vitro and is effective therapeutically in vivo. J Virol. 2007;63:51-9.
- Deffrasnes C, Hamelin ME, Prince GA, Boivin G. Identification and evaluation of a highly effective fusion inhibitor for human metapneumovirus. Antimicrob Agents Chemother. 2005;52:279-87.
- Deffrasnes C, Cavanagh MH, Chanock RM, et al. Inhibition of human metapneumovirus replication by small interfering RNA. Antivir Ther. 2008;13:821-32.
- 35. Herfst S, Fouchier RA. Vaccination approaches to combat human metapneumovirus lower respiratory tract infections. J Clin Vir. 2008;41:49-52.
- Hamelin ME, Couture C, Sackett MK, Boivin G. Enhanced lung disease and th2 response following human metapneumovirus infection in mice immunized with the inactivated virus. J Gen Virol. 2007;88:3391-400.
- 37. Van den Hoogen BG, Herfst S, de Graaf M, et al. Experimental infection of macaques with human metapneumovirus induces transient protective immunity. J Gen Virol. 2007;88:1251-9.