## Severe hypertriglyceridaemia associated with the use of capecitabine

H.A. Polinder-Bos', E.E. Kok', A. van de Wiel', W. Spiering<sup>3</sup>, J.P.M. Wielders<sup>2</sup>, H.J. Bloemendal<sup>\*</sup>

Departments of <sup>1</sup>Internal Medicine, <sup>2</sup>Clinical Chemistry, Meander Medical Center, de Lichtenberg, Amersfoort, the Netherlands, <sup>3</sup>Department of Vascular Medicine, University Medical Center Utrecht, Utrecht, the Netherlands, \*corresponding author: tel.: +31 (0)33-8505050, fax: +31 (0)33-8502695, e-mail: hj.bloemendal@meandermc.nl

## Dear Editor.

Capecitabine is frequently used as adjuvant chemotherapy in colorectal cancer and in the treatment of advanced or metastatic breast, colorectal or gastric cancer.<sup>1,2</sup> The main adverse effects of capecitabine are palmar-plantar erythrodysthesia, diarrhoea and stomatitis.<sup>3</sup> Only a few cases of capecitabine-associated hypertriglyceridaemia have been documented.<sup>2-4</sup>

A 52-year-old man was treated with adjuvant capecitabine/ oxaliplatin (CAPOX) therapy after a laparoscopic rectum resection because of rectal carcinoma. Because of weight loss his dietician had advised a protein- and fat-enhanced diet a couple of months before. At the end of the third cycle of CAPOX severe dyslipidaemia with extremely high triglycerides levels was observed (138 mmol/l). The CAPOX cycle was discontinued, a low-fat diet was advised and gemfibrozil medication was started. After normalisation of the lipid spectrum, CAPOX was restarted in increasing dosages of capecitabine. After another cycle with a full dose of CAPOX, the patient developed hypertriglyceridaemia again (figure 1). Primary causes of hypertriglyceridaemia were excluded. Apolipoprotein B and HbA1c were in the normal range. The patient was not known to have a genetic disorder of lipid metabolism and lipoprotein lipase activity proved to be normal. A post-heparin lipolytic activity test was normal. Consequently an apolipoprotein C-II deficiency was not likely and we did not perform a immunoturbidimetric test. The apolipoprotein E genotype was E<sub>3</sub>/E<sub>3</sub> excluding familial dysbetalipoproteinaemia. All known causes of secondary hypertriglyceridaemia were excluded as well, except the high-fat diet which the patient had used. But a diet leading to these high levels of triglyceride is unlikely because increases after a high-fat meal seldom exceed 5 mmol/l in the absence of other factors.

Evaluating our case and previous case reports, <sup>2-4</sup> the most likely cause of the severe hypertriglyceridaemia is a side effect of capecitabine treatment. According to the Modified Naranjo Scale, a method for estimating the probability of

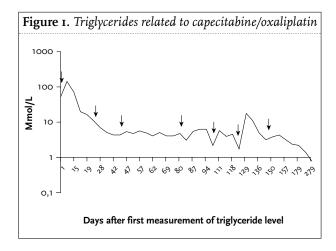

adverse drug reactions, this side effect should be scored as a definite adverse drug reaction of capecitabine.<sup>5</sup>

Lipid monitoring is not routinely performed in cancer patients receiving capecitabine. Since hypertriglyceridaemia is a serious side effect it should be considered to routinely perform a lipid spectrum in the treatment of patients with capecitabine-containing regimens.

## REFERENCES

- Stathopoulos GP, Koutantos J, Lazaki H, et al. Capecitabine (Xeloda) as monotherapy in advanced breast and colorectal cancer. Anticancer Res. 2007; 27:1653-6.
- Bar-Sela G, Haim N. Uncontrolled hypertriglyceridemia induced by Capecitabine. Cancer Chemother Pharmacol. 2009; 63:779-82.
- Koutras AK, Habeos IG, Vagenakis AG, et al. Capecitabine-induced hypertriglyceridemia. Anticancer Res. 2006;26:2249-514.
- Kurt M, Babaoglu MO, Yasar U et al. Capecitabine-induced severe hypertriglyceridemia. Ann Pharmacother. 2006;40:328-31.
- Naranjo CA, Busto U, Sellers EM, et al. A method for estimating the probability of adverse drug reactions. Clin Pharmacol Ther. 1981;30:239-45.