#### CASE REPORT

# An illustrated case of doxorubicin-induced radiation recall dermatitis and a review of the literature

R.L.M. Haas<sup>1\*</sup>, G. de Klerk<sup>2</sup>

<sup>1</sup>Department of Radiotherapy, Netherlands Cancer Institute/Antoni van Leeuwenhoek Hospital, Amsterdam, the Netherlands, <sup>2</sup>Department of Internal Medicine and Oncology, Kennemer Gasthuis, Haarlem, the Netherlands, \*corresponding author: tel.: +31 (0)20-51 22 125, fax: +31 (0)20-66 91 101, e-mail: r.haas@nki.nl

#### ABSTRACT

Radiation recall dermatitis (RRD) is a rare cutaneous reaction occurring within a previously irradiated field, precipitated by certain drugs. A case of RRD most likely induced by doxorubicin is presented and illustrated together with a review of the literature.

#### KEYWORDS

Recall dermatitis, radiotherapy, doxorubicin

## WHAT IS ALREADY KNOWN ABOUT THIS SUBJECT?

Radiation recall dermatitis (RRD) is defined as the appearance of skin reactions in previously irradiated skin after the administration of certain response-inducing drugs. The incidence of RRD is poorly documented but generally this condition is regarded as rare. The first published case, by D'Angio and colleagues in 1962, was triggered by dactinomycin. Some medications have been documented to be more commonly associated with RRD, such as doxorubicin, gemcitabine, and docetaxel. Here we present a case of RRD most likely induced by doxorubicin.

#### CASE REPORT

## Patient and tumour characteristics and radiotherapy regimen A 44-year-old female patient was treated for breast cancer.

She was not taking any medication or alcohol; she smoked to to 15 cigarettes daily. Her medical history revealed

episodes of eczema for many years for which she had frequently used topical corticosteroids. Slight atrophy of the skin as a result of this was predominantly seen on her hands, but not on her breast. The tumour was a 2.2 cm large grade III infiltrating ductal carcinoma, the receptors for oestrogen and progesterone were both positive, HER2/ neu was negative. Axillary dissection showed ten nodes, six of these were invaded by metastases. The axillary apex node was negative. An ultrasound of the liver, a chest X-ray and a bone scintigraphy were normal. Six weeks after breast-conserving surgery, she was irradiated to the left breast, axilla and internal mammary chain, with a boost to the lumpectomy area by a simultaneous integrated boost technique. An elective dose of 50.4 Gy in 28 once-daily fractions of 1.81 Gy was delivered by 6 MV photons without bolus material to the skin by intensity modulated radiotherapy (IMRT) treatment planning. The boost area received 28 fractions of 0.49 Gy by 8 MeV electrons with 0.5 cm bolus material (cumulative dose boost area: 64.4 Gy). She was checked weekly during irradiation and a grade I erythema developed in the 5th week, only to the skin of the axilla but not to the breast.

Exactly 14 days after completion of radiotherapy she started her adjuvant chemotherapy. At the start of chemotherapy, the slight erythema had completely resolved. For personal reasons she decided to photographically document her skin condition prospectively.

#### Chemotherapy

As adjuvant chemotherapy she received TAC in a three-weekly schedule; taxotere, doxorubicin and cyclophosphamide. A dose of 120 mg docetaxel (Taxotere®), 800 mg cyclophosphamide (Endoxan®) and 80 mg doxorubicin was administered.

#### **Epicrisis**

Two days after the administration of the first TAC course she started to experience a general malaise consisting of feeling cold and shaking. A severe pain developed in the irradiated area. On day 4 after administration of TAC chemotherapy, the irradiated skin started to show an erythema with a purplish aspect. A patchy superficial epidermiolysis developed in the affected skin designated as grade III.2 The pain subsided after five days, the skin reaction started to recover after 14 days. Since the indication of adjuvant chemotherapy was considered to be crucial,3 (adjuvant online), she was encouraged to continue without doxorubicin. On day 22 the second chemotherapy course was administered consisting of TC. The docetaxel dose remained 120 mg, but the cyclophosphamide was escalated to 975 mg. Neither the pain nor the skin reaction reoccurred. Subsequent courses could be administered without reappearance of the recall phenomena. The appearance of the skin over time is depicted in *figure* 1.

**Figure 1.** The evolution over time of the skin reaction with respect to the overall treatment time of radiotherapy and the first adjuvant chemotherapy

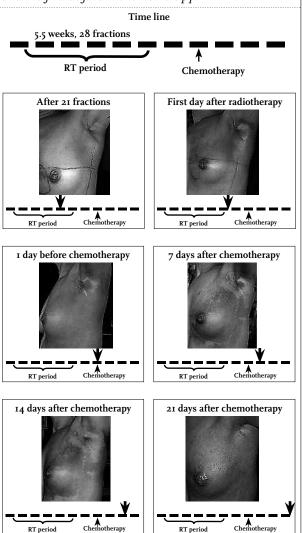

### DISCUSSION AND REVIEW OF THE LITERATURE

RRD (radiation recall dermatitis) involves the appearance of skin reactions in previously irradiated skin in response to the administration of several drugs, as described in *table 1*. Although the number of published cases is low, there is probably an underscoring of its true incidence. Furthermore, patients need to have had radiotherapy first and therefore this condition is only described in an oncological setting. The severity of the skin reaction is described by the Common Toxicity Criteria version 4.0.<sup>2</sup>

**Table 1.** Literature review on drugs probably involved in radiation recall dermatitis

Drug	References
Doxorubicin and pegylated liposomal doxorubicin	9, 15-18
Docetaxel	6, 19-27
Gemcitabine	20, 28-36
Paclitaxel	37, 38
Methotrexate	39, 40
Tamoxifen	41-44
Dactinomycin	I
Vinblastine	45
Carboplatin	30, 37
Dacarbazine	46
Cetuximab	47
Cyclophosphamide	48, 49
Capecitabine	50-52
Others	Bevacizumab <sup>53</sup> , Trastuzumab <sup>54</sup> , Pemetrexed <sup>55-57</sup> , Gatifloxacin <sup>58</sup> , Levofloxacin <sup>59</sup> , Lanreotide <sup>60</sup> , Gefitinib <sup>61</sup> , Arsenic trioxide <sup>62</sup> , Interferon alfa- 2b <sup>63</sup> , Oxaliplatin <sup>64,65</sup> , Idarubicin <sup>10</sup> , Simvastatin <sup>66</sup> , Bleomycin <sup>67</sup>

# TEMPORAL RELATIONSHIP BETWEEN USE OF DRUGS AND END OF RADIOTHERAPY

Camidge and Price<sup>4</sup> have further defined the clinical entity and have made a clear separation between radiosensitisation and RDD. They suggest designating any reaction occurring within seven days after administration of drugs as sensitisation and not as RRD. In our case the interval was 14 days and can, by this Camidge definition, therefore be called RDD. Although this interval of two weeks can be considered relatively short, much longer intervals have been described. To the best of our knowledge, the longest reported interval for RDD is seven years by Mayer *et al.*<sup>5</sup> Burdon *et al.* have reported a 15-year interval for adriamycin-induced stomatitis.<sup>6</sup>

#### **PATHOGENESIS**

Although the precise mechanism of action for RRD is not known, several mechanisms have been proposed including changes in vascularisation, DNA repair, radiation-impaired epithelial function of stem cells, increased stem cell sensitivity, and increased sensitivity to drugs.<sup>47</sup> None of these hypotheses have been proven. Furthermore, the recall phenomena are not only seen in the skin, but also on mucosa and other internal organs.<sup>8-11</sup>

#### RADIOTHERAPY CHARACTERISTICS

There is no relationship between the occurrence of RDD and the applied radiation dose. Therapeutic schedules well below 20 Gy have been described to elicit RDD as well.<sup>4</sup> It is a fact that the incidence of radiation-induced skin reactions in the case of breast-conserving therapy predominantly depends on breast volume, beam energy and the use of IMRT.<sup>12</sup> In the patient we have presented the breast was relatively small and she was treated by 6 MV photon IMRT. Based on these characteristics the anticipated chance of moist desquamation was low. Indeed during and in the first two weeks after radiotherapy skin reactions were very mild and desquamation did not occur. The severe adverse effects on the skin were only seen directly after the start of adjuvant chemotherapy. This makes the radiotherapy itself a very unlikely cause of her malaise.

#### DRUGS ASSOCIATED WITH RRD

Besides chemotherapeutic agents, many more drugs (such as antibiotics, monoclonal antibodies, biological response modifiers) are also able to elicit RRD, but few are administered in close temporal relation to radiotherapy.<sup>13</sup> Several drugs are enumerated in *table 1*.

#### THERAPEUTIC INTERVENTIONS

There are no proven interventions to relieve symptoms or to enhance recuperation. Once the RDD has occurred almost all reports advise to discontinue the triggering drug. However, a rechallenge does not always result in the occurrence the skin reactions.<sup>4</sup>

Care must be taken when studying the literature on this subject. There are many studies on how to reduce acute radiation skin reactions with creams, amifostine, N-acetylcysteine, etc.<sup>14</sup> But there are no studies on how to manage the skin that was intact after completion of radiotherapy and subsequently developed RDD. Caloglu *et al.* have produced an algorithm on how to

manage the recall phenomena. In case of 'severe' reactions they suggest prescribing systemic or topical steroids, nonsteroidal anti-inflammatory agents, and antihistamines. However, the available scoring system² subdivides RDD into the usual Grades I to V (there is no 'severe' in the CTC version 4.0) and there is no evidence for these agents.

In conclusion, this case report adds to the already existing knowledge that RRD is a rare though possibly underreported event. To the best of our knowledge, this is the first published case with a prospectively collected series of photographs on the evolution of skin reactions both during the radiotherapy course and the subsequent RDD occurrence and resolution.

#### REFERENCES

- D'Angio GJ. Clinical and biologic studies of actinomycin D roentgen irradiation. Am J Roentgenol. 1962;87:106-9.
- http://evs.nci.nih.gov/ftp1/CTCAE/CTCAE\_4.03\_2010-06-14\_QuickReference\_ 8.5x11.pdf.
- 3. http://www.adjuvantonline.com/index.jsp.
- Camidge R, Price A. Characterizing the phenomenon of radiation recall dermatitis. Radiother Oncol. 2001;59:237-45.
- Mayer EG, Poulter CA, Aristizabal SA. Complications of irradiation related to apparent drug potentiation by adriamycin. Int J Radiat Oncol Biol Phys. 1976;1:1179-88.
- Burdon J, Bell R, Sullivan J, Henderson M. Adriamycin-induced recall phenomenon 15 years after radiotherapy. J Am Med Assoc. 1978;239:1.
- Caloglu M, Yurut-Caloglu V, Cosar-Alas R, Saynak M, Karagol H, Uzal C. An ambiguous phenomenon of radiation and drugs: recall reactions. Onkologie. 2007;30: 209-14.
- Culp LR, Pou AM, Jones DV, Bayouth J, Sanguineti G. A case of radiation recall mucositis associated with docetaxel. Head Neck. 2004;26:197-200.
- Miura G, Matsumoto T, Tanaka N, Emoto T, Kawamura T, Matsunaga N. Two cases of radiation myositis probably induced by recall phenomenon. Nippon Igaku Hoshasen Gakkai Zasshi. 2003;63:420-2.
- Gabel C, Eifel PJ, Tornos C, Burke TW. Radiation recall reaction to idarubicin resulting in vaginal necrosis. Gynecol Oncol. 1995;57:266-9.
- Ma LD, Taylor GA, Wharam MD, Wiley JM. "Recall" pneumonitis: adriamycin potentiation of radiation pneumonitis in two children. Radiology. 1993;187:465-7.
- Pignol JP, Olivotto I, Rakovitch E, Gardner S, Sixel K, Beckham W, et al. A multicenter randomized trial of breast intensity-modulated radiation therapy to reduce acute radiation dermatitis. J Clin Oncol. 2008;26:2085-92.
- Kang SK. Images in clinical medicine. Radiation recall reaction after antimicrobial therapy. N Engl J Med. 2006;354:622.
- Demirel C, Kilciksiz S, Evirgen-Ayhan S, Gurgul S, Erdal N. The preventive effect of N-acetylcysteine on radiation-induced dermatitis in a rat model. J BUON. 2010;15:577-82.
- Gzell CE, Carroll SL, Suchowerska N, Beith J, Tan K, Scolyer RA. Radiation recall dermatitis after pre-sensitization with pegylated liposomal doxorubicin. Cancer Invest. 2009;27:397-401.
- Muggia FM. Radiation recall dermatitis induced by pegylated liposomal doxorubicin. Anticancer Drugs. 2004;15:35.
- 17. Jimeno A, Ciruelos EM, Castellano D, Caballero B, Rodriguez-Peralto JL, Cortés-Funes H. Radiation recall dermatitis induced by pegylated liposomal doxorubicin. Anticancer Drugs. 2003;14:575-6.

- Vegesna V, Withers HR, McBride WH, Holly FE. Adriamycin-induced recall of radiation pneumonitis and epilation in lung and hair follicles of mouse. Int J Radiat Oncol Biol Phys. 1992;23:977-81.
- Chen SS, Strauss JB, Shah AP, Rao RD, Bernard DA, Griem KL. Radiation recall reaction with docetaxel administration after accelerated partial breast irradiation with electronic brachytherapy. Brachytherapy. 2009;8:331-4.
- Hird AE, Wilson J, Symons S, Sinclair E, Davis M, Chow E. Radiation recall dermatitis: case report and review of the literature. Curr Oncol. 2008;15:53-62.
- Mizumoto M, Harada H, Asakura H, Zenda S, Fuji H, Murayama S, et al. Frequency and characteristics of docetaxel-induced radiation recall phenomenon. Int J Radiat Oncol Biol Phys. 2006;66:1187-91.
- Borgia F, Guarneri C, Guarneri F, Vaccaro M. Radiation recall dermatitis after docetaxel administration: absolute indication to replace the drug? Br J Dermatol. 2005;153:674-5.
- Kandemir EG, Karabudak O, Maydagli A. Docetaxel-induced radiation recall dermatitis. Swiss Med Wkly. 2005;135:34-5.
- 24. Piroth MD, Krempien R, Wannenmacher M, Zierhut D. Radiation recall dermatitis from docetaxel. Onkologie. 2002;25:438-40.
- Magné N, Benezery K, Otto J, Namer M, Lagrange JL. Radiation recall dermatitis after docetaxel and external beam radiotherapy. Report of two cases and review of the literature. Cancer Radiother. 2002;6:281-4.
- 26. Giesel BU, Kutz GG, Thiel HJ. Recall dermatitis caused by re-exposure to docetaxel following irradiation of the brain. Case report and review of the literature. Strahlenther Onkol. 2001;177:487-93.
- Camidge DR, Kunkler IH. Docetaxel-induced radiation recall dermatitis and successful rechallenge without recurrence. Clin Oncol (R Coll Radiol). 2000;12:272-3.
- 28. Schwarte S, Wagner K, Karstens JH, Bremer M. Radiation recall pneumonitis induced by gemcitabine. Strahlenther Onkol. 2007;183:215-7.
- 29. Squire S, Chan M, Feller E, Mega A, Gold R. An unusual case of gemcitabine-induced radiation recall. Am | Clin Oncol. 2006;29:636.
- Pinson PJ, Griep C, Sanders WH, Lelie B. [Myositis as a 'radiation-recall phenomenon' following palliative chemotherapy with carboplatingemcitabin for non-small-cell pulmonary carcinoma]. Ned Tijdschr Geneeskd. 2006;150:1891-4.
- Fakih MG. Gemcitabine-induced rectus abdominus radiation recall. JOP. 2006;7:306-10.
- Marisavljević D, Ristić B, Hajder J. Gemcitabine-induced radiation recall dermatitis in a patient with resistant Hodgkin lymphoma. Am J Hematol. 2005;80:91.
- Schwartz BM, Khuntia D, Kennedy AW, Markman M. Gemcitabine-induced radiation recall dermatitis following whole pelvic radiation therapy. Gynecol Oncol. 2003;91:421-2.
- Jeter MD, Jänne PA, Brooks S, Burstein HJ, Wen P, Fuchs CS, et al. Gemcitabine-induced radiation recall. Int J Radiat Oncol Biol Phys. 2002;53:394-400.
- 35. Bar-Sela G, Beny A, Bergman R, Kuten A. Gemcitabine-induced radiation recall dermatitis: case report. Tumori. 2001;87:428-30.
- 36. Fogarty G, Ball D, Rischin D. Radiation recall reaction following gemcitabine. Lung Cancer. 2001;33:299-302.
- 37. Kundak I, Oztop I, Soyturk M, Ozcan MA, Yilmaz U, Meydan N, et al. Paclitaxel-carboplatin induced radiation recall colitis. Tumori. 2004;90:256-8.
- Bokemeyer C, Lampe C, Heneka M, Schabet M, Bamberg M, Kanz L. Paclitaxel-induced adiation recall dermatitis. Ann Oncol. 19967:755-6.
- Camidge DR. Methotrexate-induced radiation recall. Am J Clin Oncol. 2001;24:211-3.
- Kharfan Dabaja MA, Morgensztern D, Markoe AM, Bartlett-Pandite L. Radiation recall dermatitis induced by methotrexate in a patient with Hodgkin's disease. Am J Clin Oncol. 2000;23:531-3.
- Kundranda MN, Daw HA. Tamoxifen-induced radiation recall dermatitis. Am J Clin Oncol. 2006;29:637-8.
- Singer EA, Warren RD, Pennanen MF, Collins BT, Hayes DF. Tamoxifen-induced radiation recall dermatitis. Breast J. 2004;10:170-1.

- Boström A, Sjölin-Forsberg G, Wilking N, Bergh J. Radiation recall, another call with tamoxifen. Acta Oncol. 1999;38:955-9.
- 44. Parry BR. Radiation recall induced by tamoxifen. Lancet. 1992;340: 49.
- Nemechek PM, Corder MC. Radiation recall associated with vinblastine in a patient treated for Kaposi sarcoma related to acquired immune deficiency syndrome. Cancer. 1992;70:1605-6.
- 46. Kennedy RD, McAleer JJ. Radiation recall dermatitis in a patient treated with dacarbazine. Clin Oncol. 2001;13:470-2.
- Law AB, Junor EJ. Chemotherapy-induced recall of cetuximab and radiation skin reaction. Clin Oncol. 2009;21:77-8.
- Mievis C, Jansen N, Schleich F, Gennigens C, Rorive A, Jérusalem G, et al. Radiation recall dermatitis after oral cyclophosphamide. Rev Med Liege. 2009;64:179-81.
- 49. Borroni G, Vassallo C, Brazzelli V, Martinoli S, Ardigò M, Alessandrino PE, et al. Radiation recall dermatitis, panniculitis, and myositis following cyclophosphamide therapy: histopathologic findings of a patient affected by multiple myeloma. Am J Dermatopathol. 2004;26:213-6.
- Ghosal N, Misra V. A Case of capecitabine-induced hyperpigmentation and radiation recall phenomenon. Clin Oncol. 2009;21(8):632.
- Saif MW, Black G, Johnson M, Russo S, Diasio R. Radiation recall phenomenon secondary to capecitabine: possible role of thymidine phosphorylase. Cancer Chemother Pharmacol. 2006;58:771-5.
- Ortmann E, Hohenberg G. Treatment side effects. Case 1. Radiation recall phenomenon after administration of capecitabine. J Clin Oncol. 2002;20:3029-30.
- Saif MW, Ramos J, Knisely J. Radiation recall phenomenon secondary to bevacizumab in a patient with pancreatic cancer. JOP. 2008;9:744-7.
- Shrimali RK, McPhail NJ, Correa PD, Fraser J, Rizwanullah M. Trastuzumab-induced Radiation Recall Dermatitis – First Reported Case. Clin Oncol. 2009;21(8):634-5.
- Khanfir K, Anchisi S. Pemetrexed-associated radiation recall dermatitis. Acta Oncol. 2008;47:1607-8.
- Barlési F, Tummino C, Tasei AM, Astoul P. Unsuccessful rechallenge with pemetrexed after a previous radiation recall dermatitis. Lung Cancer. 2006;54:423-5.
- Hureaux J, Le Guen Y, Tuchais C, Savary L, Urban T. Radiation recall dermatitis with pemetrexed. Lung Cancer. 2005;50:255-8.
- Jain S, Agarwal J, Laskar S, Gupta T, Shrivastava S. Radiation recall dermatitis with gatifloxacin: a review of literature. J Med Imaging Radiat Oncol. 2008;52:191-3.
- Cho S, Breedlove JJ, Gunning ST. Radiation recall reaction induced by levofloxacin. J Drugs Dermatol. 2008;7:64-7.
- Bauzá A, Del Pozo LJ, Escalas J, Mestre F. Radiation recall dermatitis in a patient affected with pheochromocytoma after treatment with lanreotide. Br J Dermatol. 2007;157:1061-3.
- Miya T, Ono Y, Tanaka H, Koshiishi Y, Goya T. Radiation recall pneumonitis induced by Gefitinib (Iressa): a case report. Nihon Kokyuki Gakkai Zasshi. 2003;41:565-8.
- 62. Keung YK, Lyerly ES, Powell BL. Radiation recall phenomenon associated with arsenic trioxide. Leukemia. 2003;17:1417-8.
- 63. Thomas R, Stea B. Radiation recall dermatitis from high-dose interferon alfa-2b. J Clin Oncol. 2002;20:355-7.
- 64. Camidge R. Oxaliplatin-induced radiation recall: timing not a problem. Clin Oncol. 2001;13:236.
- 65. Chan RT, Au GK, Ho JW, Chu KW. Radiation recall with oxaliplatin: report of a case and a review of the literature. Clin Oncol. 2001;13:55-7.
- 66. Abadir R, Liebmann J. Radiation reaction recall following simvastatin therapy: a new observation. Clin Oncol. 1995;7:325-6.
- Stelzer KJ, Griffin TW, Koh WJ. Radiation recall skin toxicity with bleomycin in a patient with Kaposi sarcoma related to acquired immune deficiency syndrome. Cancer. 1993;71:1322-5.