A patient with redness and swelling of his foot: rheumatoid arthritis?

S.M.C. Langemeijer*, M. van Deuren

Department of Internal Medicine, Radboud University Nijmegen Medical Centre, the Netherlands, *corresponding author: tel.: +31 (0)24-361 47 62, fax: +31 (0)24-354 20 80, e-mail: s.langemeijer@hemat.umcn.nl

CASE REPORT

A 65-year-old man complained of swelling and pain of his left foot since one day (figure 1). He had a history of rheumatoid arthritis, for which he was taking azathioprine and oral corticosteroids. He had not experienced symptoms in this foot before, neither had he received local corticosteroid therapy. At the time of presentation he did not complain of pain in the other joints. Physical examination of all joints was normal. However, on the dorsum of the left foot there was localised redness of the skin with a palpable fluctuating mass. Ultrasound examination showed signs of tenosynovitis or peritendinitis, without signs of arthritis. Needle aspiration of the palpable mass revealed a red-yellow substance. Microscopic examination of the aspirated fluid is shown in figure 2.

Figure 1. Left foot of the patient showing localised swelling and redness caused by the tenosynovitis or peritendinitis

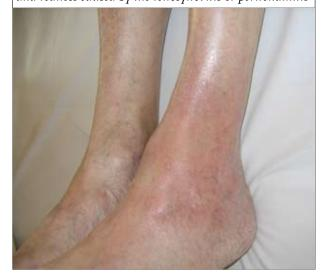

WHAT IS YOUR DIAGNOSIS?

See page 293 for the answer to this photo quiz.

Figure 2. Microscopy of fluid obtained by fine needle aspiration (250x)





© 2009 Van Zuiden Communications B.V. All rights reserved.

ANSWER TO PHOTO QUIZ (PAGE 290)

A PATIENT WITH REDNESS AND SWELLING OF HIS FOOT: RHEUMATOID ARTHRITIS?

DIAGNOSIS

Microscopic examination showed leucocytes and square-shaped ('plate-like') crystals. This shape is typical for cholesterol crystals. Cholesterol crystals are large, flat and rectangular with notched corners. Polarised light microscopy demonstrated that the crystals were moderately birefringent. Culture of the aspirated fluid was negative. Cholesterol concentration in the aspirated fluid was not measured. Serum total cholesterol, LDL cholesterol and triglycerides were normal. HDL cholesterol was slightly reduced (o.88 mmol/l, normal value >0.90 mmol/l). Apolipoprotein values were not determined. The patient had no cardiovascular symptoms, but received acenocoumarol because of recent venous thrombosis and pulmonary embolisms. The patient improved spontaneously.

Cholesterol crystals have been described to localise to arthritic fluid, bursal fluid and rheumatoid nodules of patients with rheumatoid arthritis. The pathophysiology of cholesterol crystal formation in these sites is not well known. Systemic causes that have been proposed are dyslipoproteinemia or formation of lipoprotein-directed antibodies, followed by deposition of antibody-antigen complexes in for example synovial fluids. However, deposits

of cholesterol are usually considered to arise due to local factors, such as cell membrane degeneration, disturbed local cholesterol/lipoprotein metabolism and clearance or increased permeability to cholesterol because of chronic inflammation.

REFERENCES

- Maldonado I, Eid H, Rodriguez GR, Rillo OL, Barcat JA, Reginato AJ. Rheumatoid nodulosis; is it a different subset of rheumatoid arthritis? J Clin Rheumatol. 2003;9:296-305.
- Balint PV, Kane D, Sturrock RD. Case number 26: massive cholesterol crystal deposition: unusual location in rheumatoid arthritis. Ann Rheum Dis. 2003;62:512.
- Jacobs JWG, Bijlsma JW. Diagnostic image (57). Tenosynovial swelling with cholesterol crystals in rheumatoid arthritis. Ned Tijdschrift Geneeskd. 2001;145:1886.
- Gur H, Ehrenfeld M. The benign long term effect of cholesterol crystal synovial cysts. Clin Rheumatol. 1994;13:537-42.
- Lazarevic MB, Skosey JL, Vitic J, Mladenovic, Myones BL, Popovic J, Swedler WI. Cholesterol crystals in synovial and bursal fluid. Semin Arthritis Rheum. 1993;2:99-103.