Small black spots in the stomach and duodenum

Y. Erzin^{*}, U. Akyuz, C. Pata

Department of Gastroenterology, Yeditepe University, Istanbul, Turkey, *corresponding author: tel.: +90 532-265 50 08, fax: +90 216-467 88 70, e-mail: dryusuf@doruk.net.tr/dryusuferzin@yahoo.com

CASE REPORT

A 40-year-old female was admitted to our hospital due to nausea, vomiting, marked weight loss, and dull upper abdominal pain lasting for two months. Her past medical history was unremarkable, but prior to her admission she had taken a proton pump inhibitor, which did not relieve her symptoms. Her physical examination was normal but she was pale; a complete blood count revealed anaemia (haemoglobin 4.9 mmol/l) and an upper gastrointestinal endoscopy disclosed multiple small black spots extending over the whole stomach (*figure 1*) and duodenum. Histopathological examination of these lesions showed tumour infiltration in the gastric lamina propria containing cytoplasmic black pigment (*figure 2*).

WHAT IS YOUR DIAGNOSIS?

See page 131 for the answer to this photo quiz.

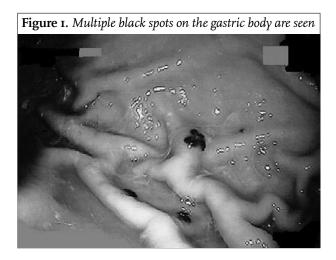

Figure 2. Tumour infiltration in the gastric lamina propria containing cytoplasmic black pigments (HE x 40)

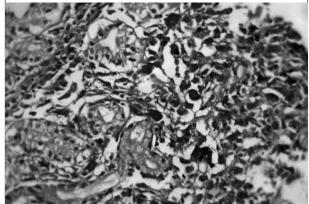

© 2008 Van Zuiden Communications B.V. All rights reserved.

Netherlands The Journal of Medicine

ANSWER TO PHOTO QUIZ (ON PAGE 129) SMALL BLACK SPOTS IN THE STOMACH AND DUODENUM

DIAGNOSIS

After the histopathological examination, the diagnosis of malignant melanoma was made in this patient. As multiple lesions were detected in both the stomach and the duodenum the patient was believed to have metastatic melanoma. However, despite a clinically extensive exploration of the skin, anal region, nose, and the eyes no primary site could be detected. The patient was put on chemotherapy consisting of dacarbazine, but died after the first cycle.

Melanoma, breast and lung cancer are the most common sites for metastasis to the stomach and small intestine,¹ but primary melanoma of the gastrointestinal tract is a very rare entity. Although the cell of origin was not identified since normal stomach epithelium lacks melanocytes, ectopic migration of melanocyte precursors or differentiation of the APUD cells (cells with a capacity for amine precursor uptake and decarboxylation) to melanocytes have been advocated as possible mechanisms.^{2,3} Although we could not identify the primary tumour, the early death of our patient was accepted in favour of metastatic disease.

REFERENCES

- Kadakia S, Parker A, Canalses L. Metastatic tumors to the upper gastrointestinal tract: endoscopic experience. Am J Gastroenterol 1992;87:1418-23.
- Tabaie HA, Citta RJ, Gallo L, Biondi RJ, Meoli FG, Silverman D. Primary malignant melanoma of the small intestine: report of a case and discussion of the APUD cell concept. J Am Osteopath Assoc 1984;83:374-7.
- Krausz MM, Ariel I, Behar AJ. Primary malignant melanoma of the small intestine and the APUD cell concept. J Surg Oncol 1978;10:283-8.

© 2008 Van Zuiden Communications B.V. All rights reserved.